48

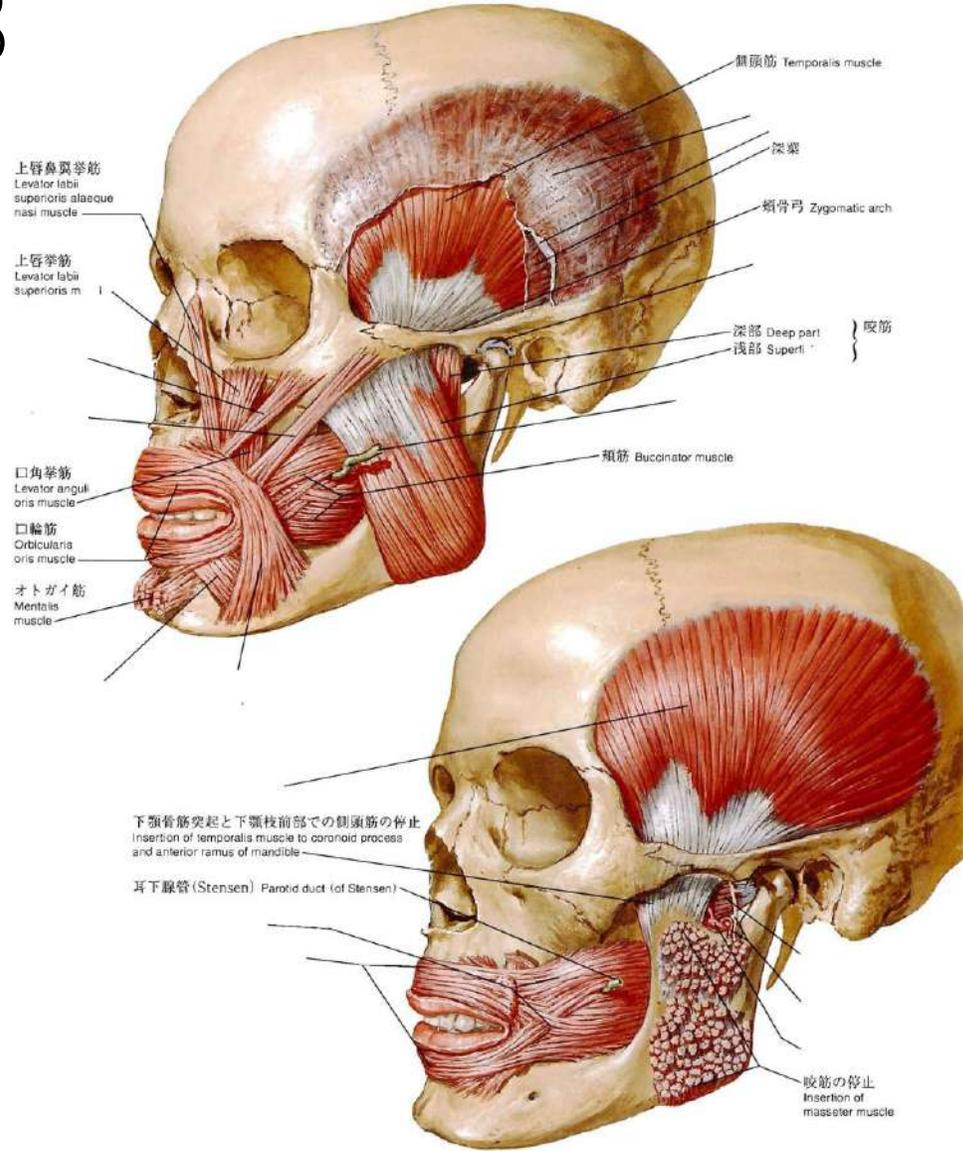

49



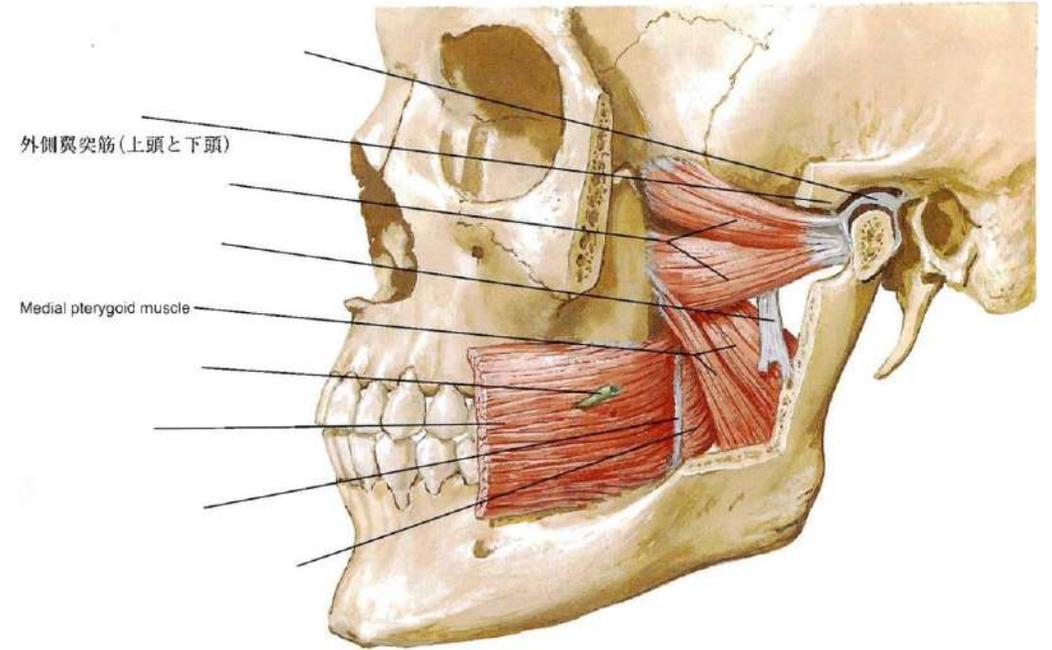

咀嚼筋
(下顎を挙上)
(下顎を前方移動)

29

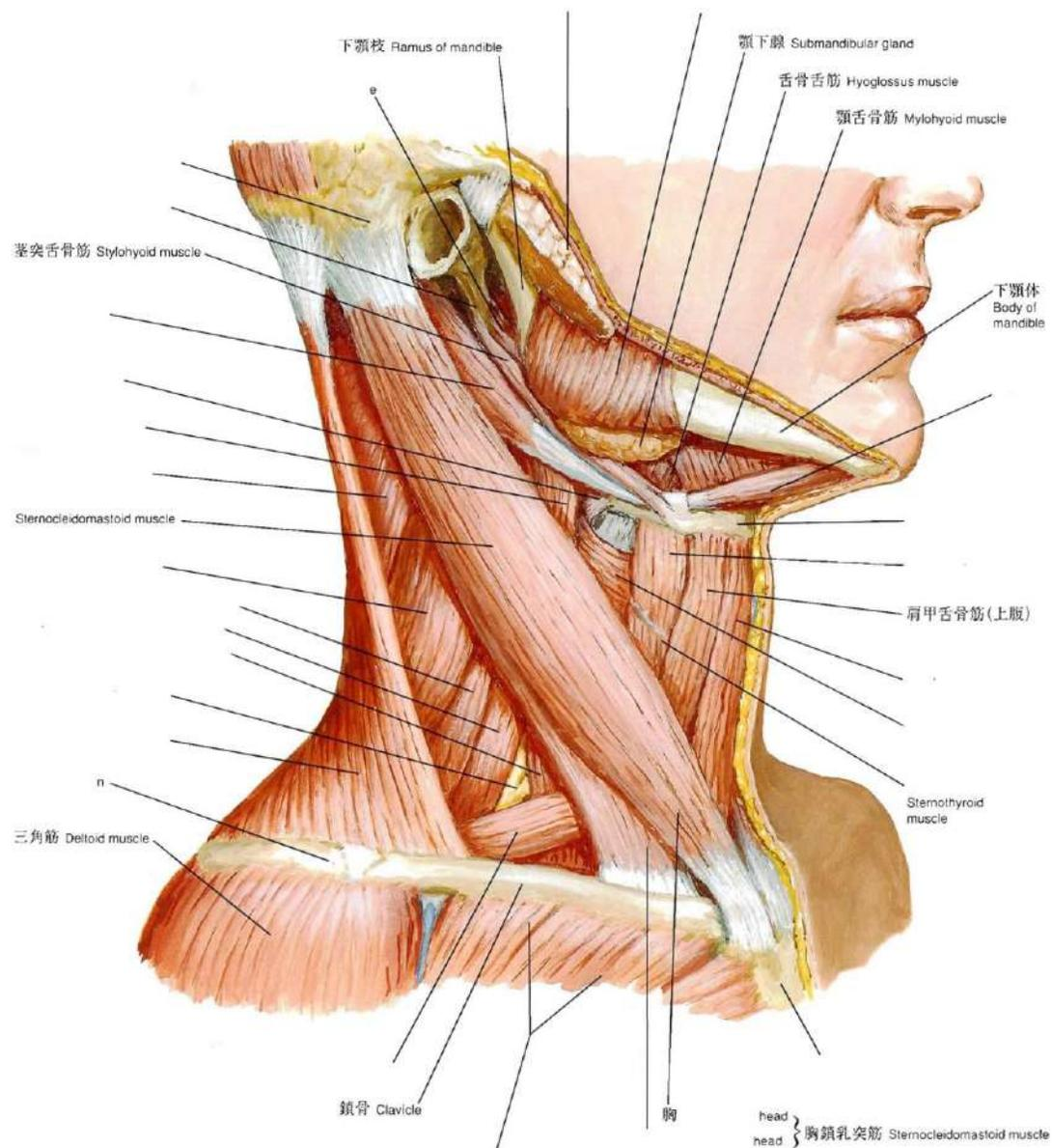

58

舌骨筋
(開口)



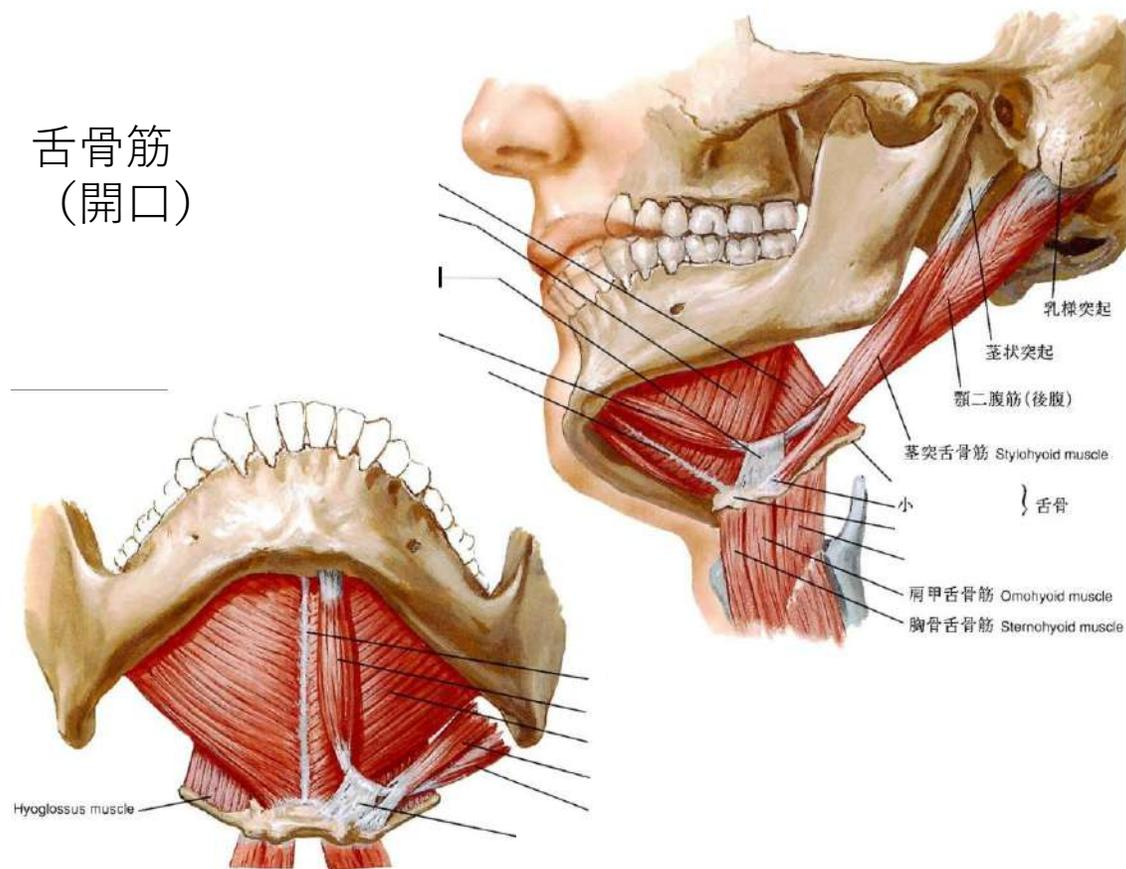

25

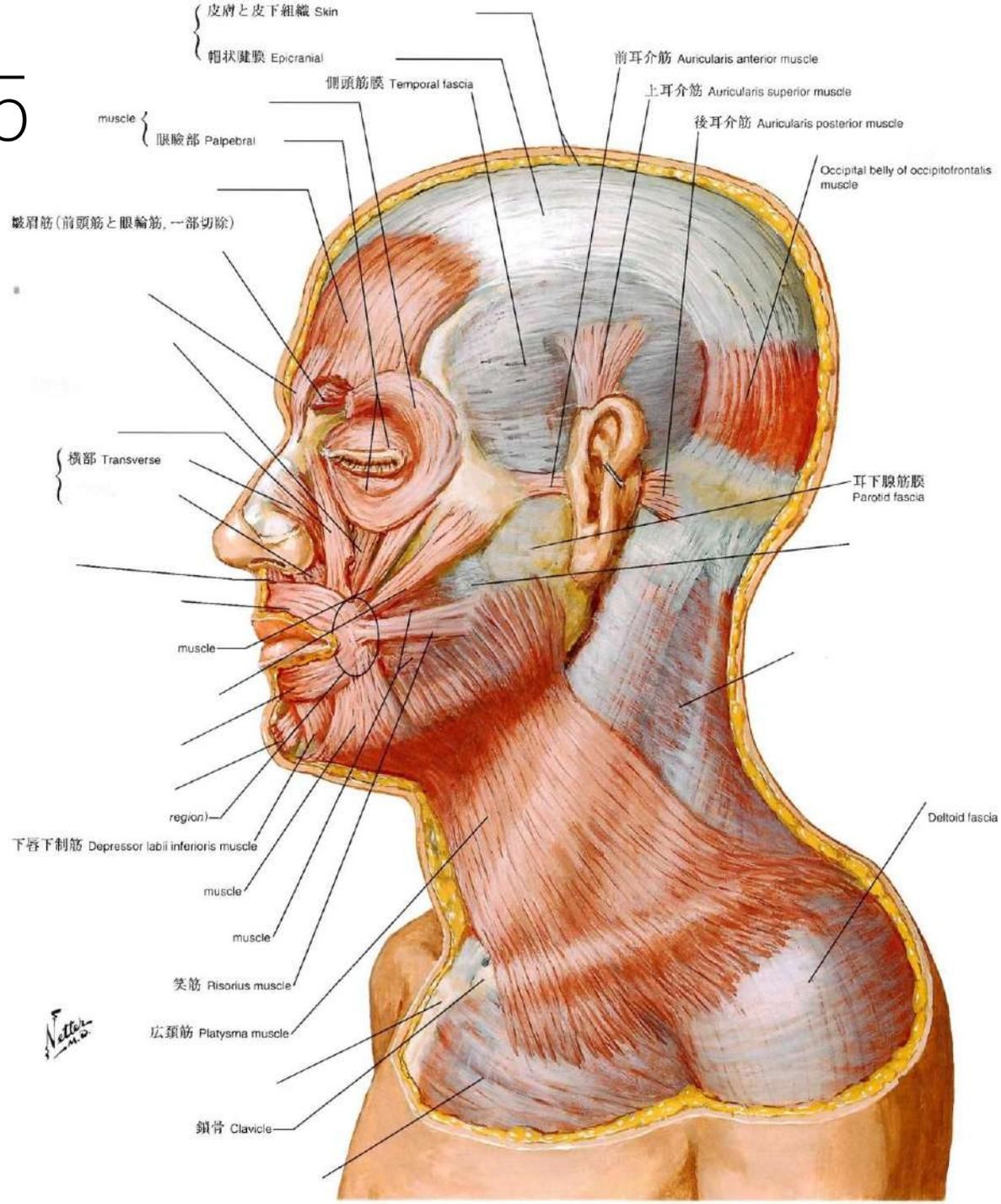

48



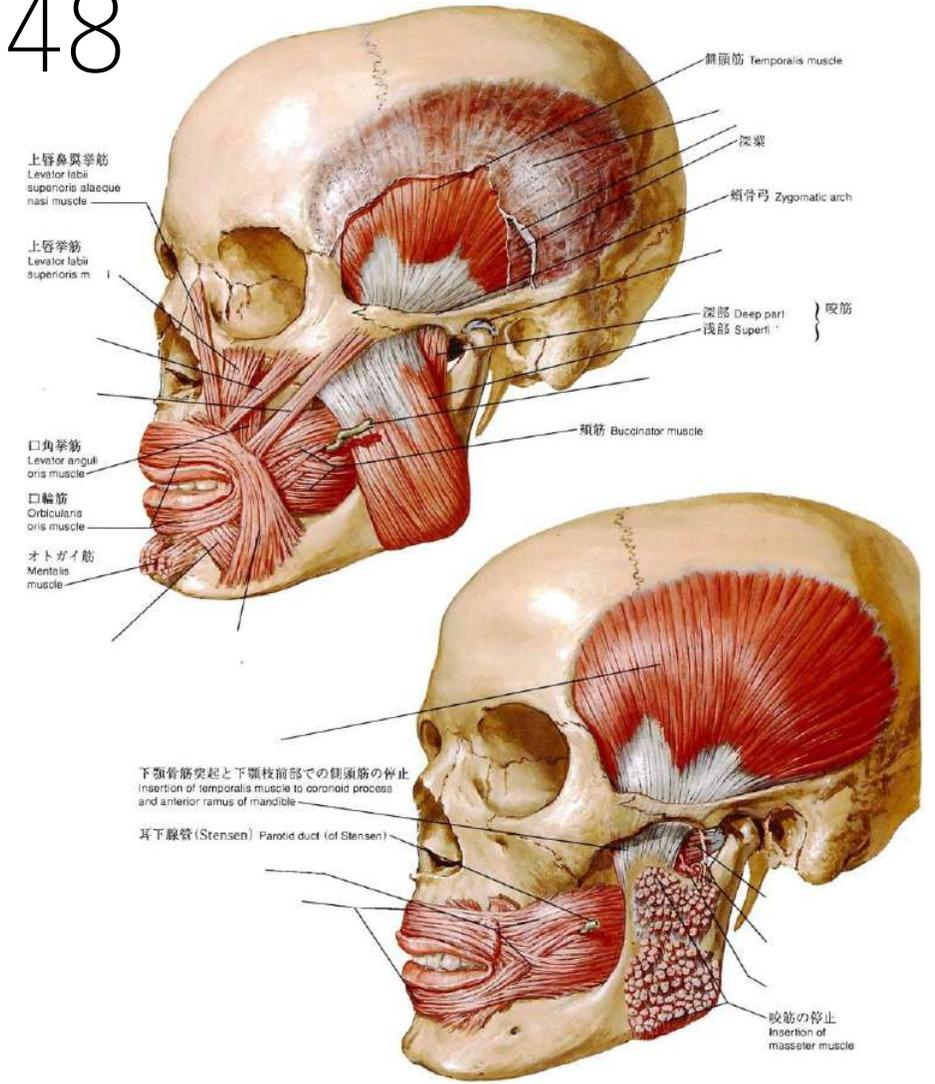

口輪筋 (口裂の括約)
 頰筋 (口腔壁)

47



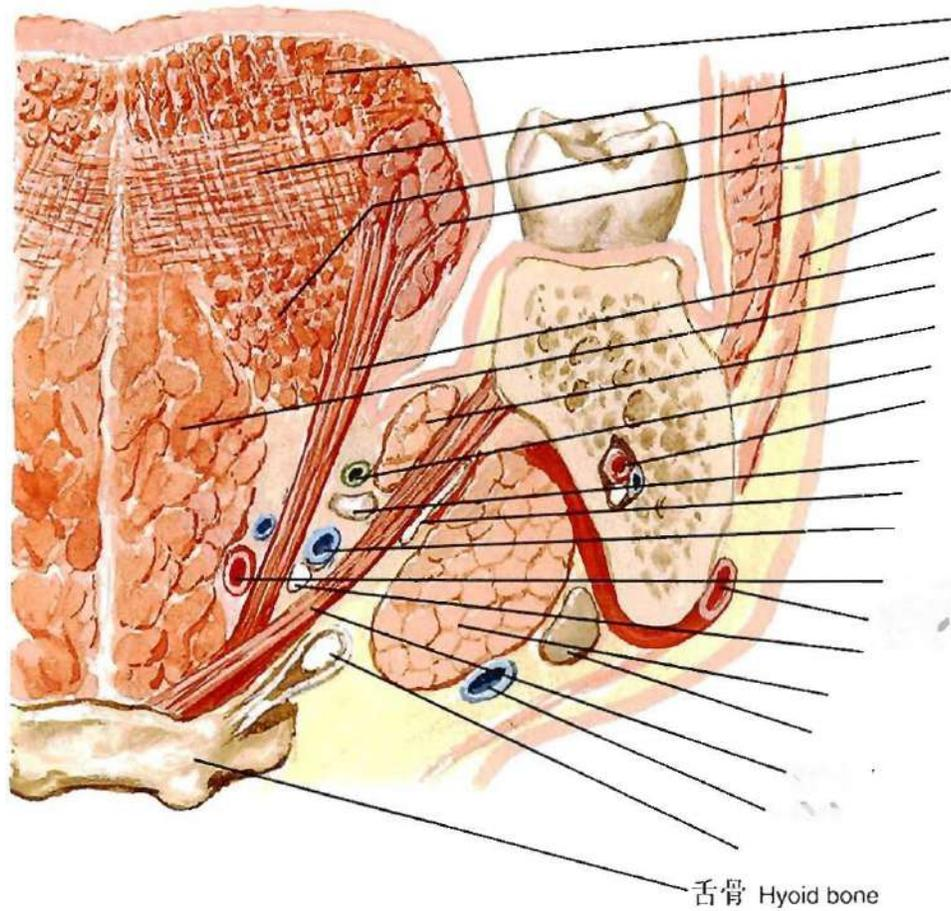

内舌筋 (舌の変形)

59

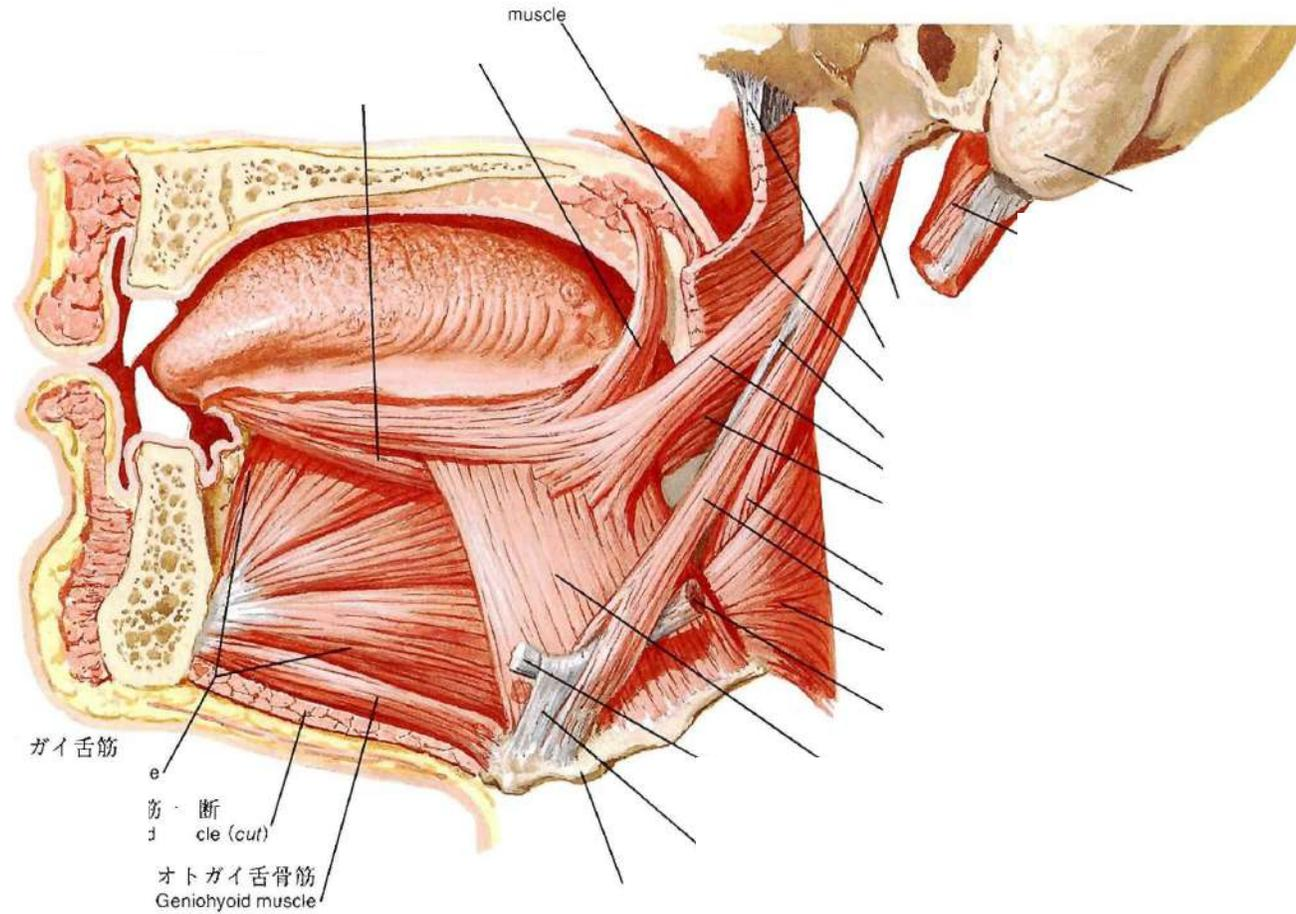

外舌筋 (舌の移動)

眼輪筋 (眼瞼裂の括約)



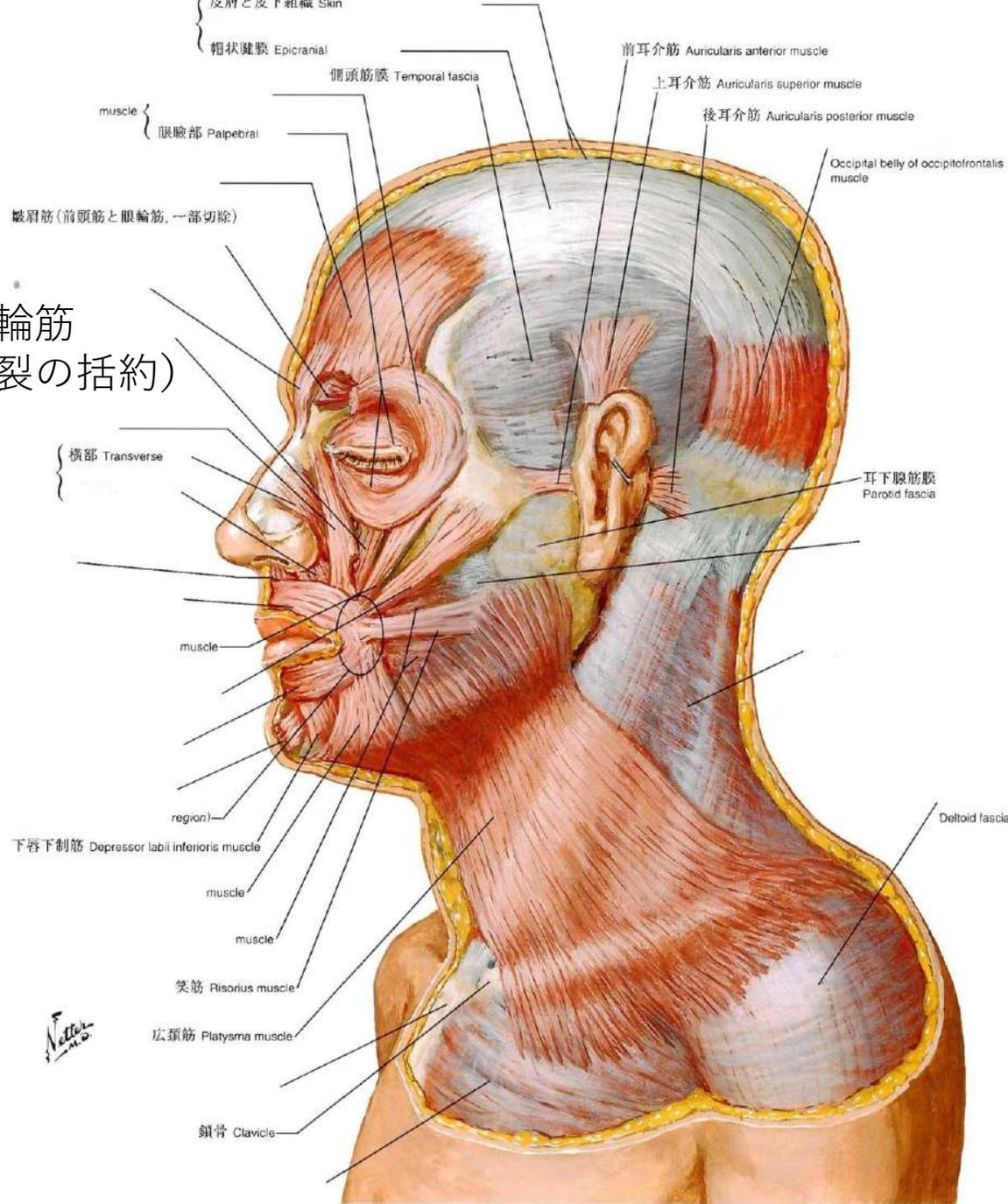

上眼瞼挙筋 (上眼瞼の挙上)





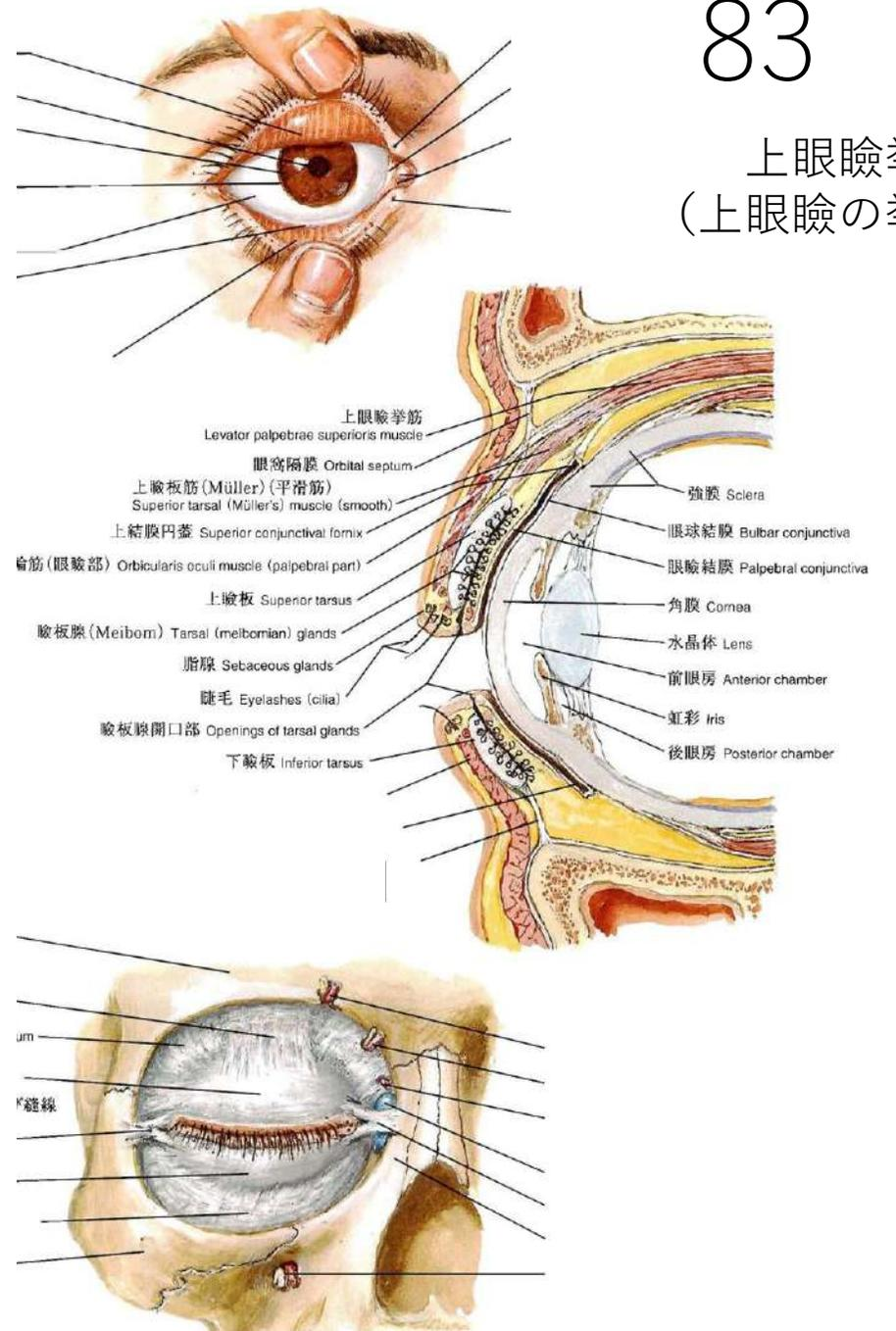

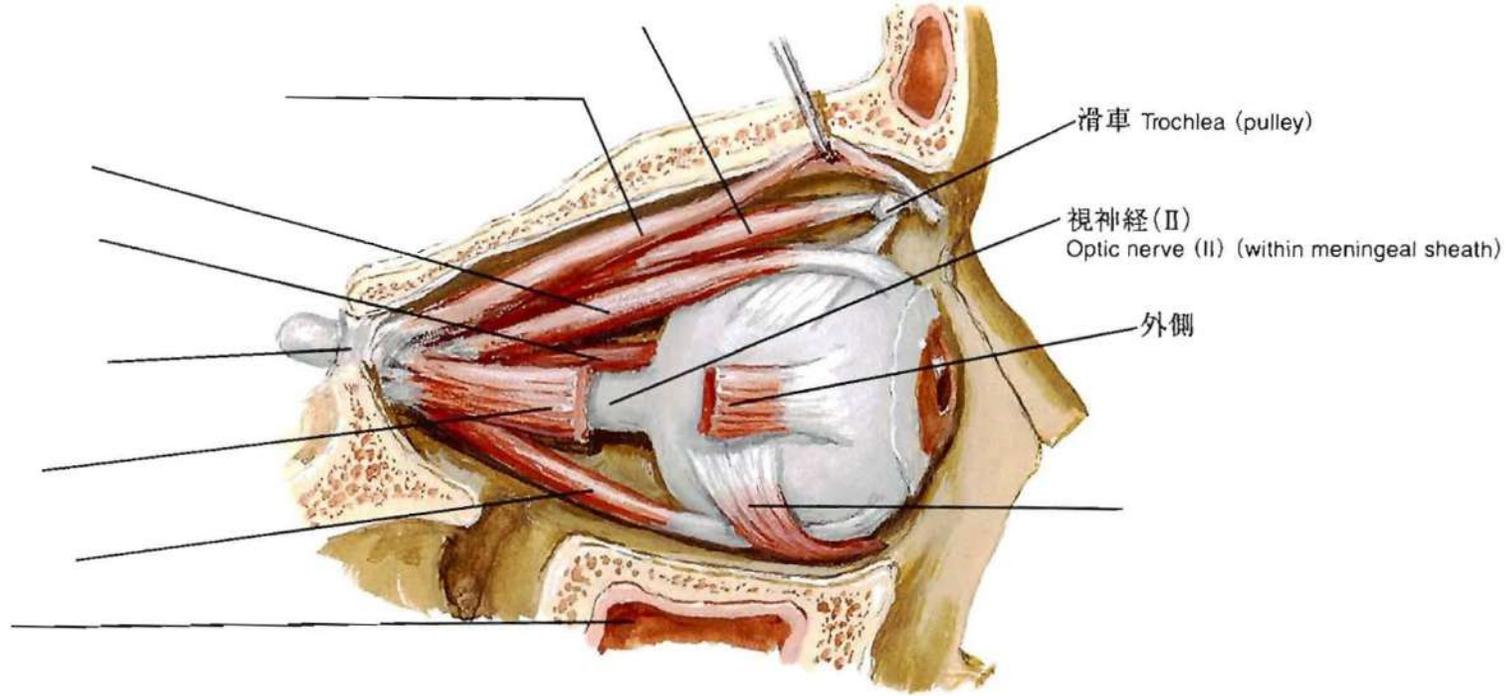

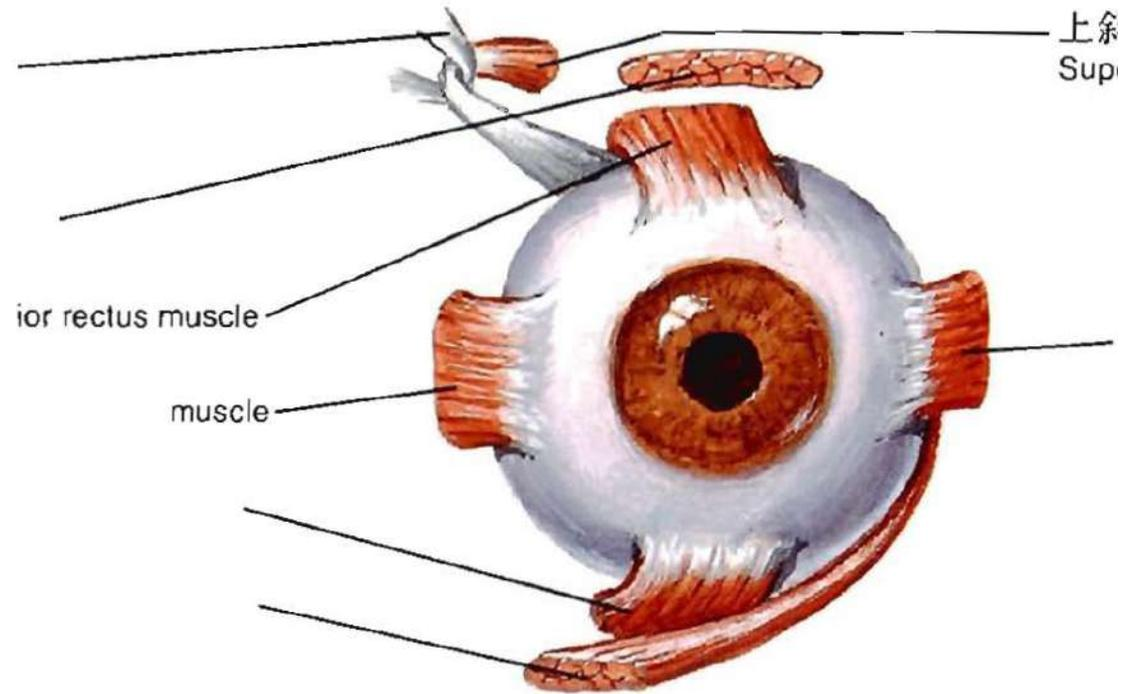

外眼筋
(眼球の回転)

89



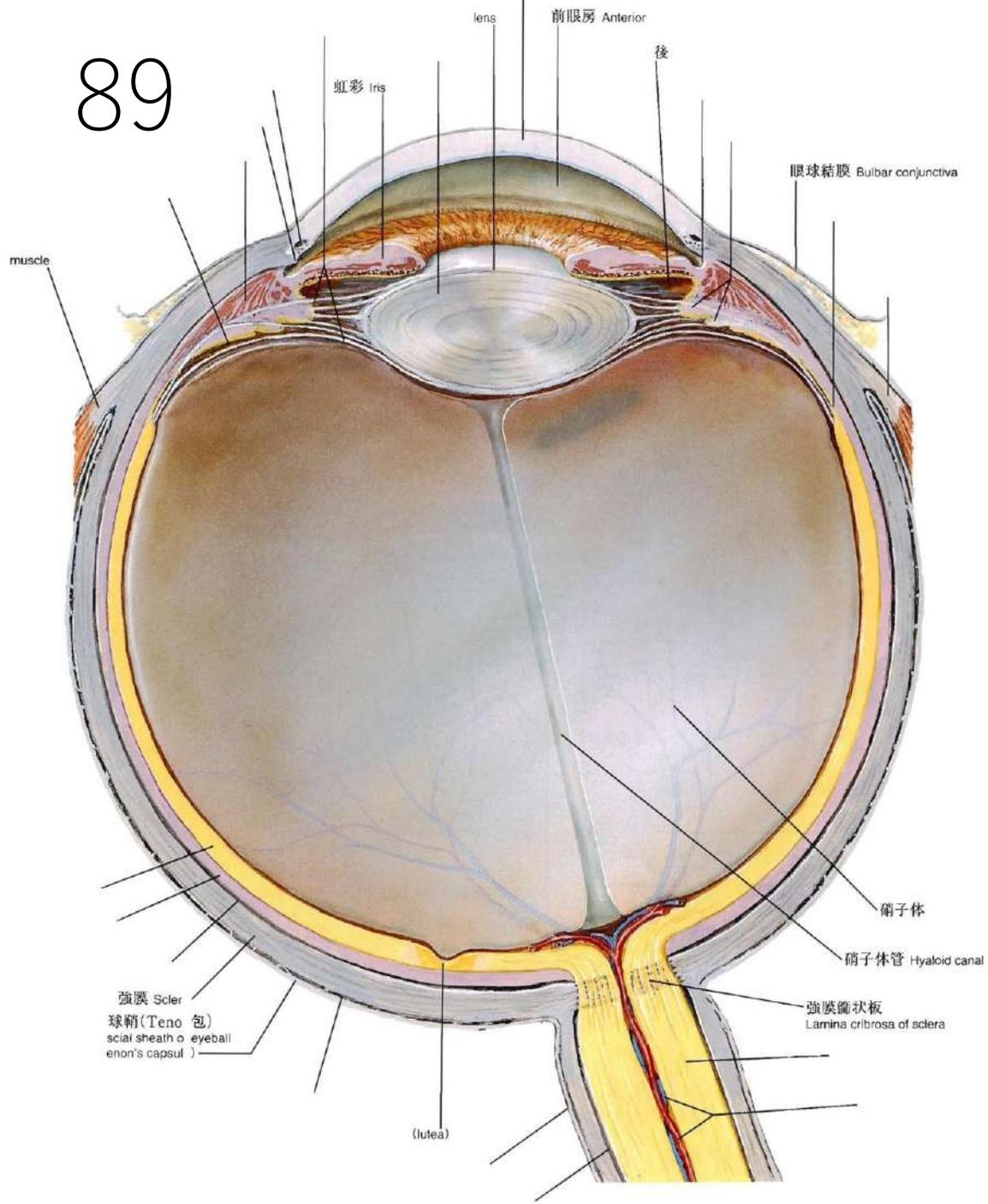

90

内眼筋
(瞳孔の括約・散大)
(水晶体の曲率)



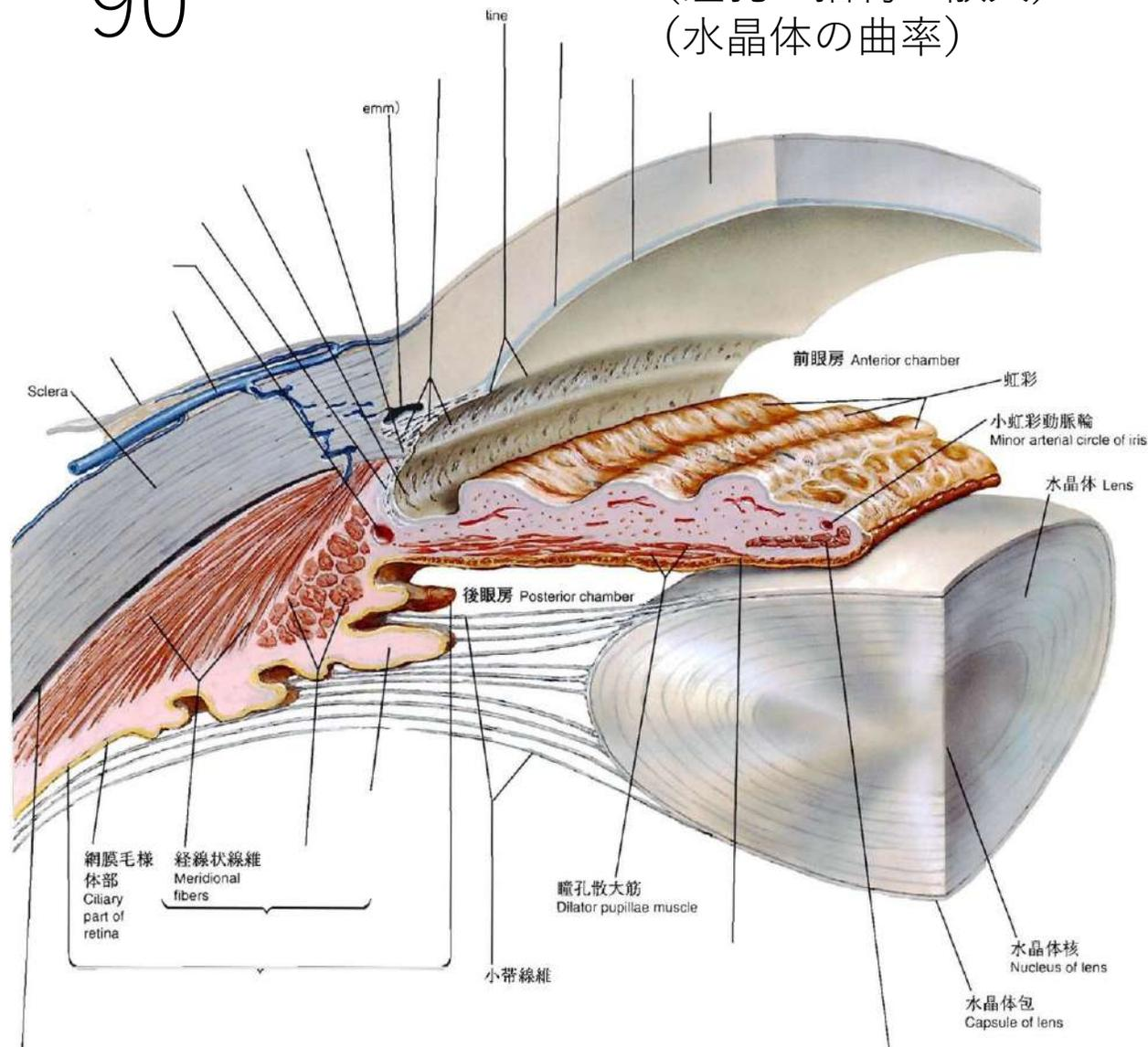

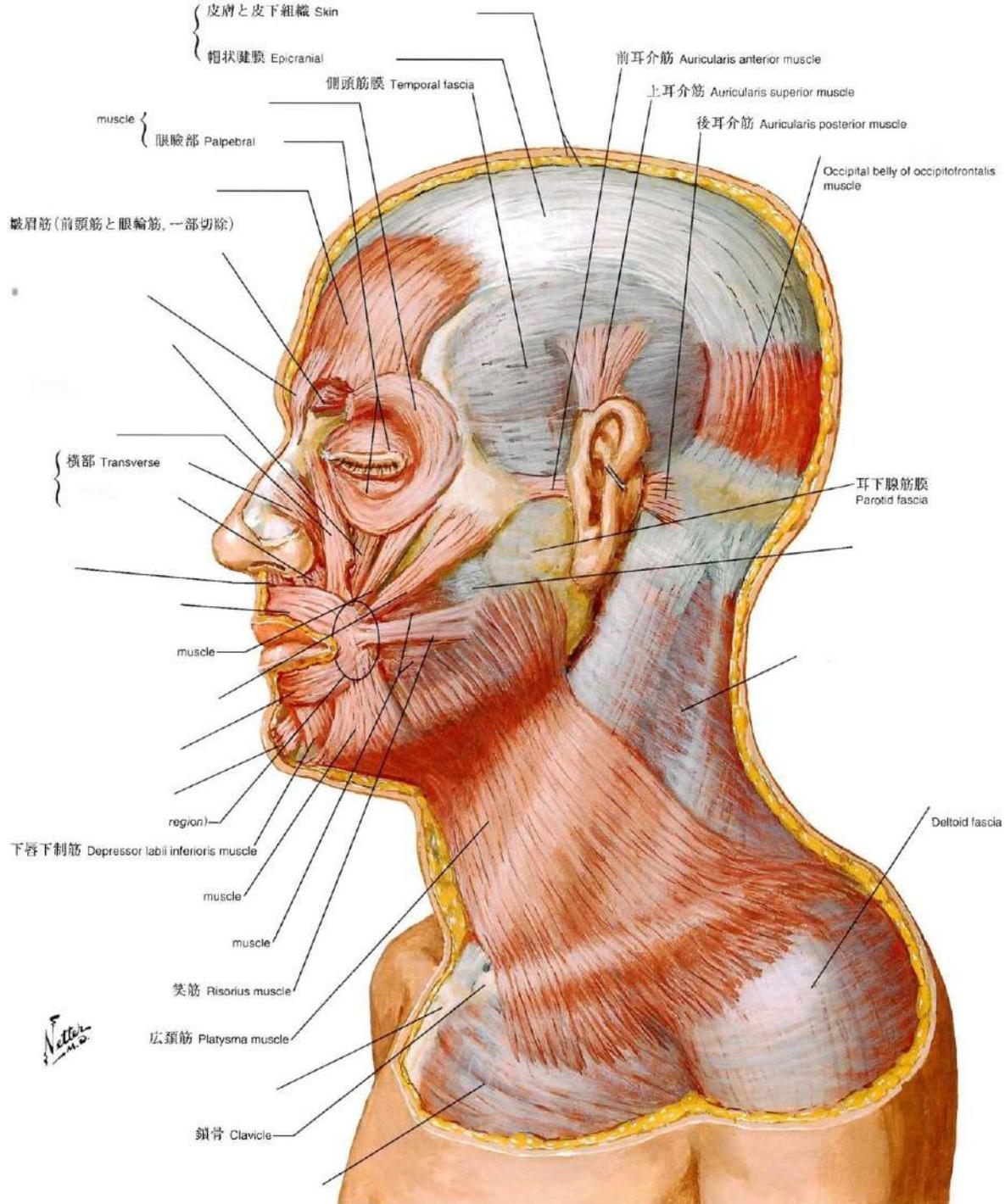

外耳介筋
(耳介の移動)

鼻筋
(外鼻孔の開閉)

顔面筋 (= 表情筋)
(喜怒哀楽)

64



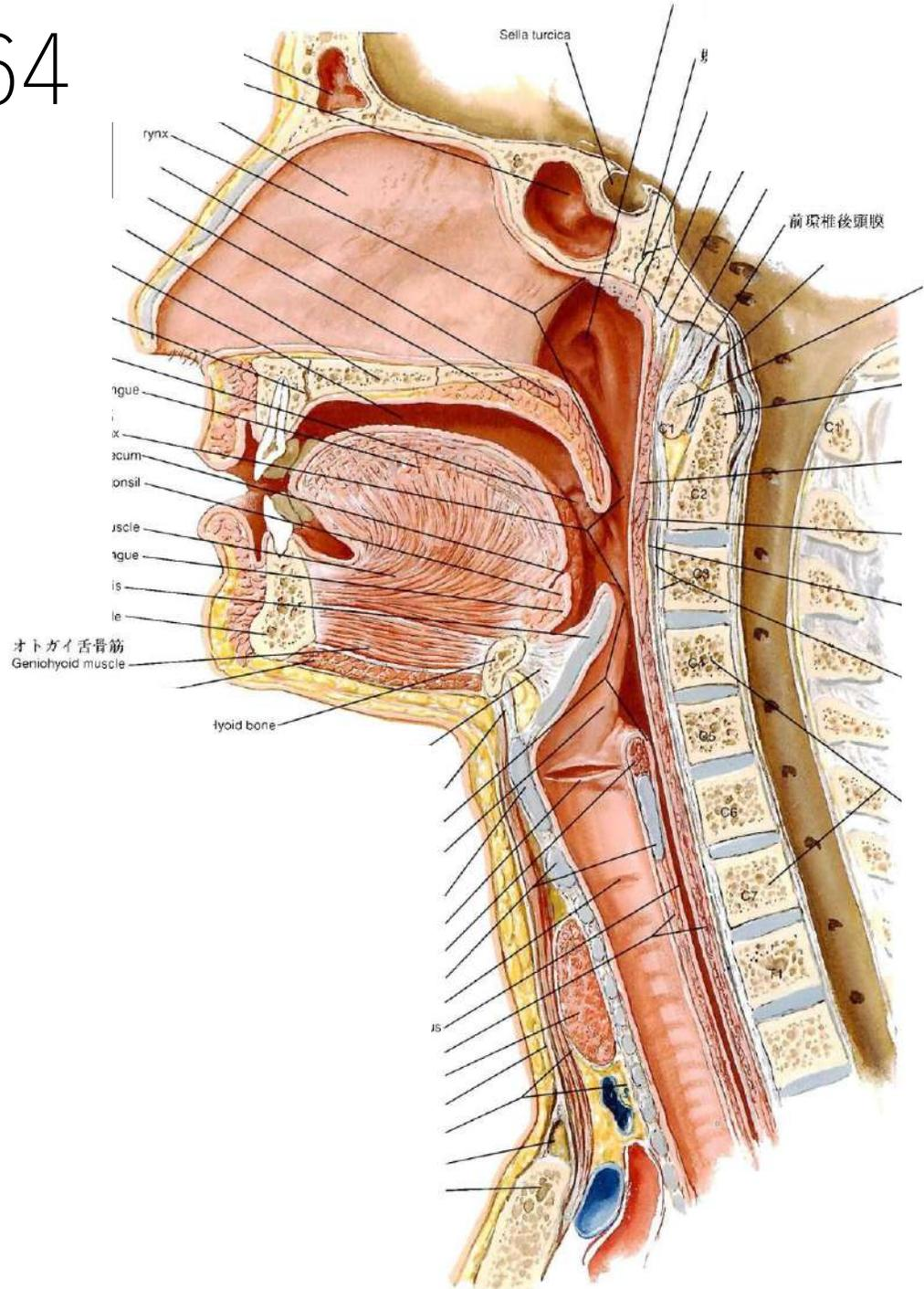

65

口蓋筋
(軟口蓋)

口蓋帆張筋
(耳管咽頭口)



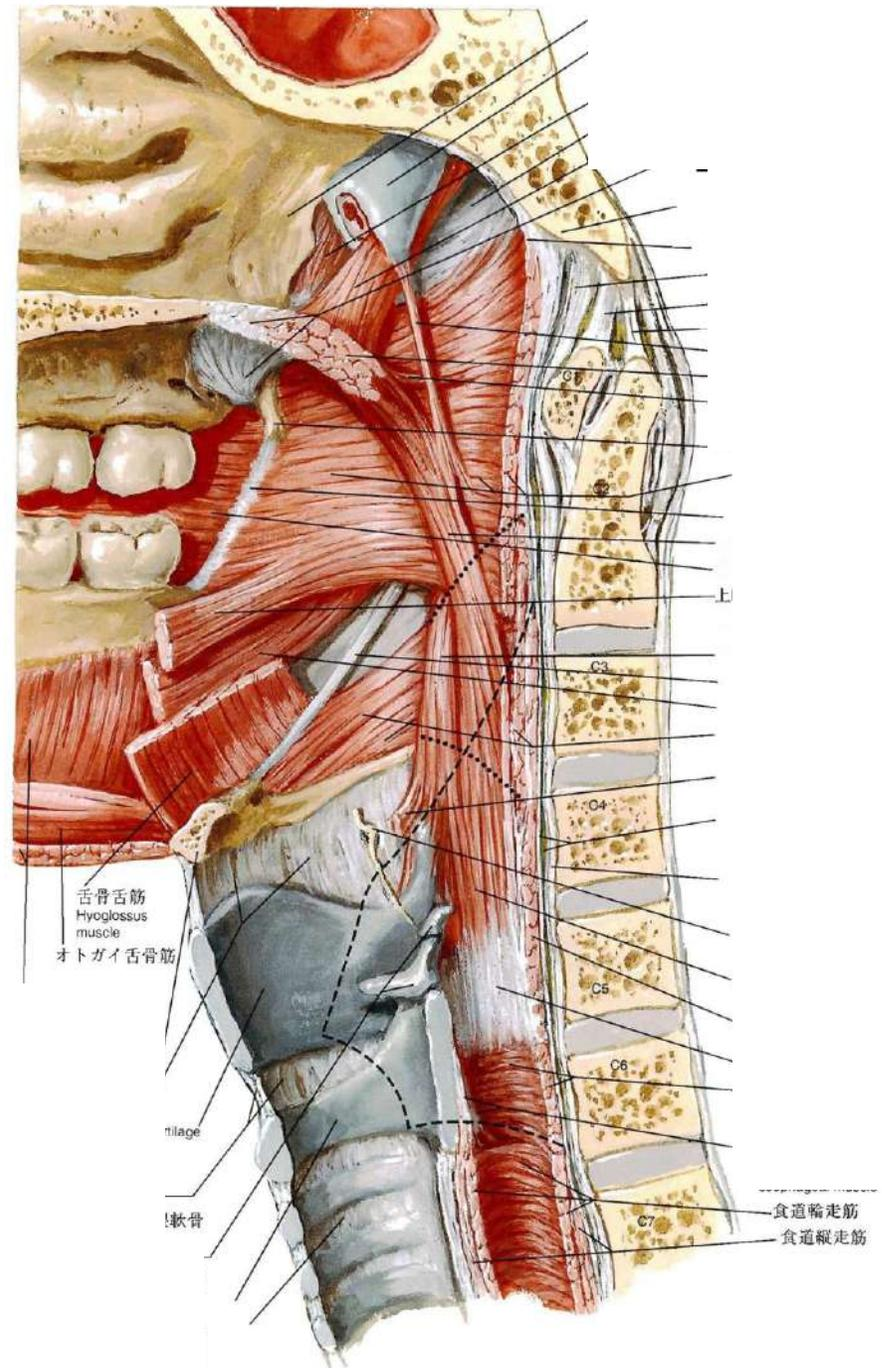

64



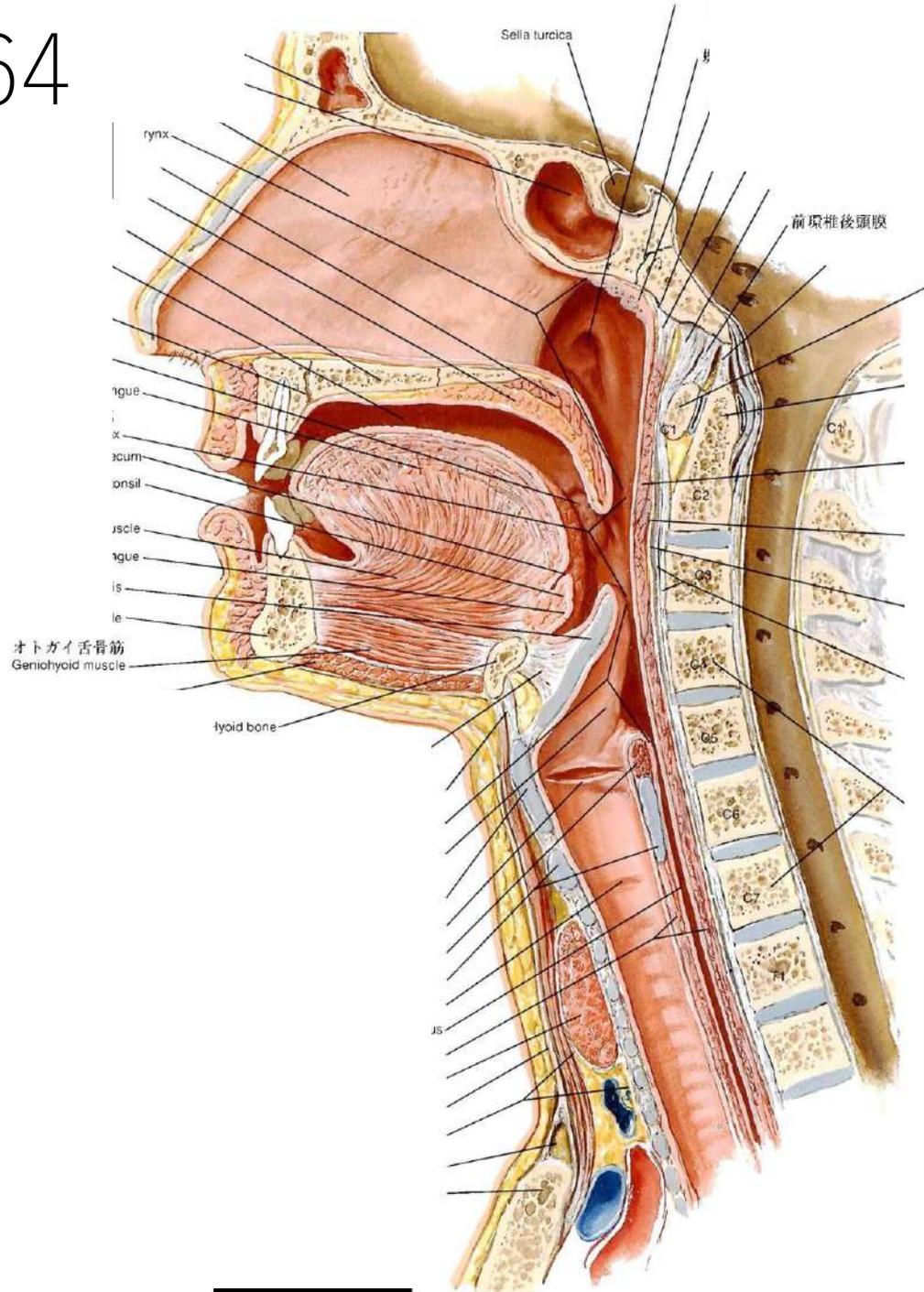

70

咽頭収縮筋
(咽頭壁)

食道筋層
(嚥下)

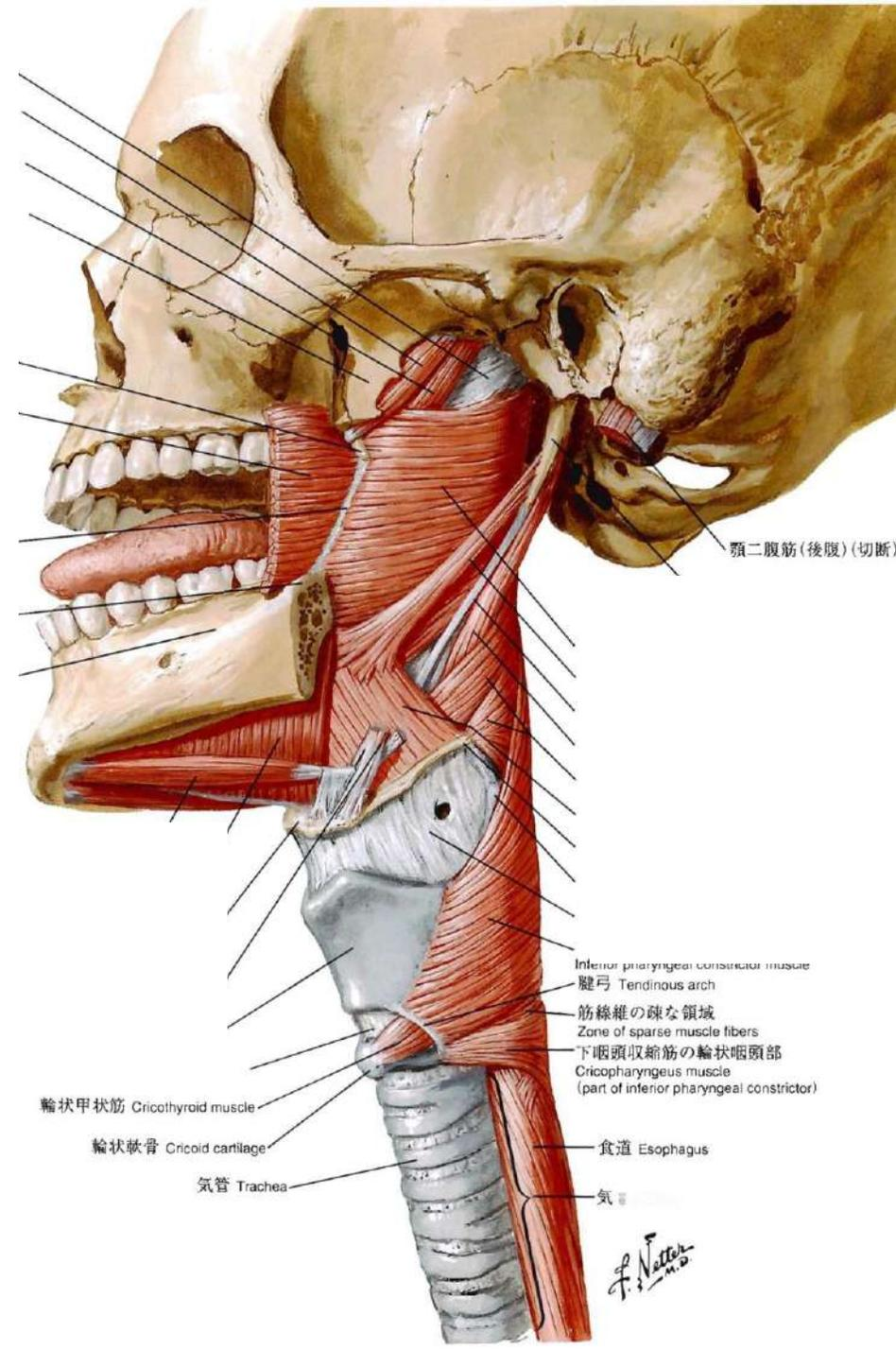

29

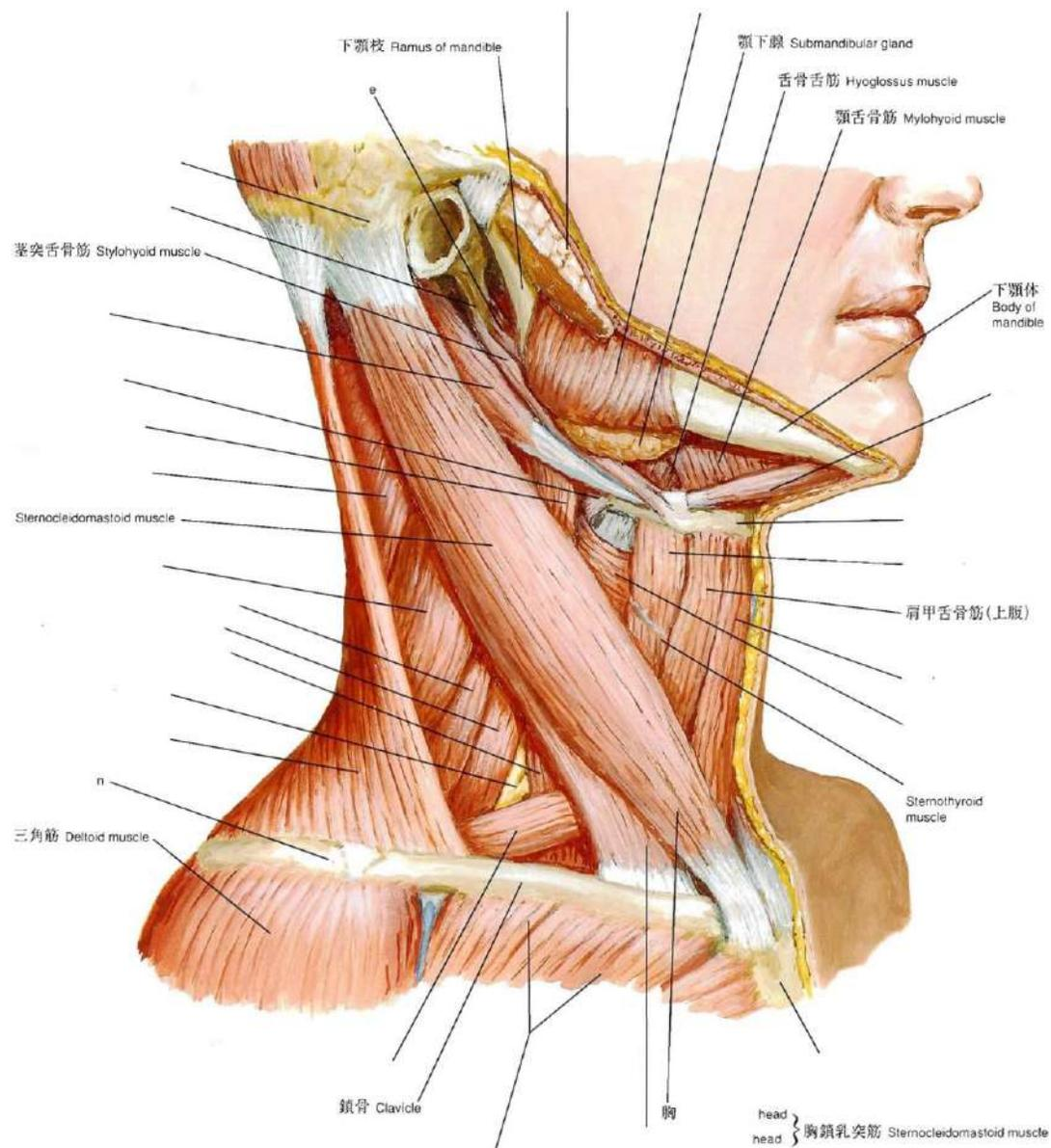

58

舌骨筋
 (嚥下時の気道閉鎖)
 (外喉頭筋)



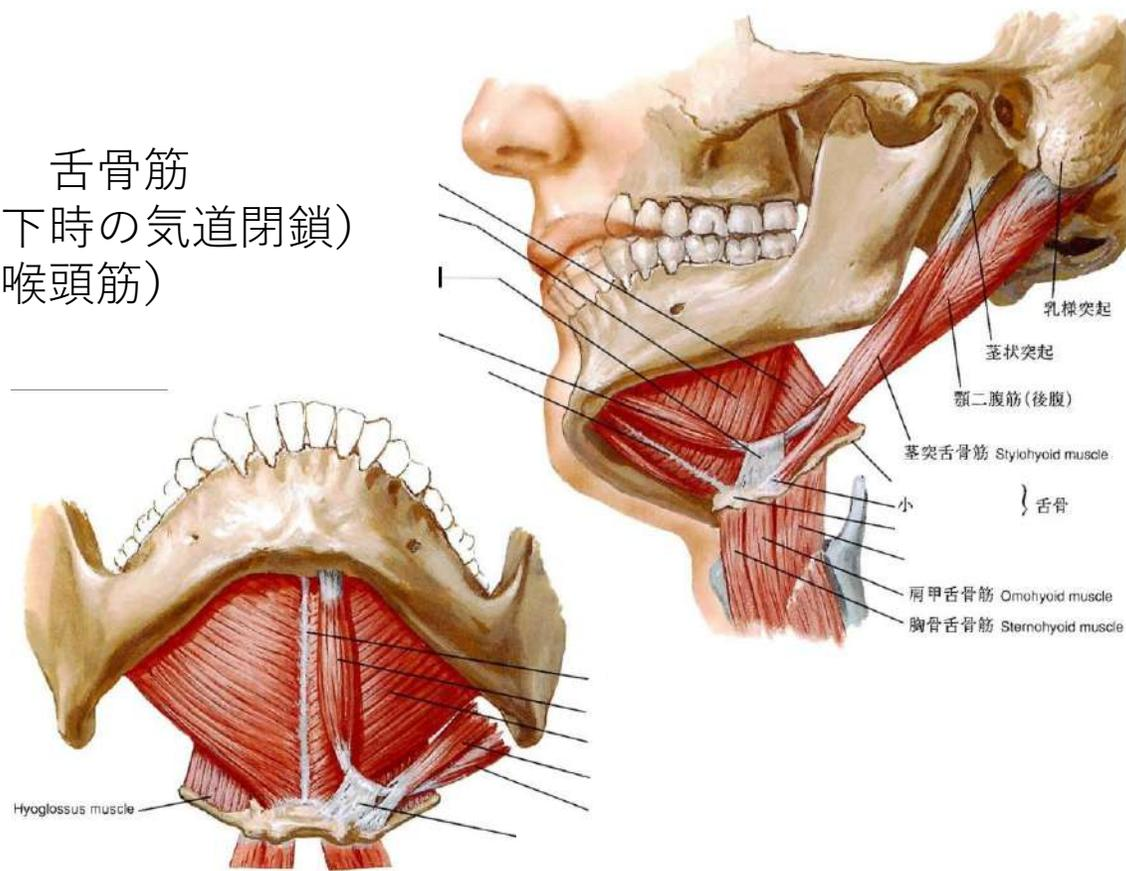

(内)喉頭筋
(発声)



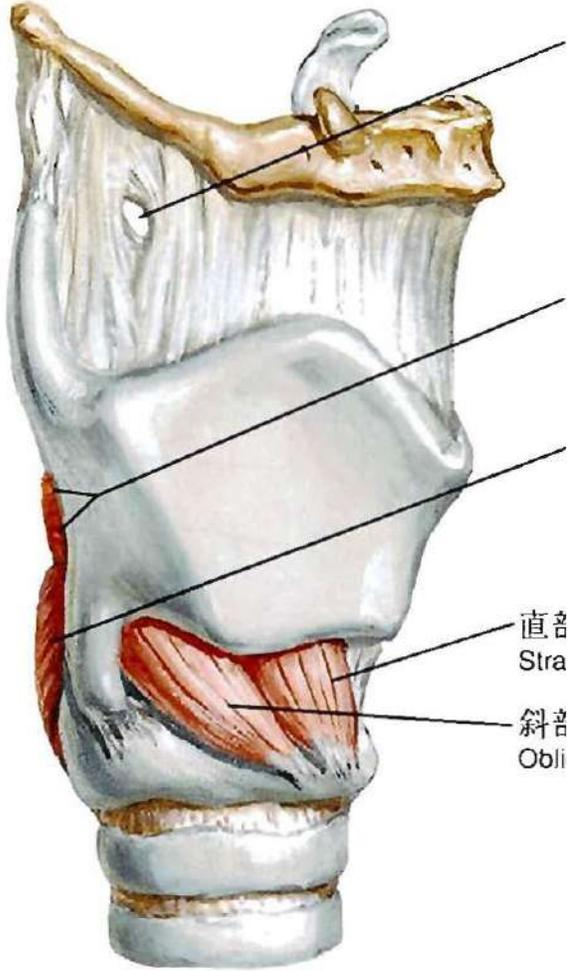

直筋
Stra
斜筋
Obli



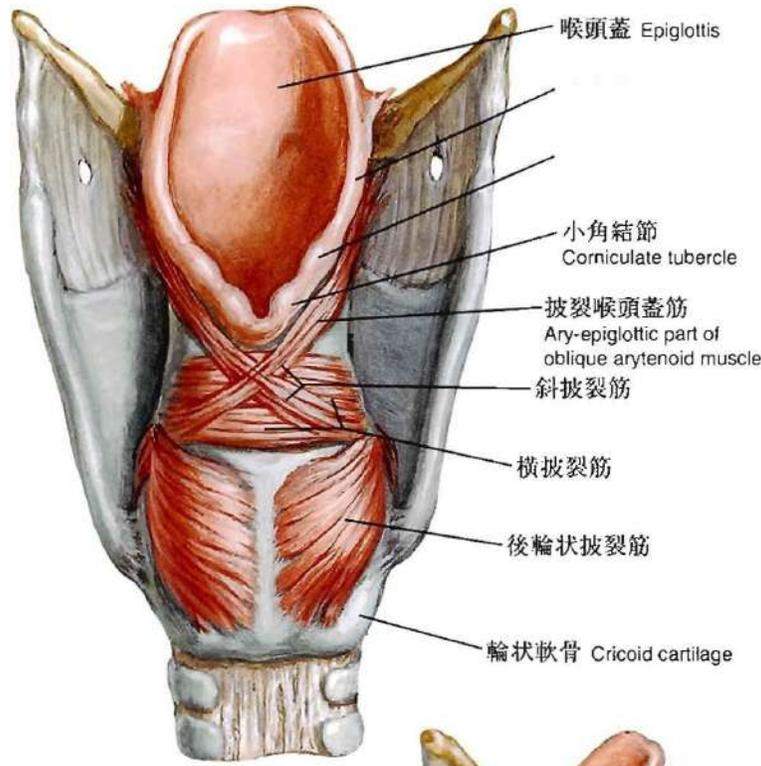

喉頭蓋 Epiglottis
小角結節
Corniculate tubercle
披裂喉頭蓋筋
Ary-epiglottic part of oblique arytenoid muscle
斜披裂筋
横披裂筋
後輪狀披裂筋
輪狀軟骨 Cricoid cartilage



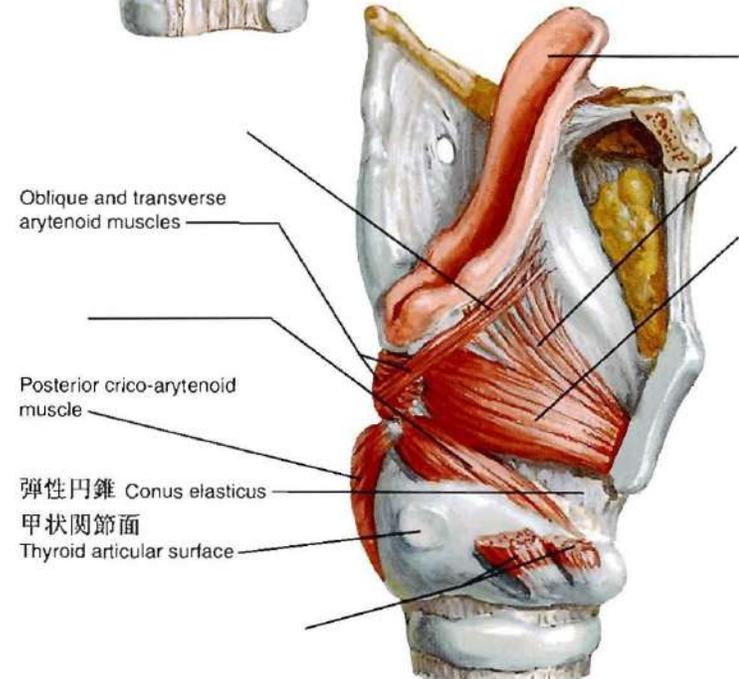

Oblique and transverse arytenoid muscles
Posterior crico-arytenoid muscle
彈性円錐 Conus elasticus
甲状関節面
Thyroid articular surface

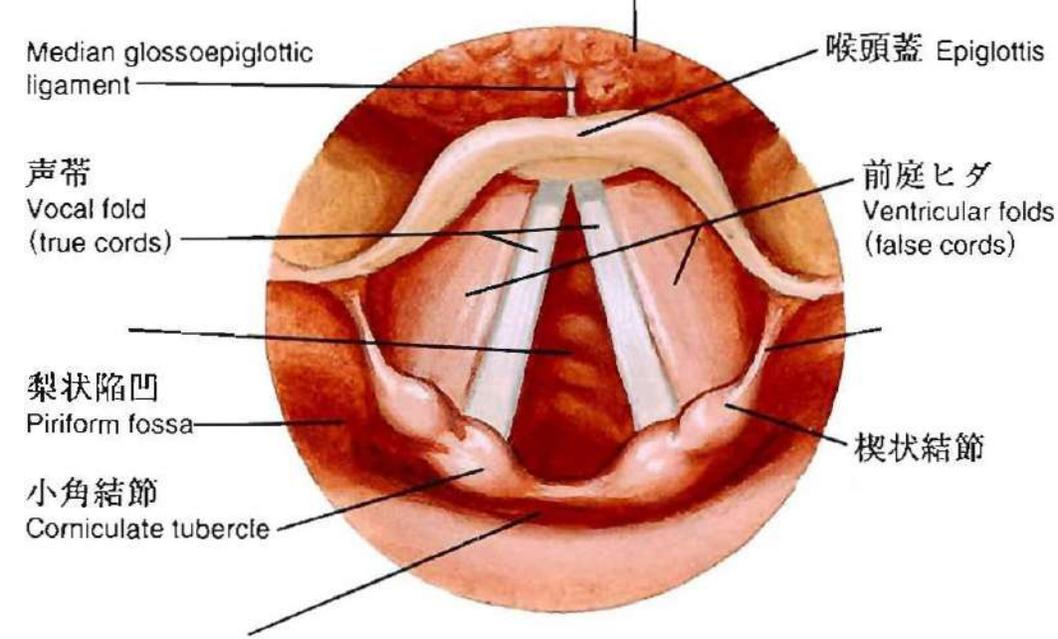

Median glossoepiglottic ligament
喉頭蓋 Epiglottis
声帯
Vocal fold (true cords)
前庭ヒダ
Ventricular folds (false cords)
梨状陥凹
Piriform fossa
小角結節
Corniculate tubercle
楔状結節



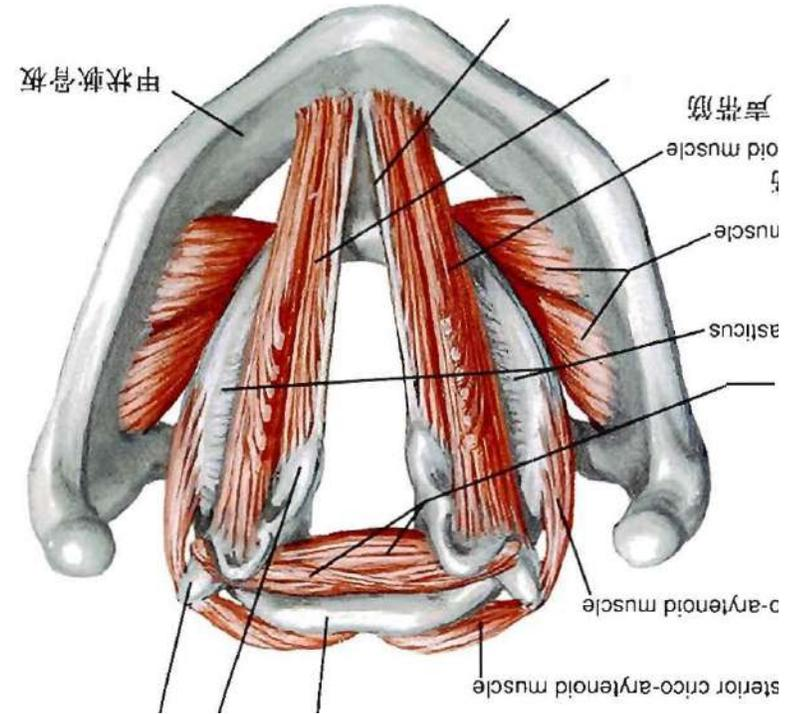

甲状軟骨板
声帯筋
oid muscle
muscle
asticus
c-arytenoid muscle
terior crico-arytenoid muscle

(内)喉頭筋
(発声)



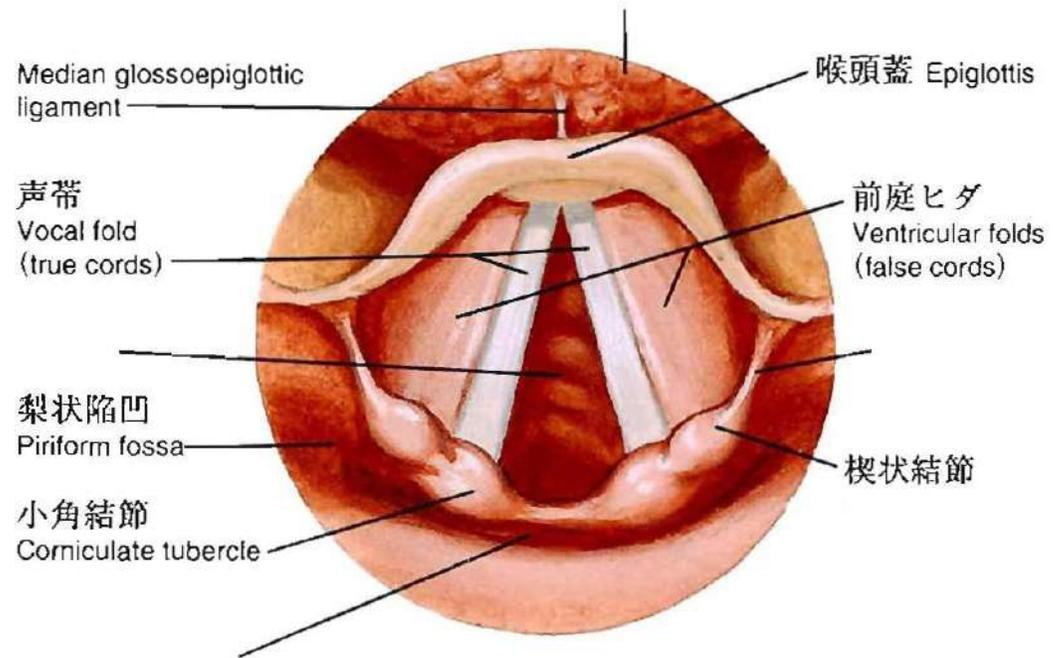

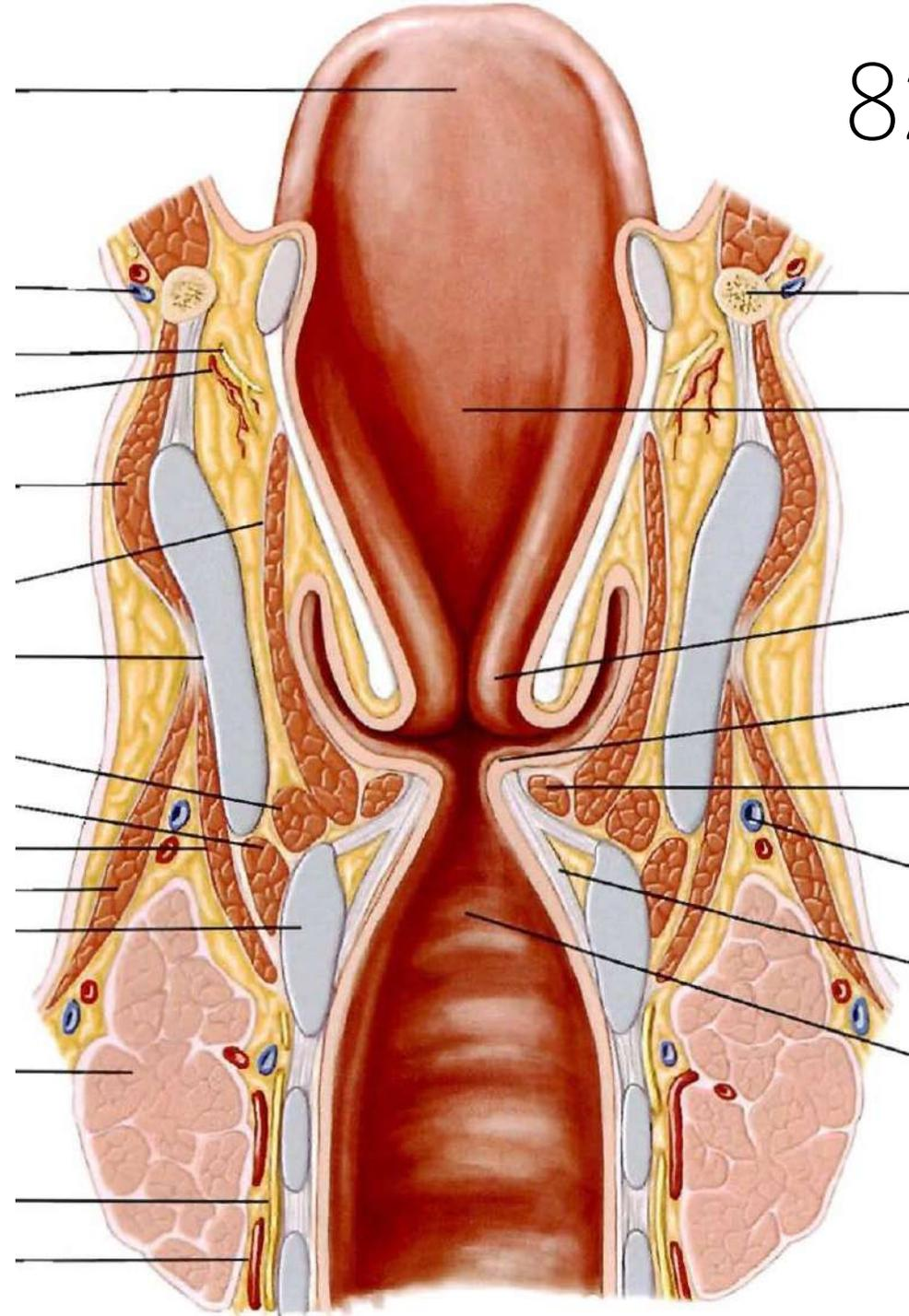

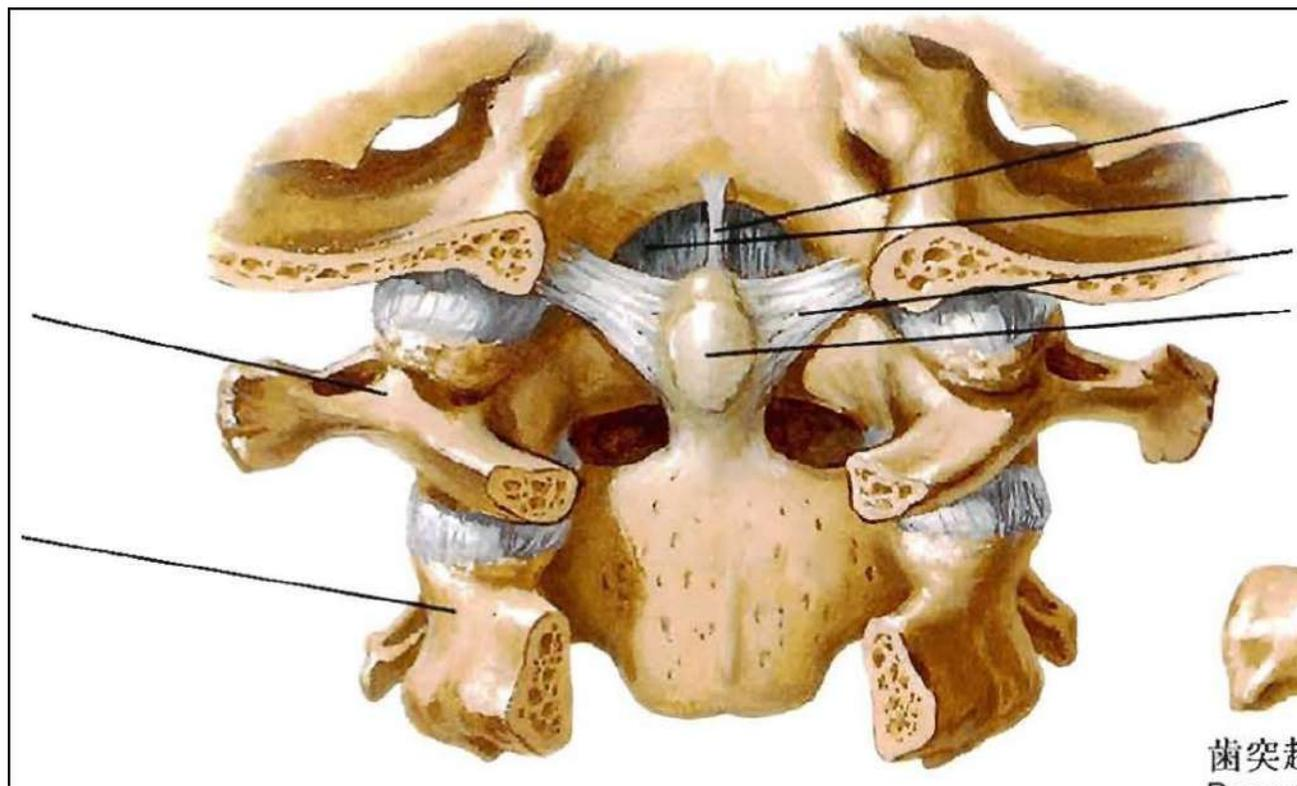

環椎後頭關節
環軸關節（正中・外側）

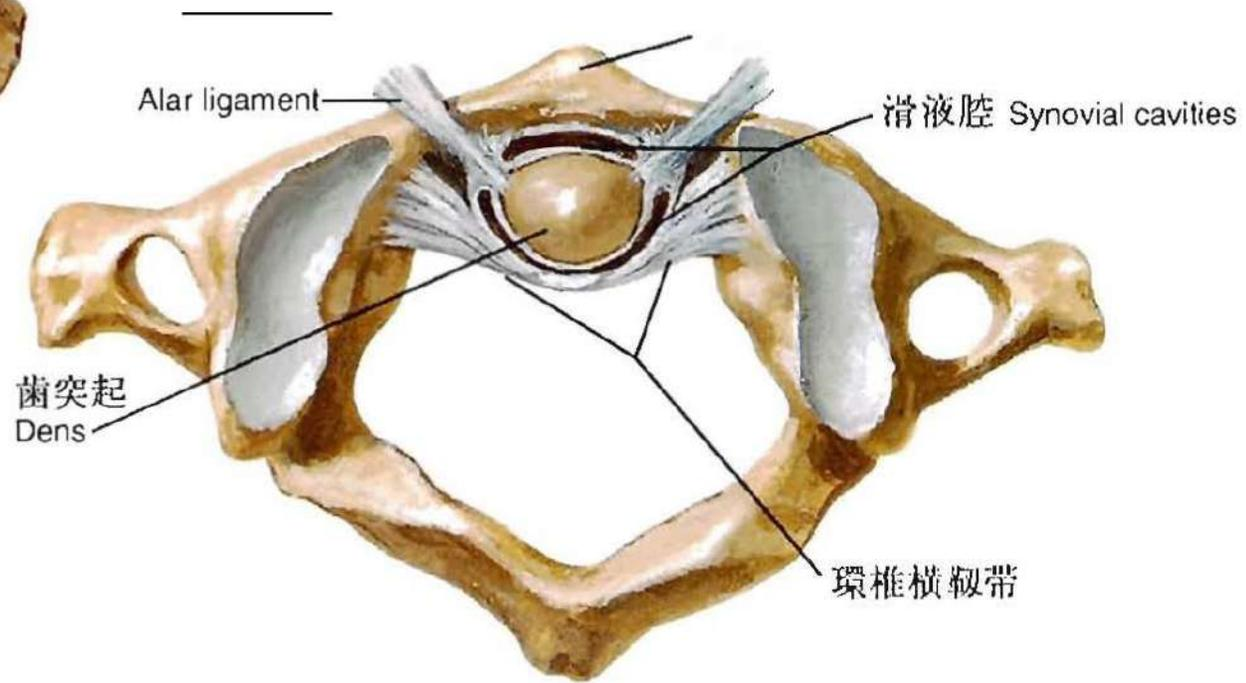

29

側頸筋
後頸筋 (椎前筋)
項の筋 (後頭下筋)



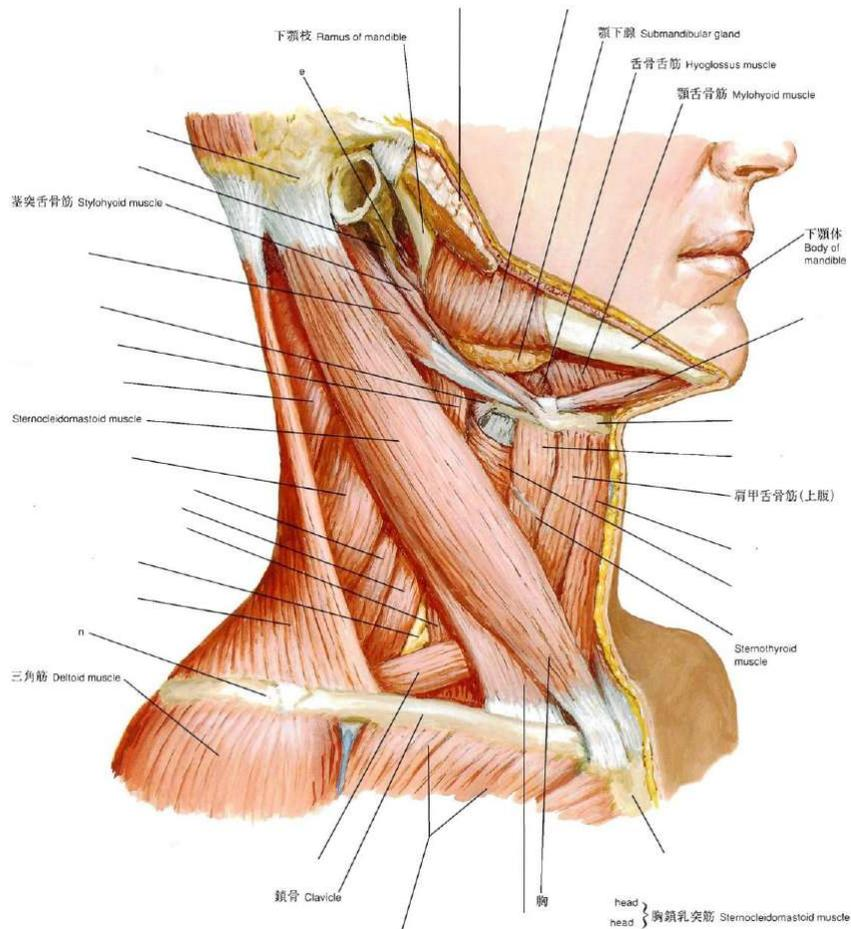

30

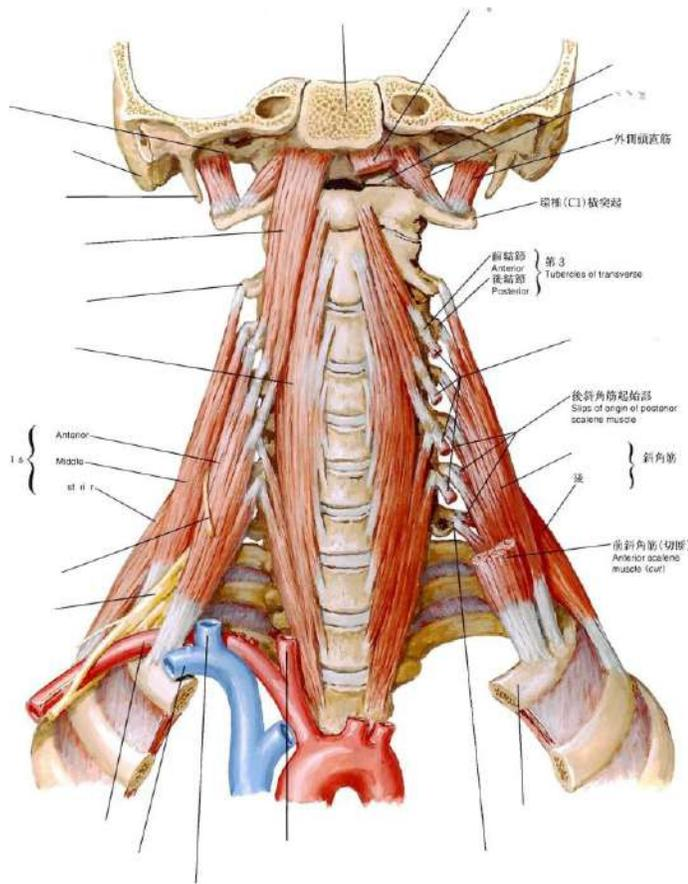

175

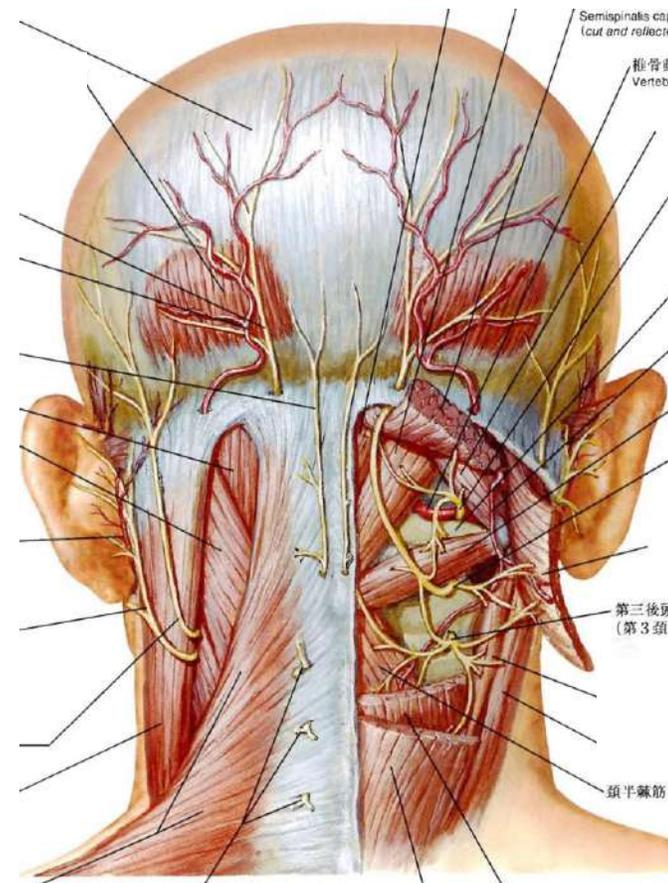

横隔膜
心膜
壁側胸膜



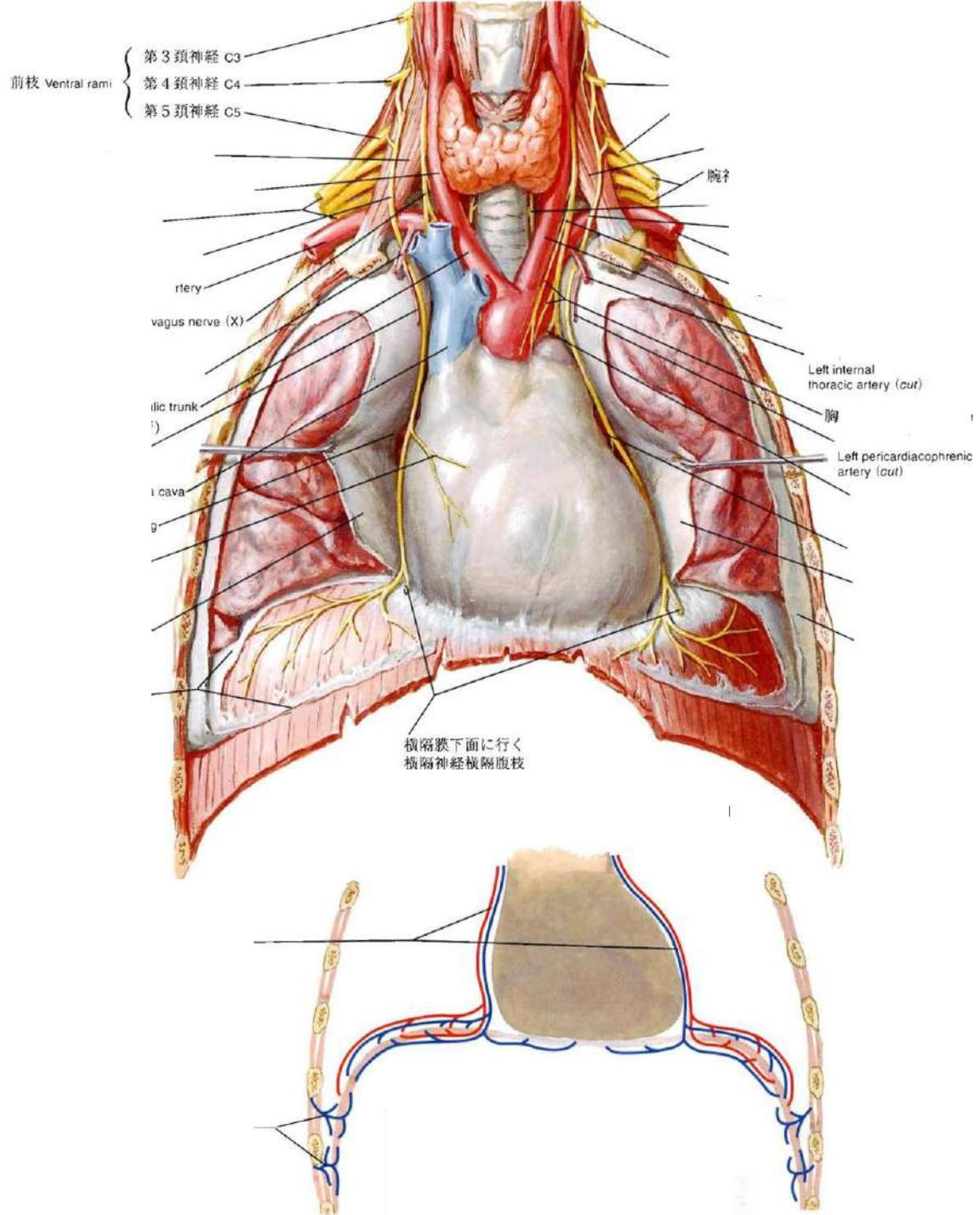

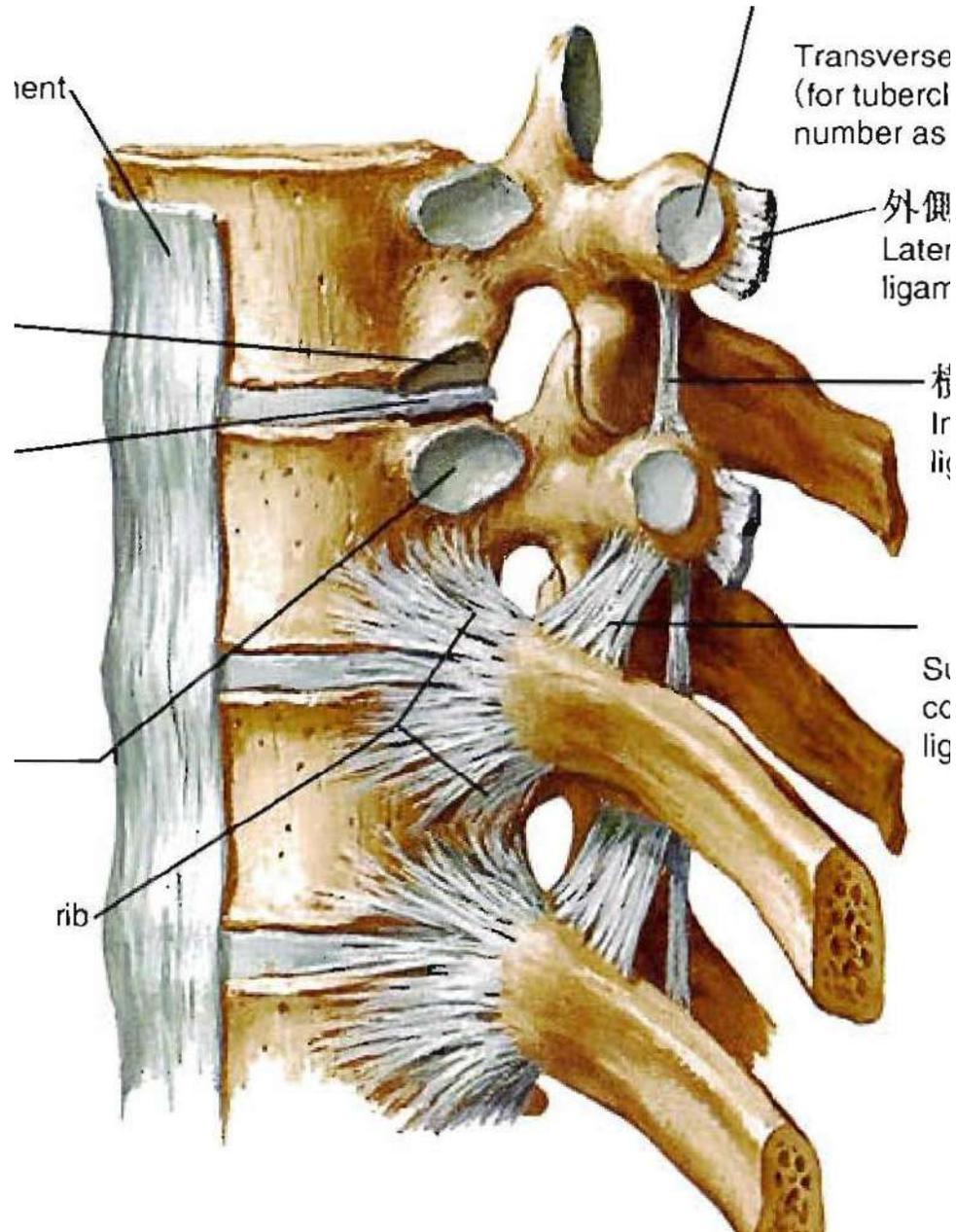

椎間結合 (椎間円板)
 椎間関節
 椎間孔
 肋椎関節



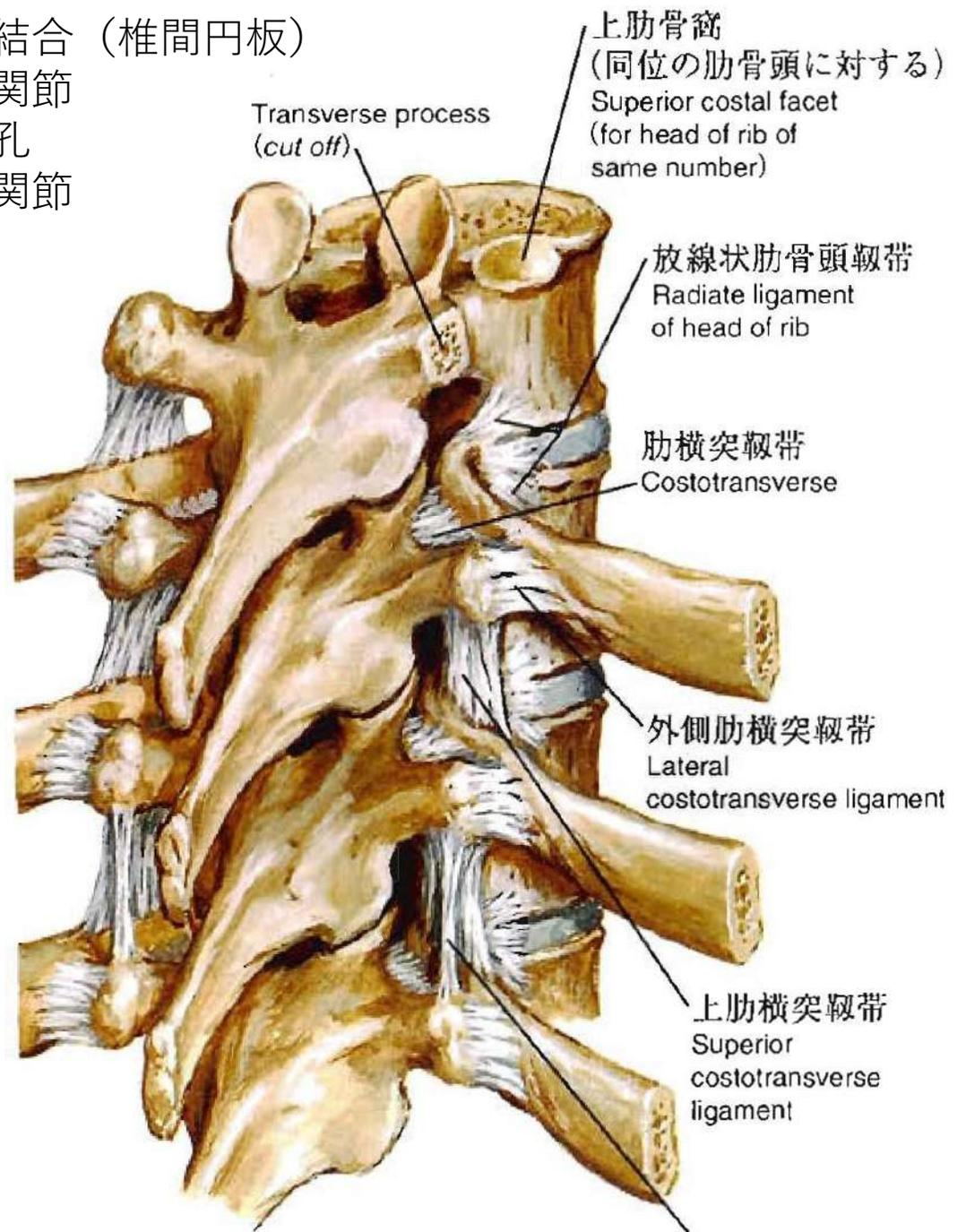

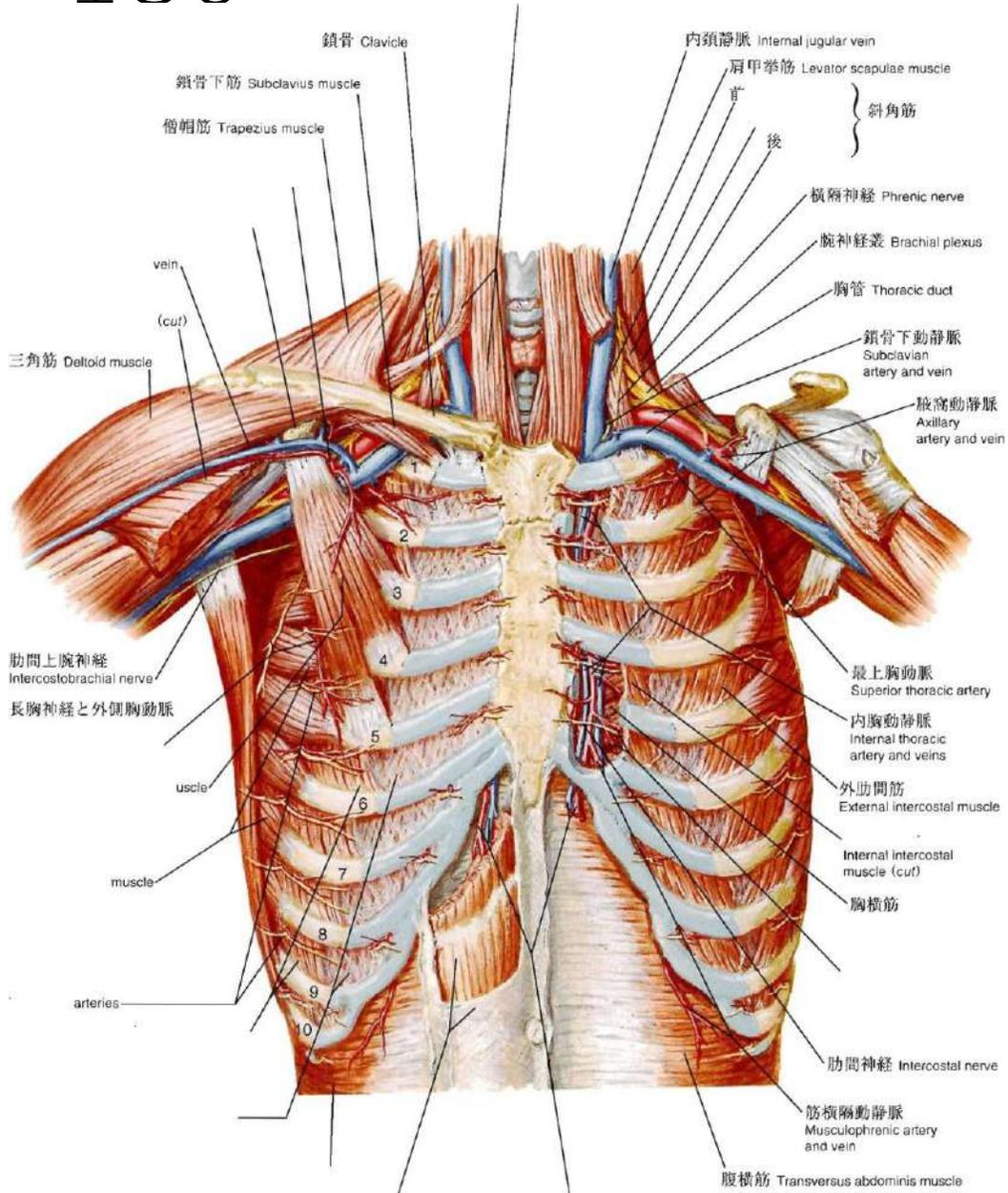

胸筋 (胸壁)

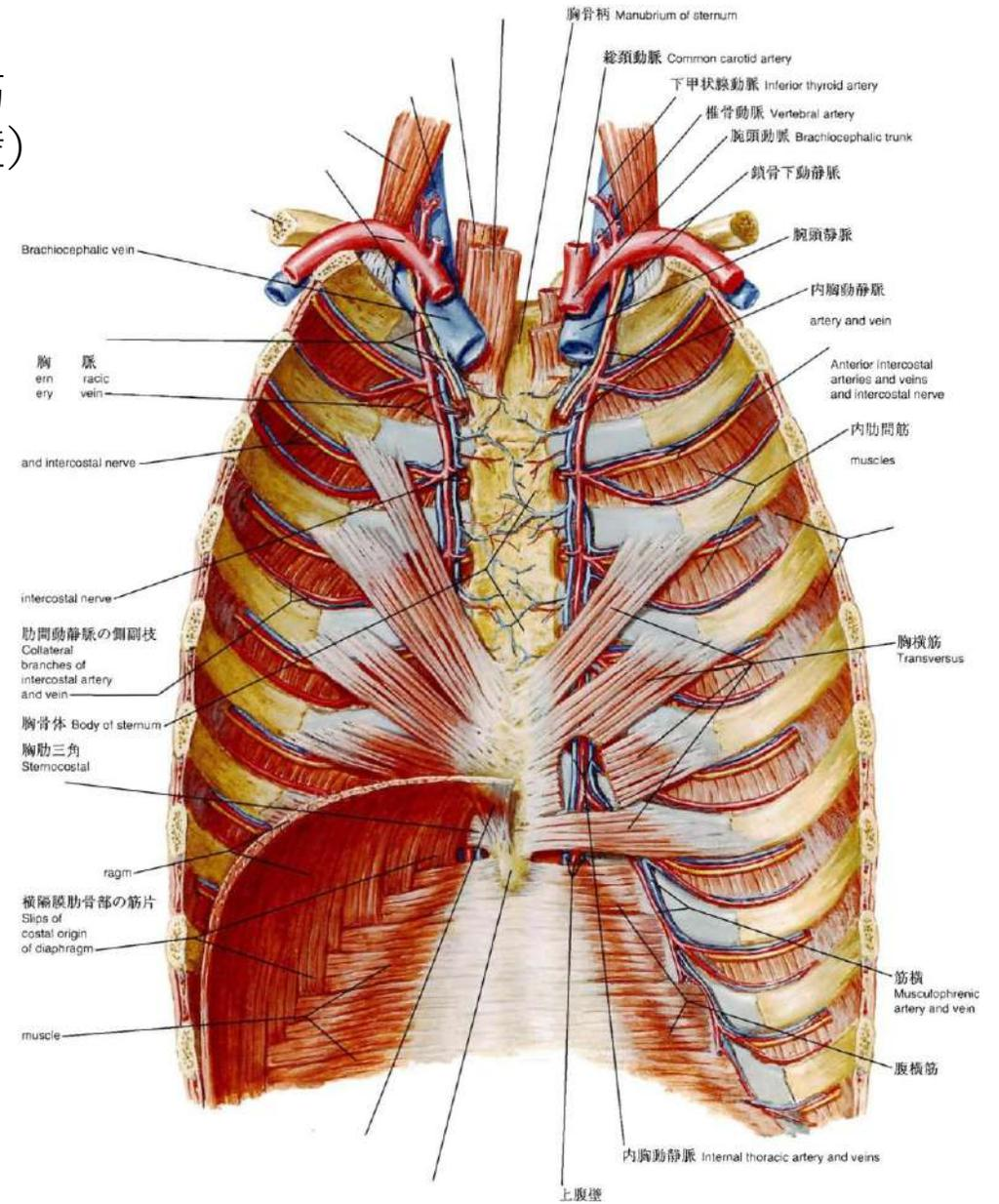

246

腹筋・会陰筋 (腹壁・骨盤下口)



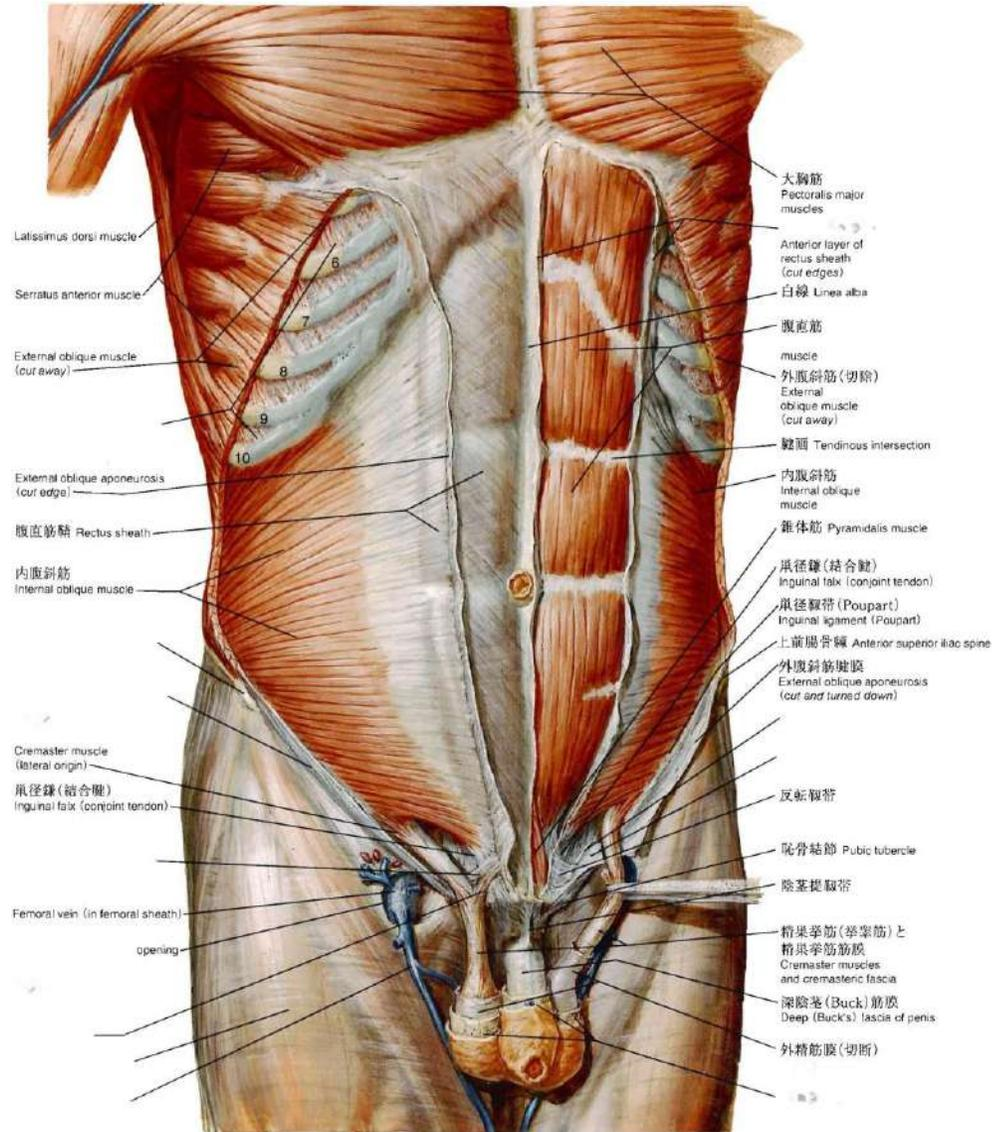

249



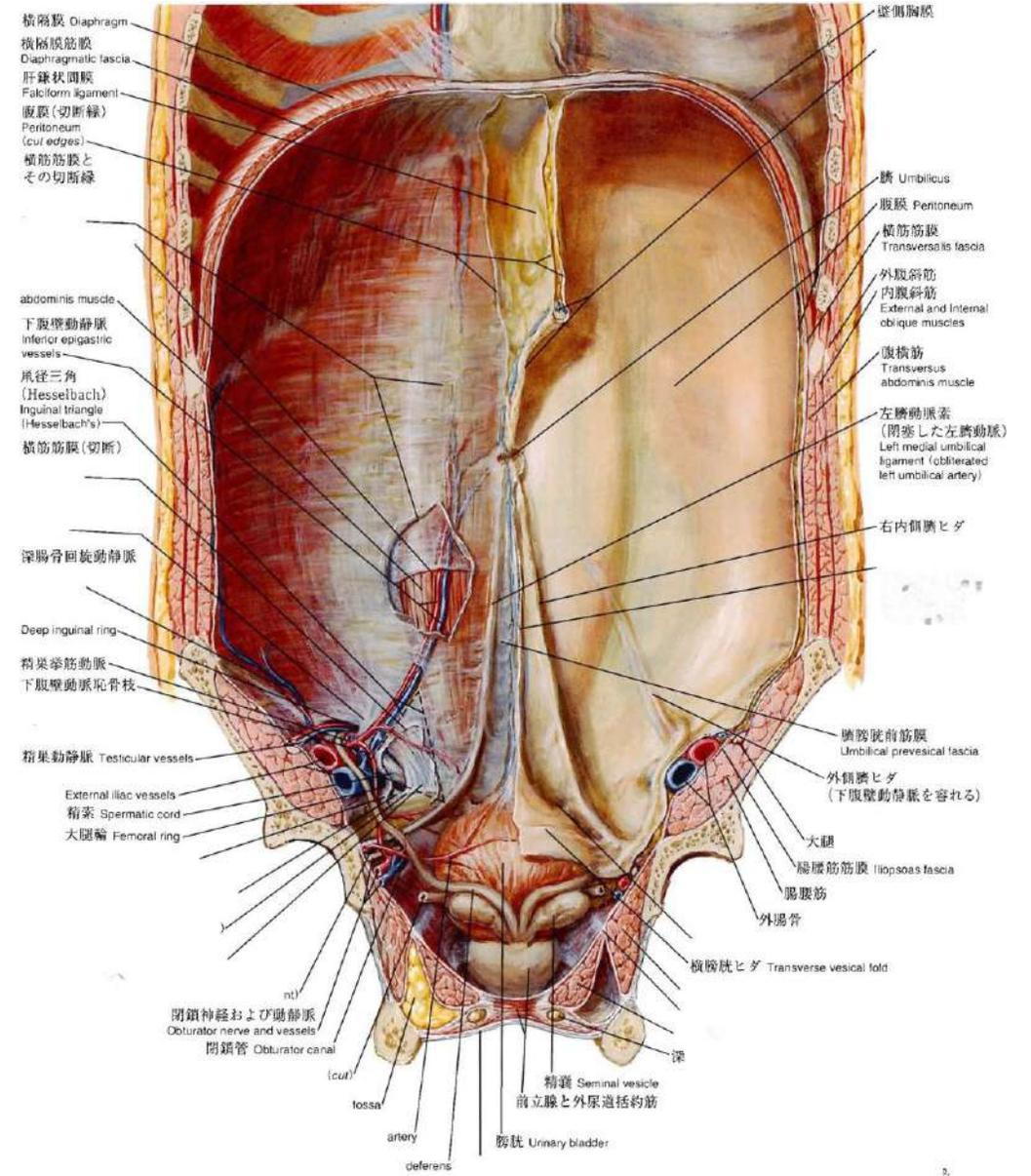

357

尿生殖隔膜 (♀)
外尿道括約筋

clitoris

尿道圧迫筋

fice

前庭球への動脈
Artery to bulb
of vestibule

Perineal membrane
(cut and deflected)

内陰部動脈
Internal pudendal
(clitoral) artery

浅会陰 (Colles) 筋膜の断端

C. Machado
— M.D.

大前庭 (Bartholin) 腺管
Greater vestibular
(Bartholin's) gland ducts

尿道腔括約筋

深会陰横筋

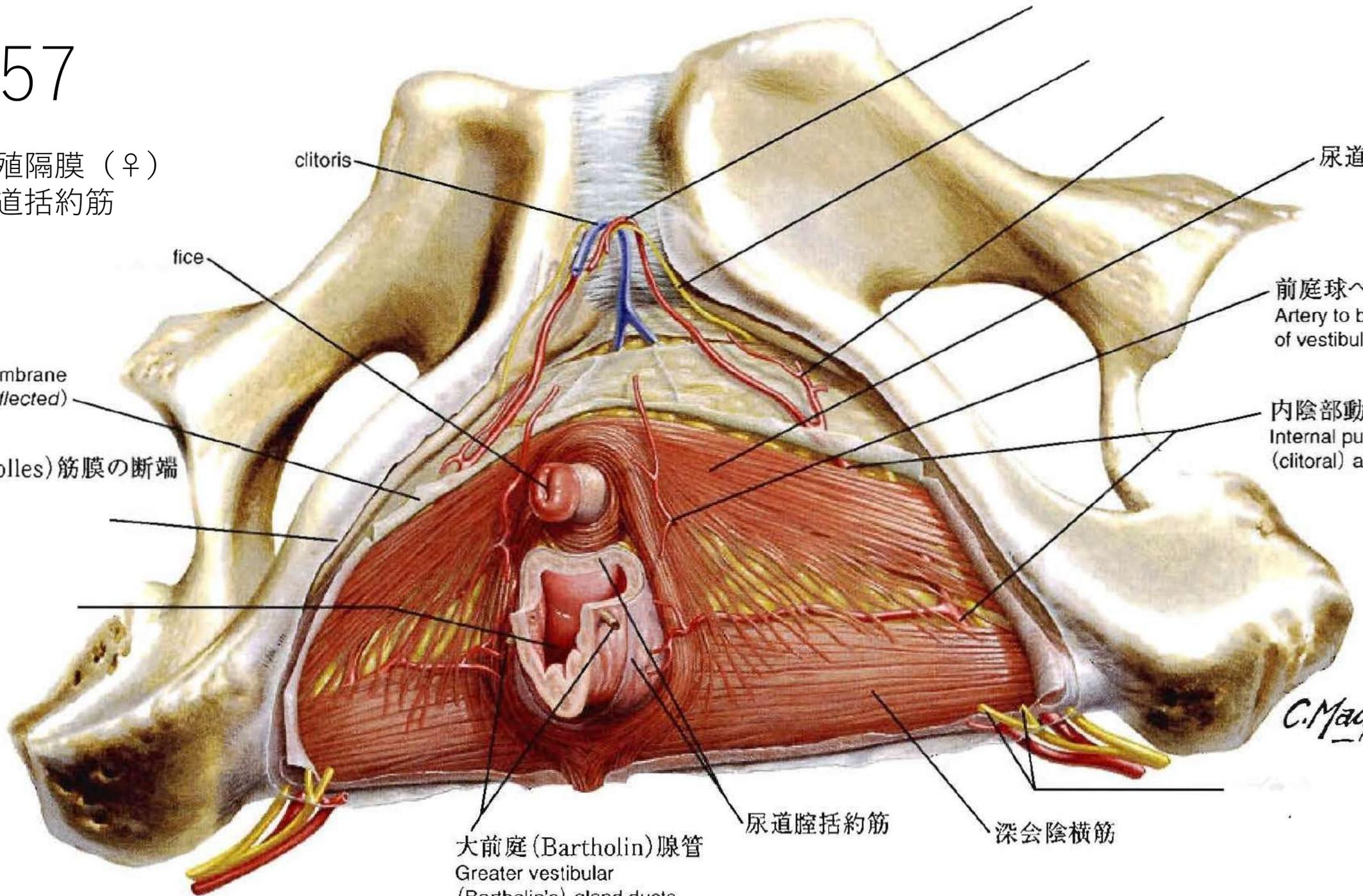

361

尿生殖隔膜 (♂)
外尿道括約筋
內尿道括約筋

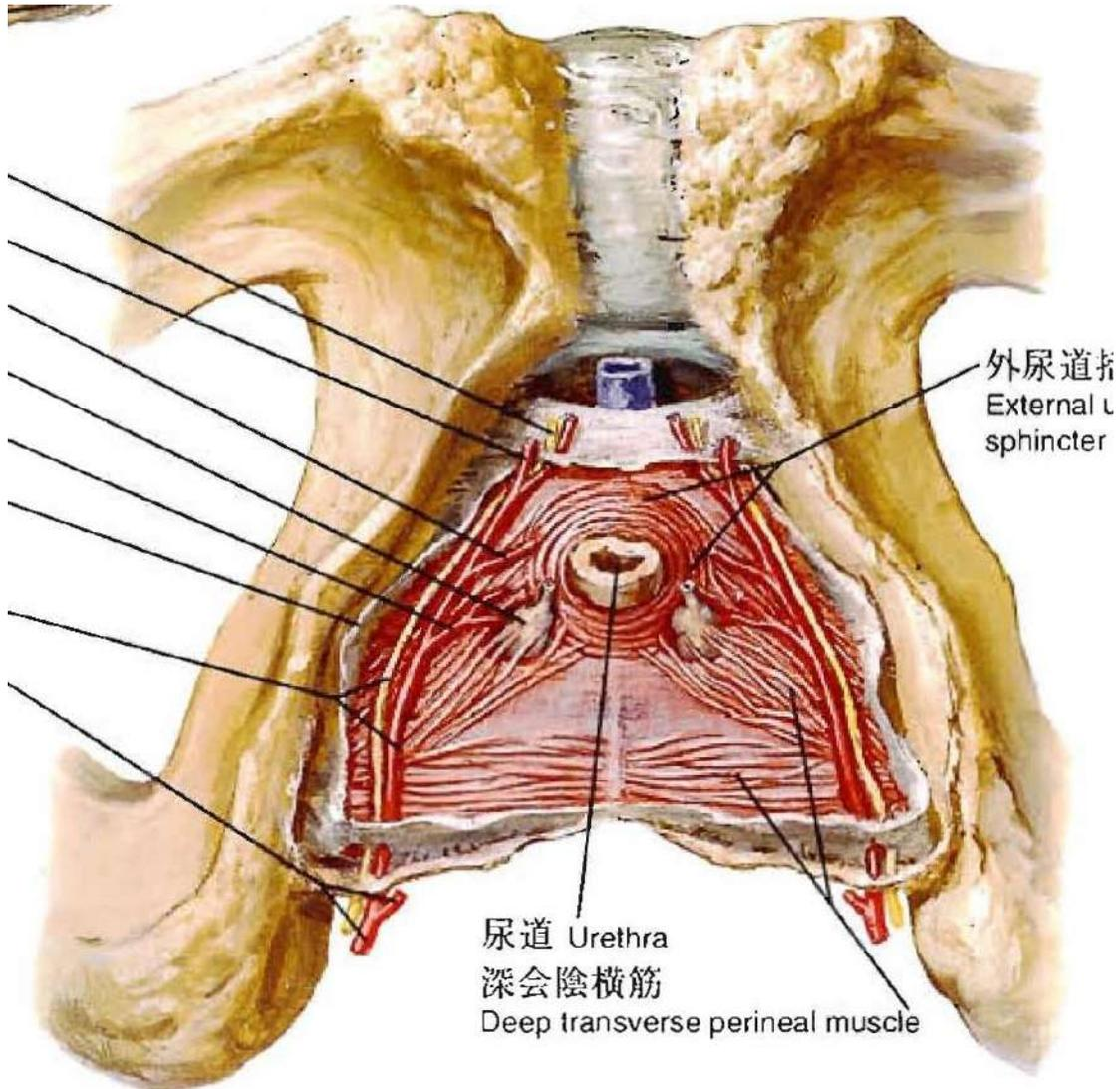

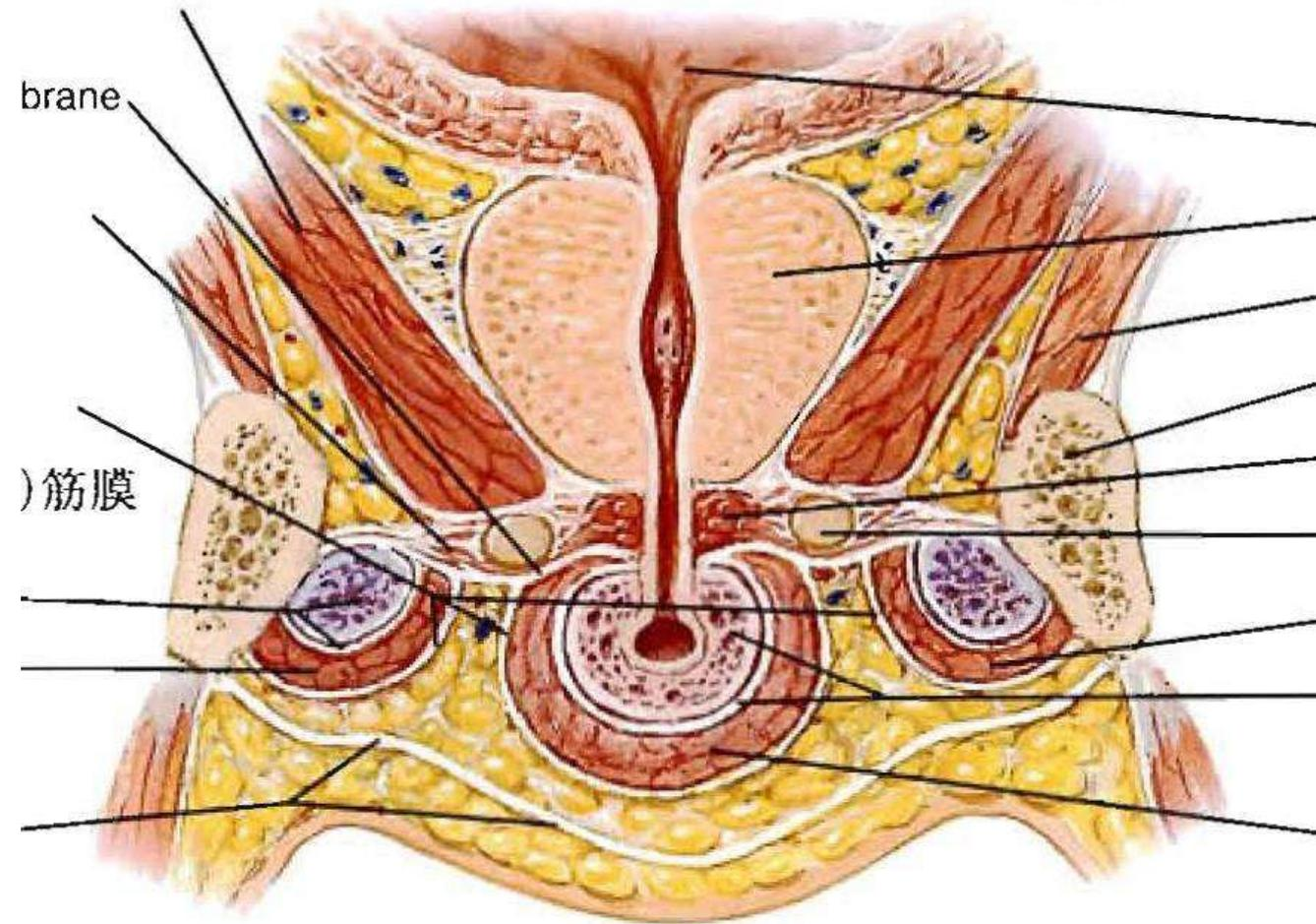

骨盤隔膜
(骨盤下口)

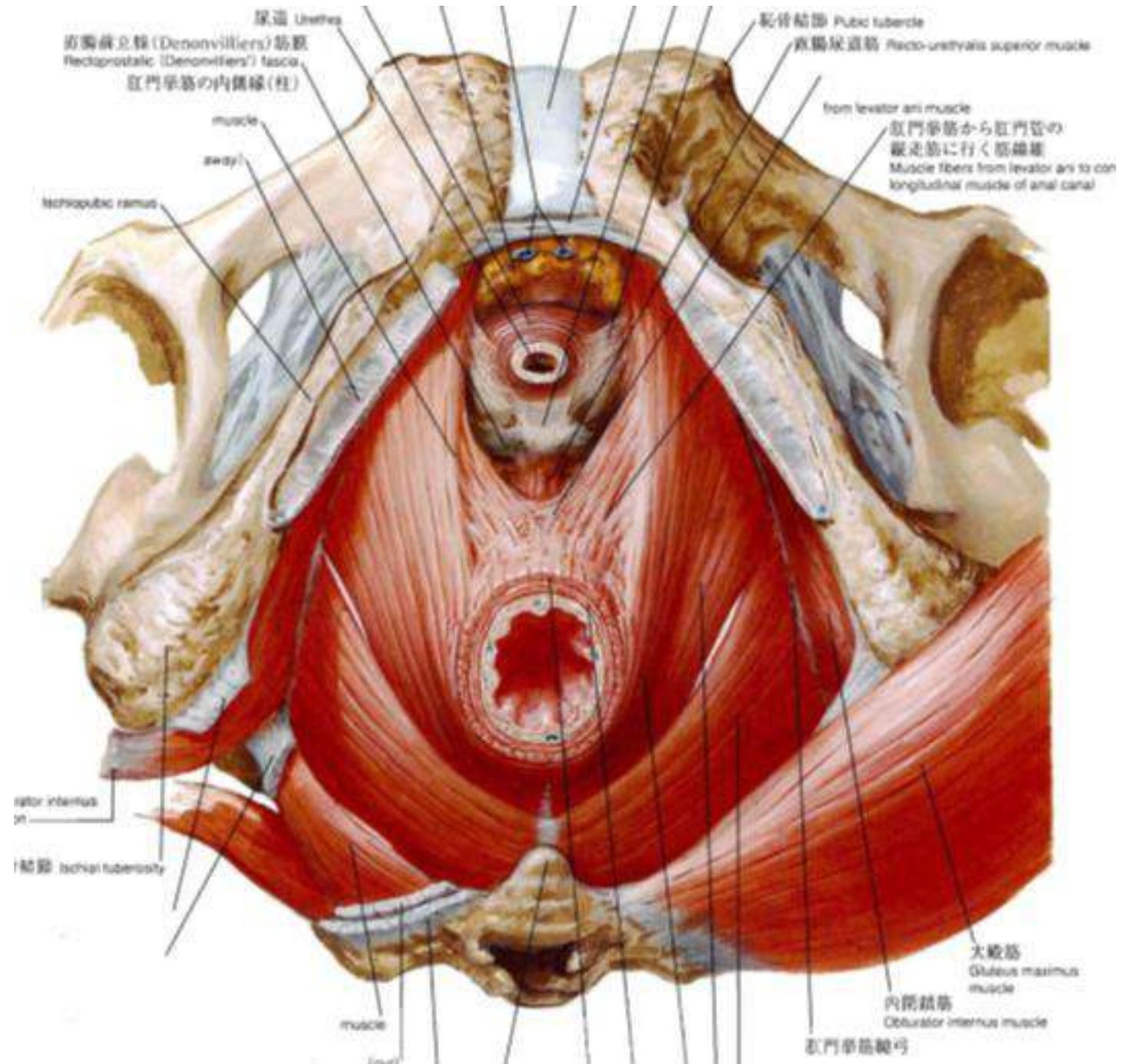

370

外肛門括約筋
內肛門括約筋



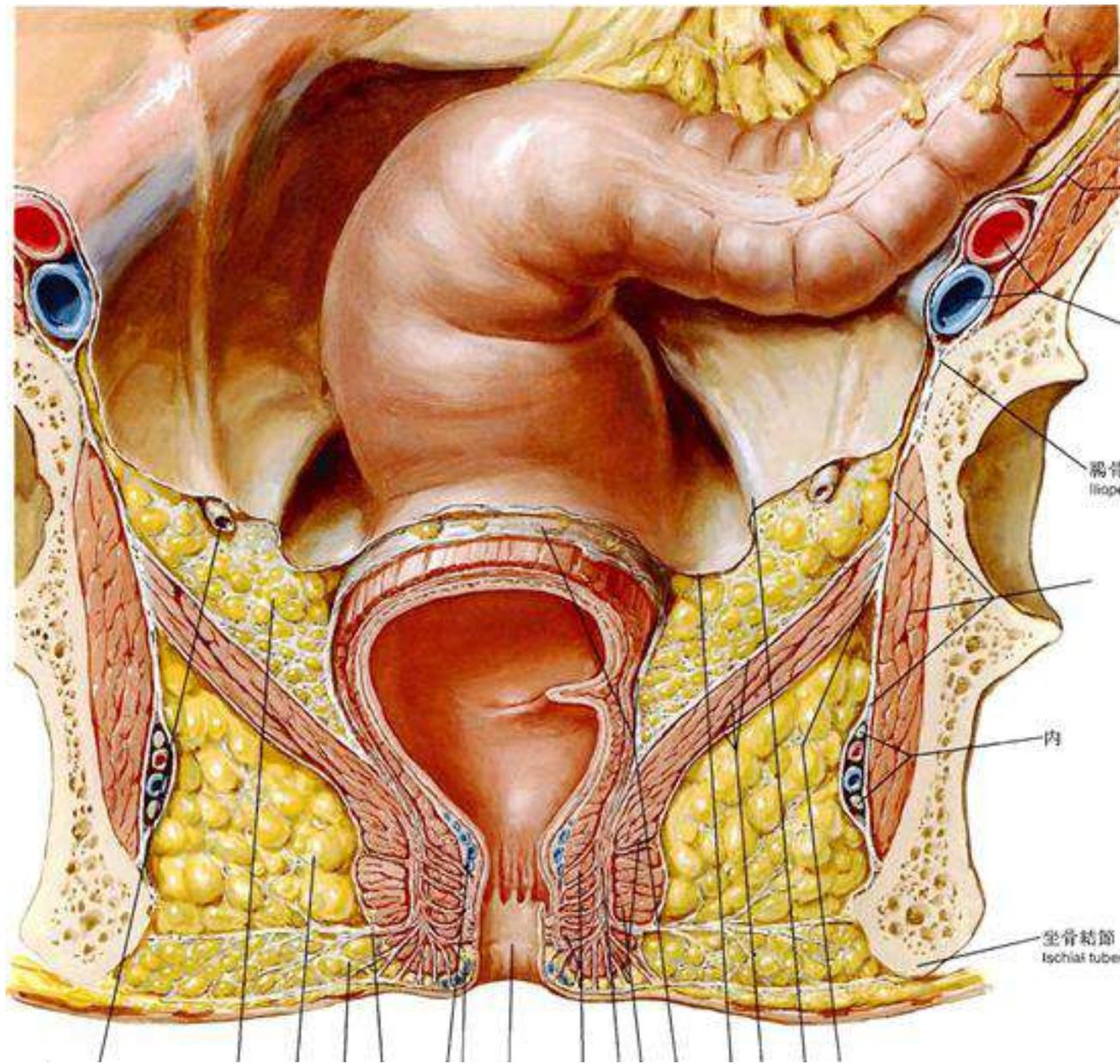

372



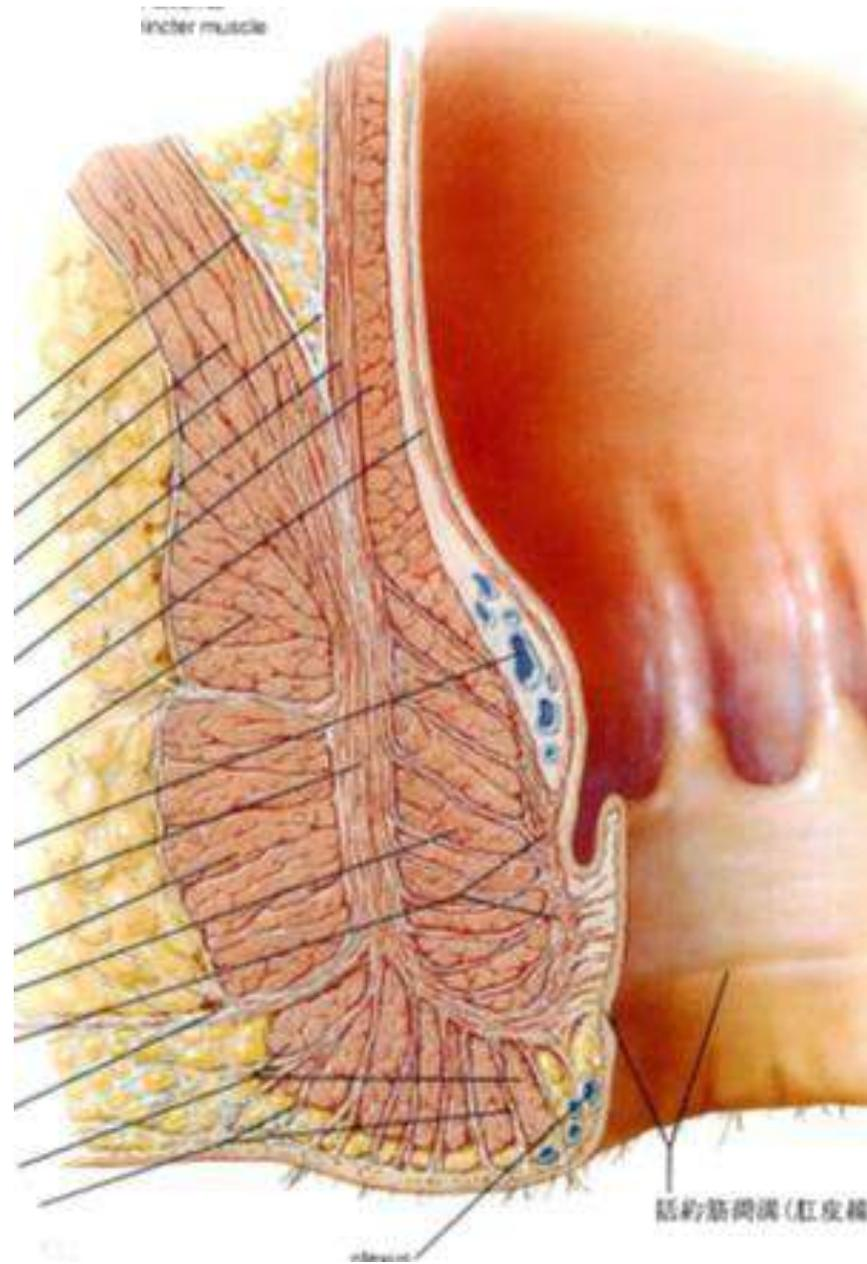

359



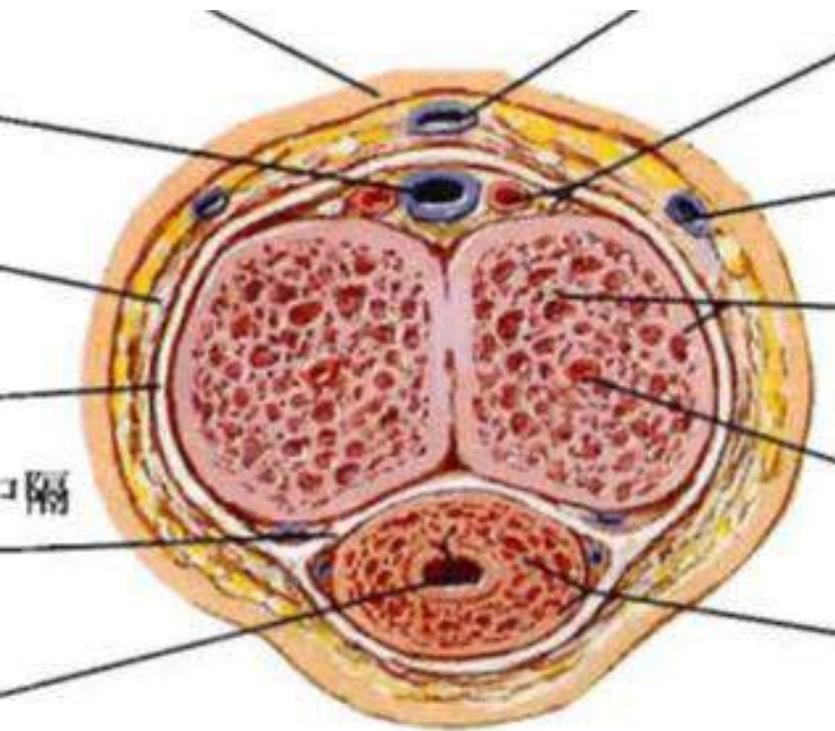

陰莖深動脈 (勃起)
精管筋層・內尿道括約筋 (射精)

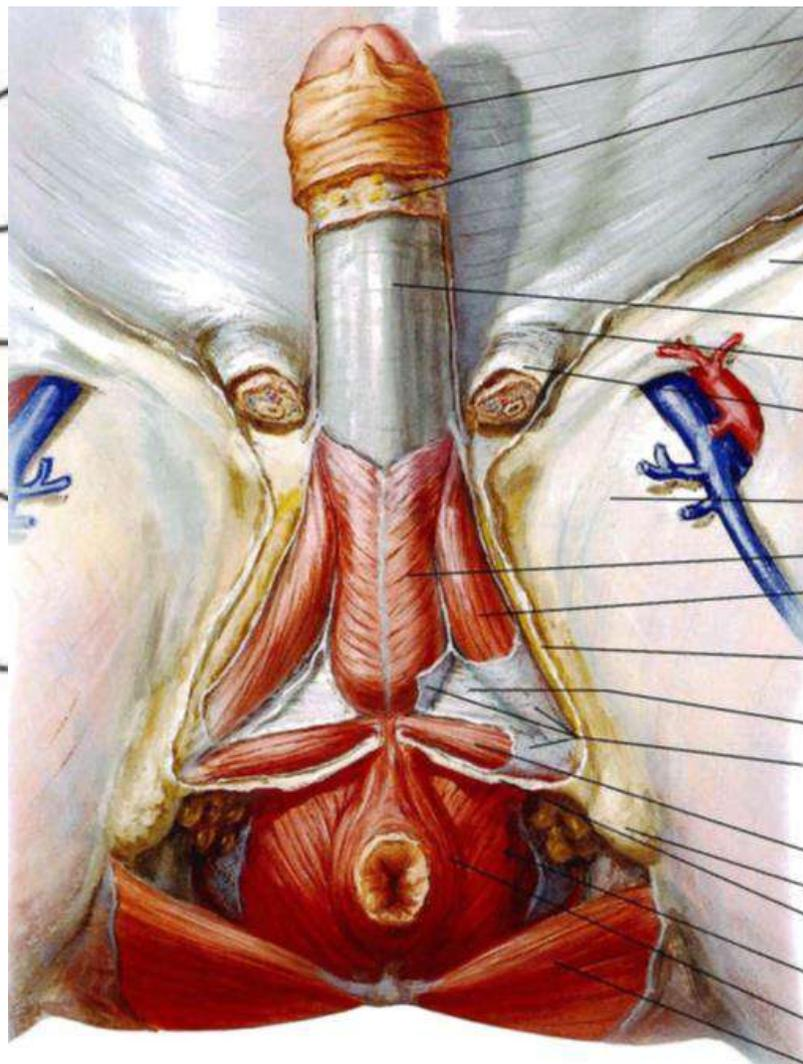

362



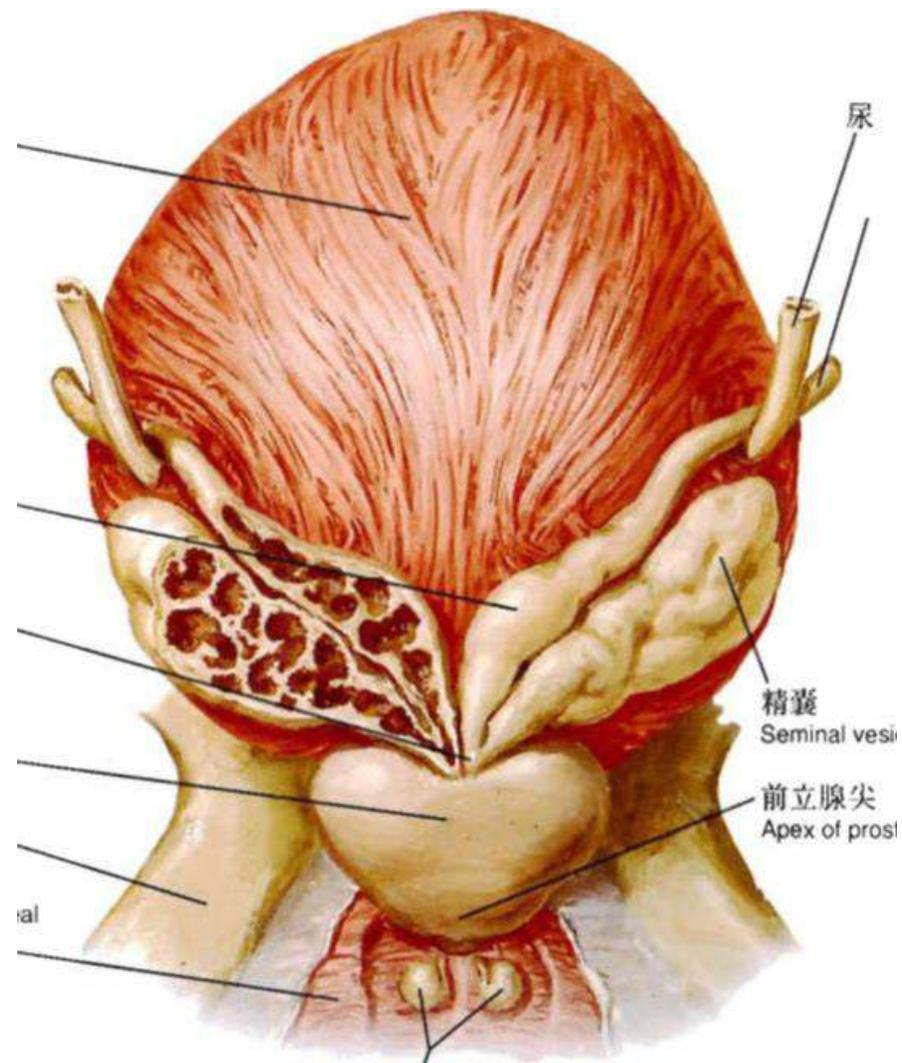

尿
精囊
Seminal vesicle
前立腺尖
Apex of prostate

158



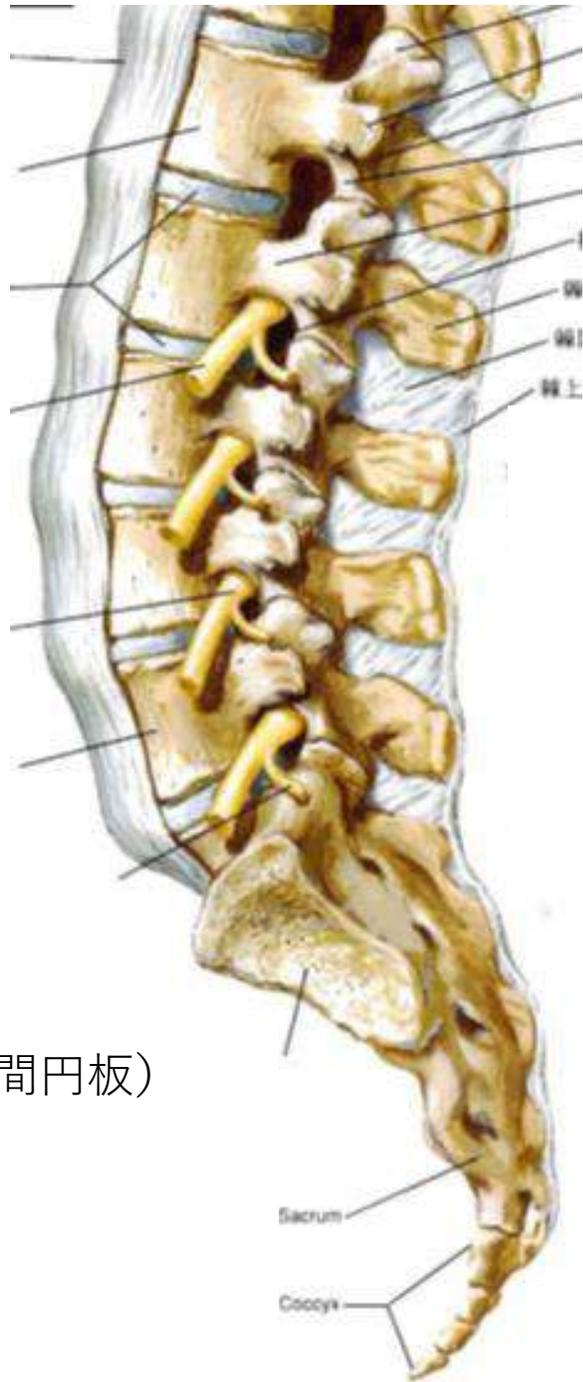

椎間結合 (椎間円板)
椎間關節

椎間孔
脊髓神經

159

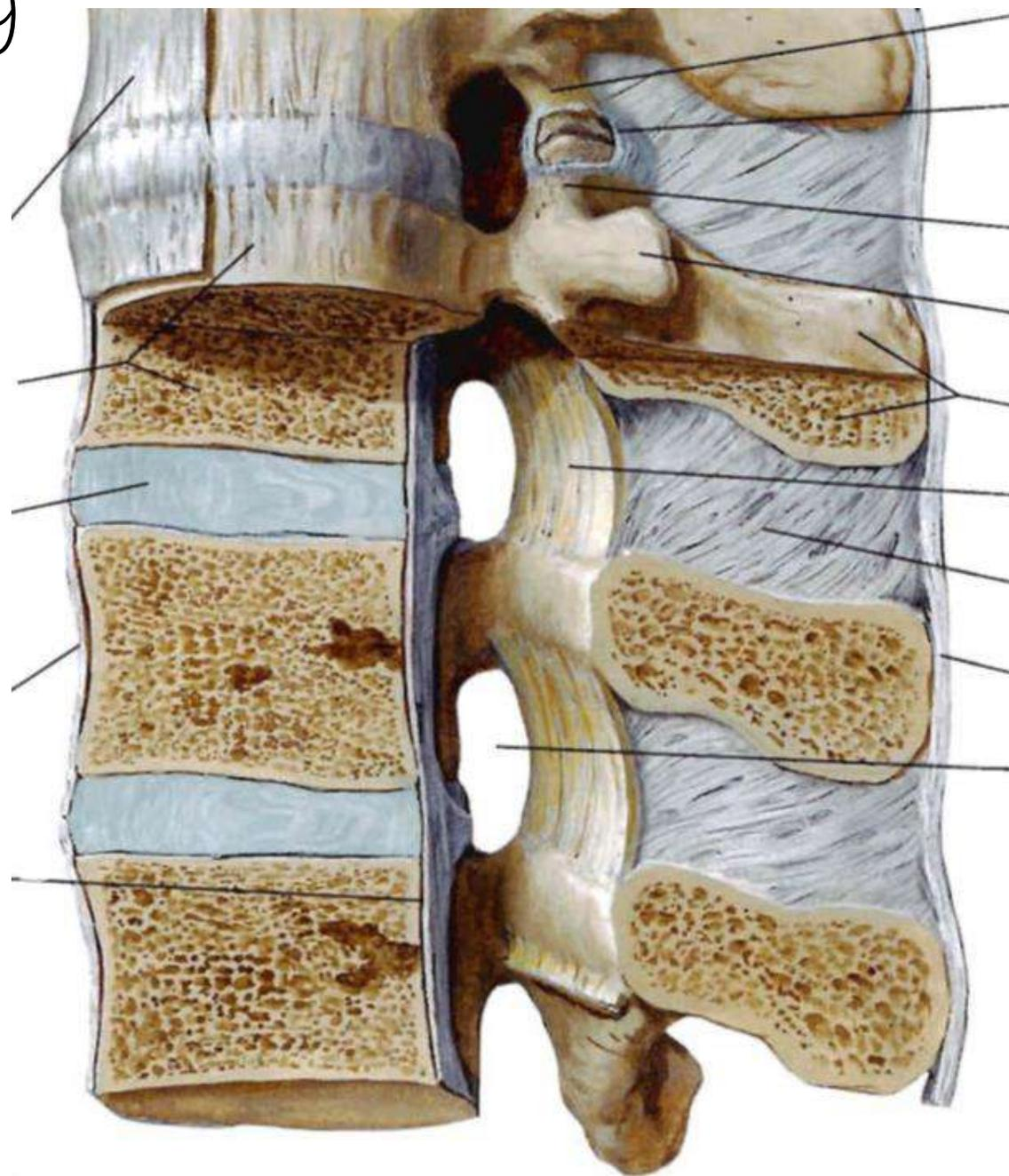

172

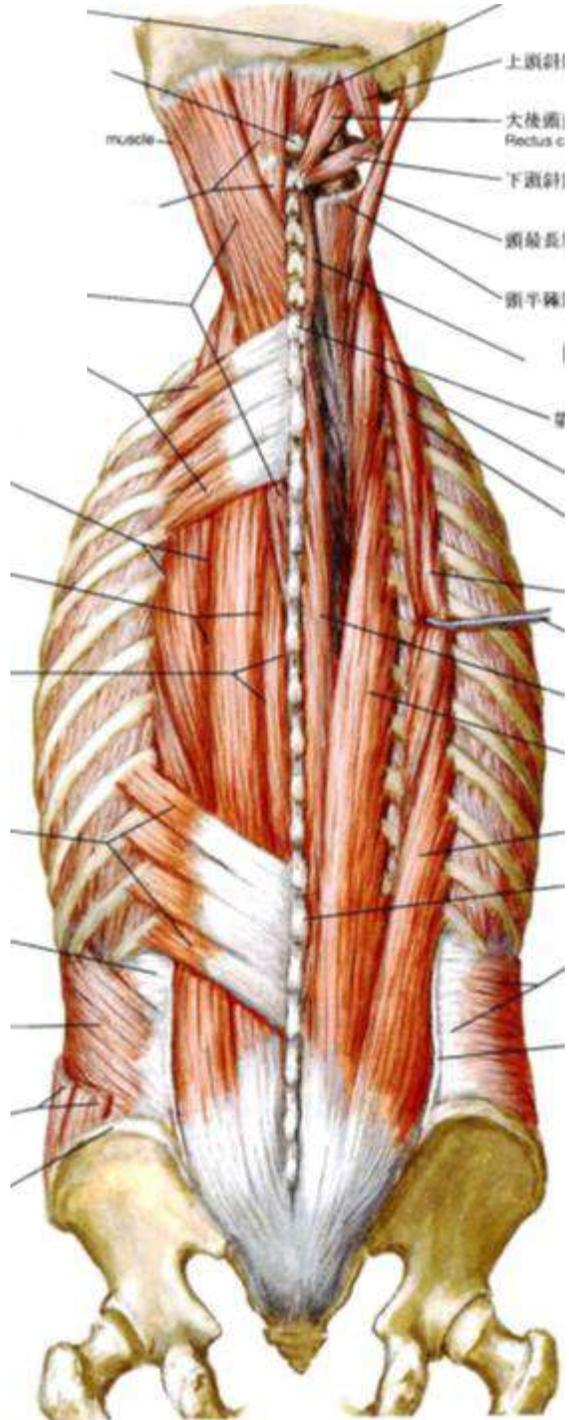

脊柱起立筋 (伸展)
腹直筋 (屈曲)

246

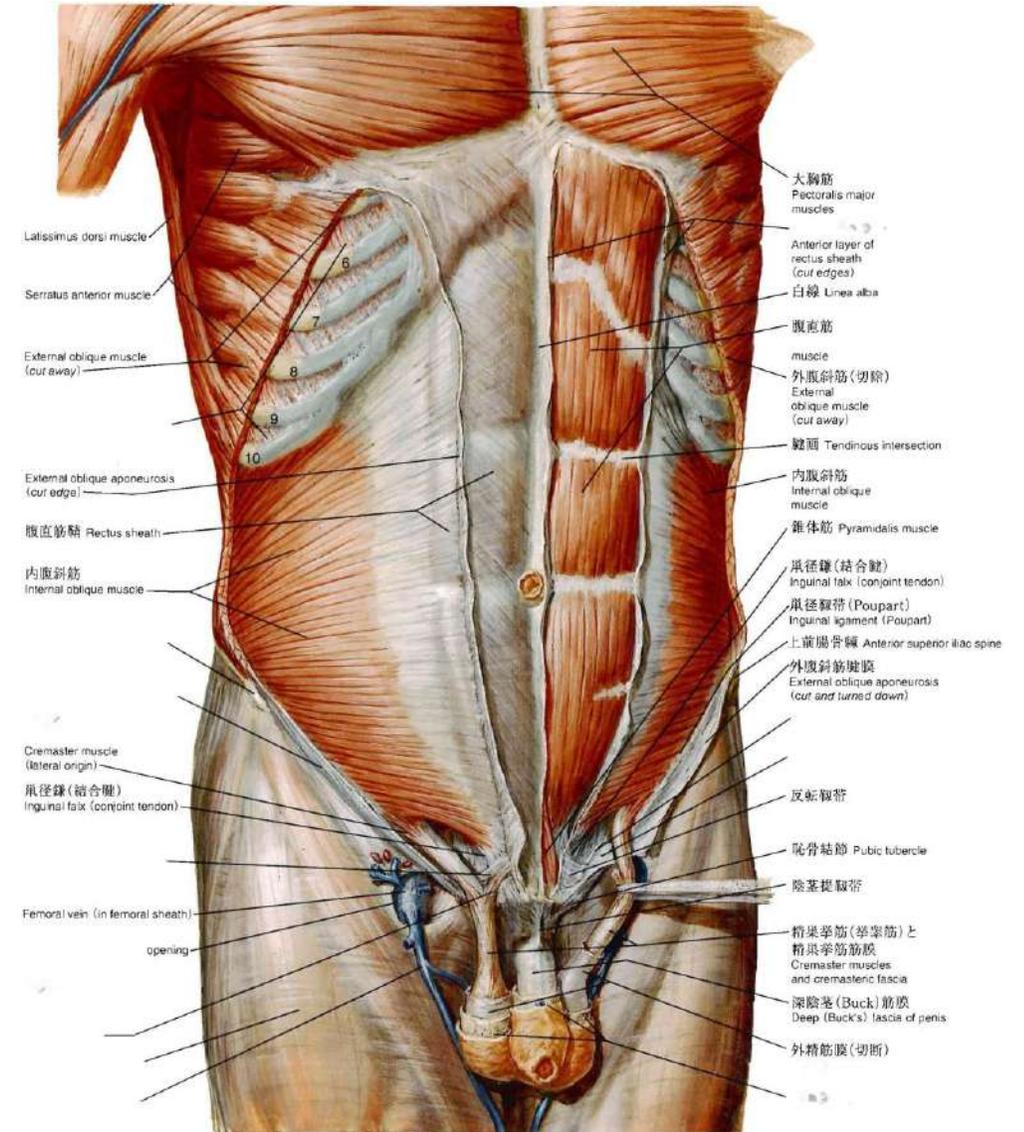

胸肋關節
胸鎖關節
關節凹板

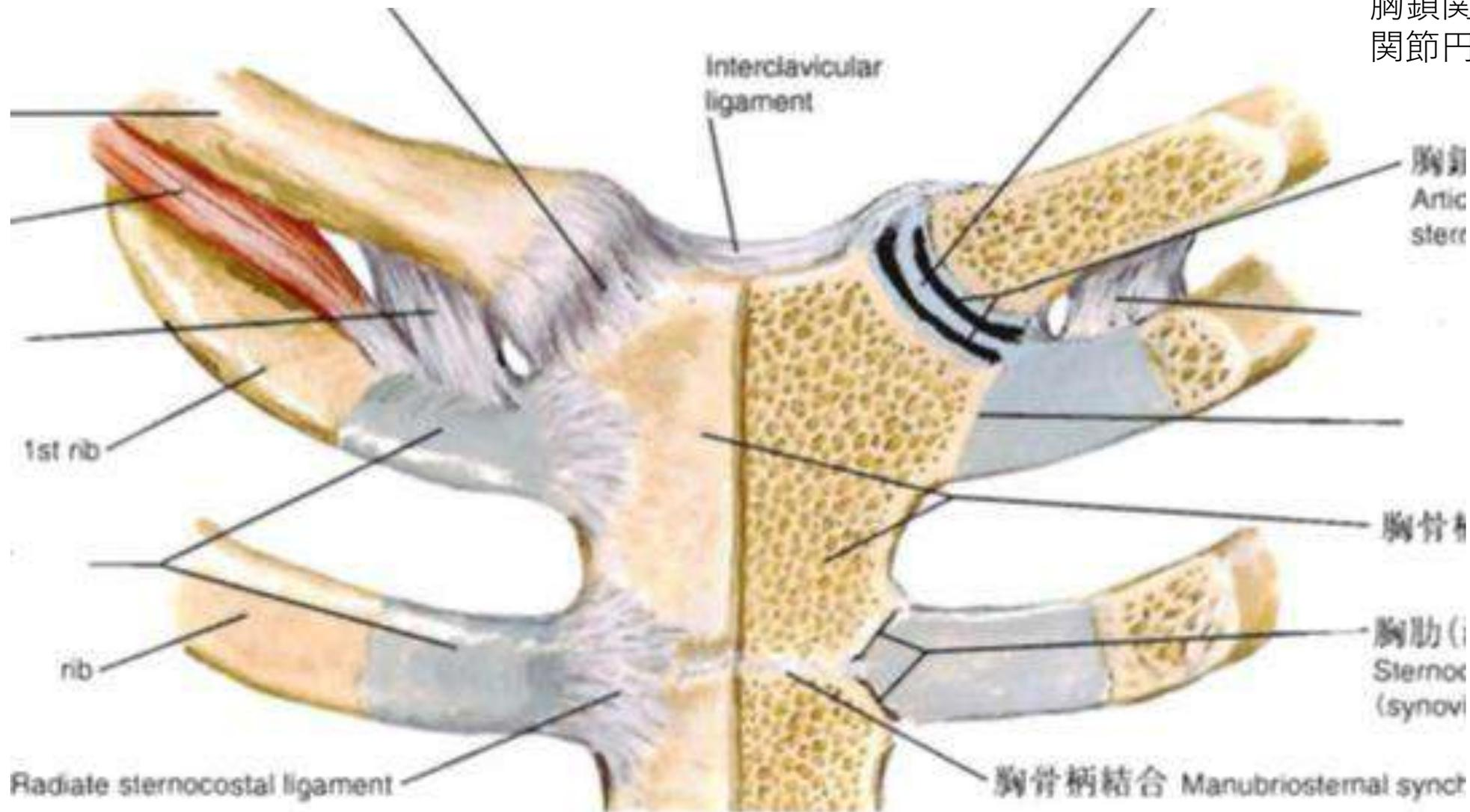

408 muscle

肩關節
關節唇
上腕二頭筋長頭腱
回旋筋腱板
三角筋
棘上筋



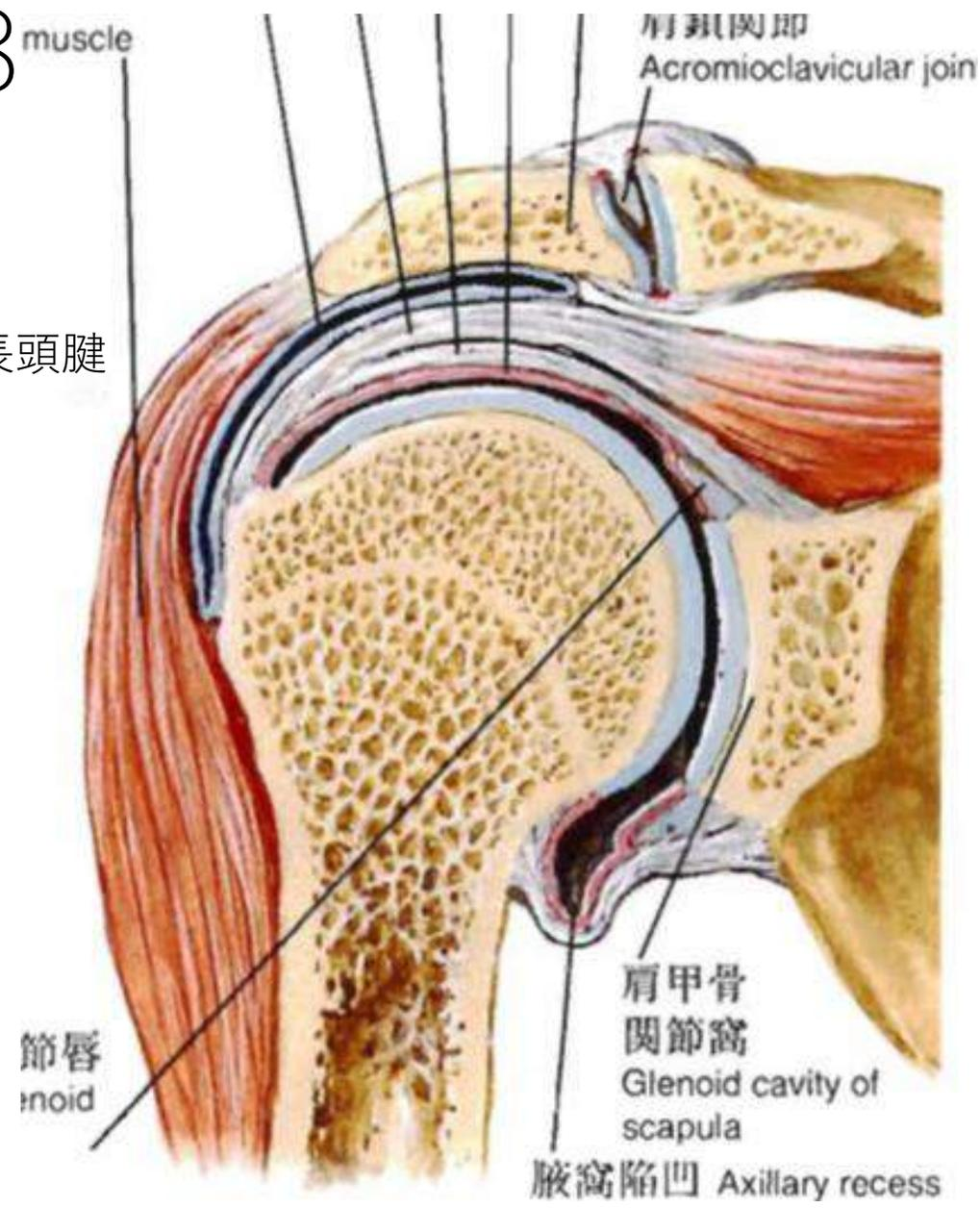

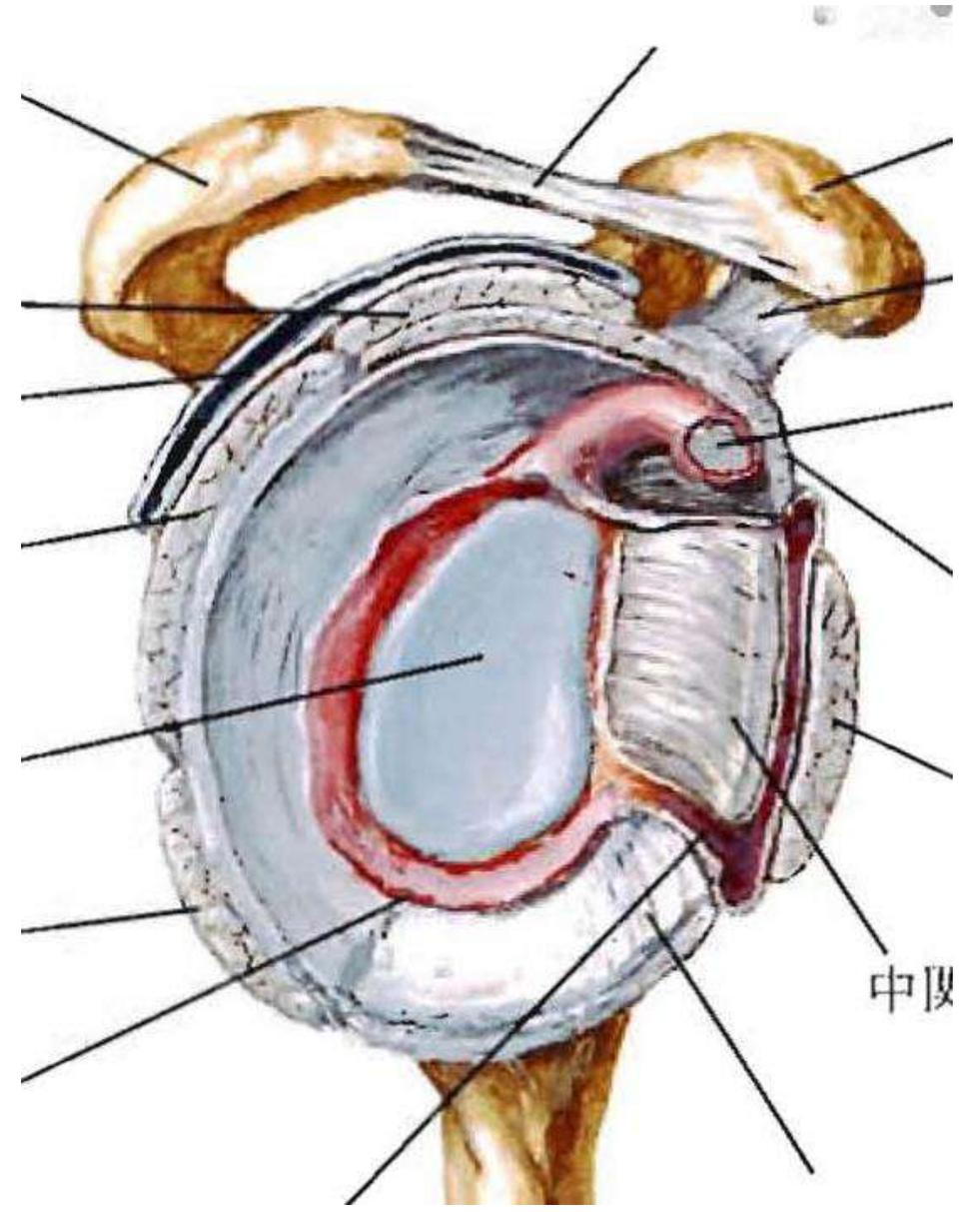

肘關節
側副韌帶
橈骨輪狀韌帶





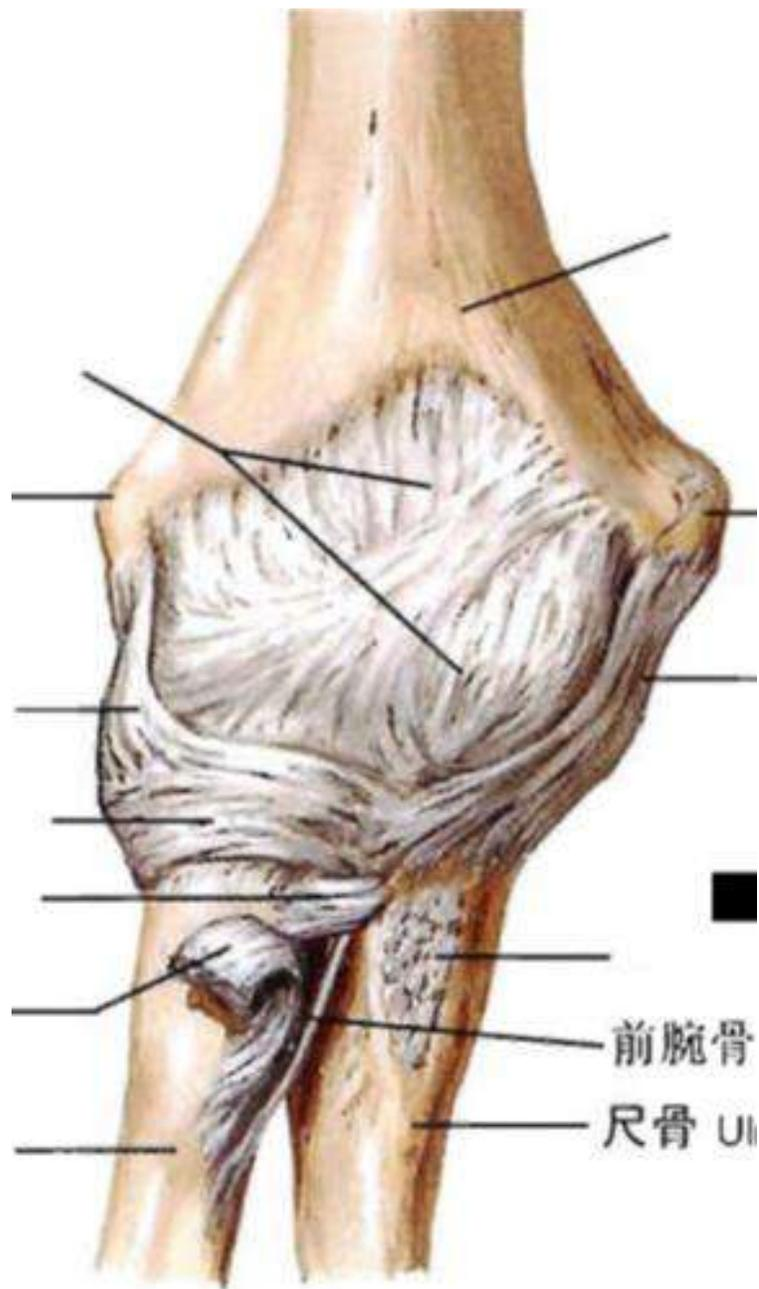

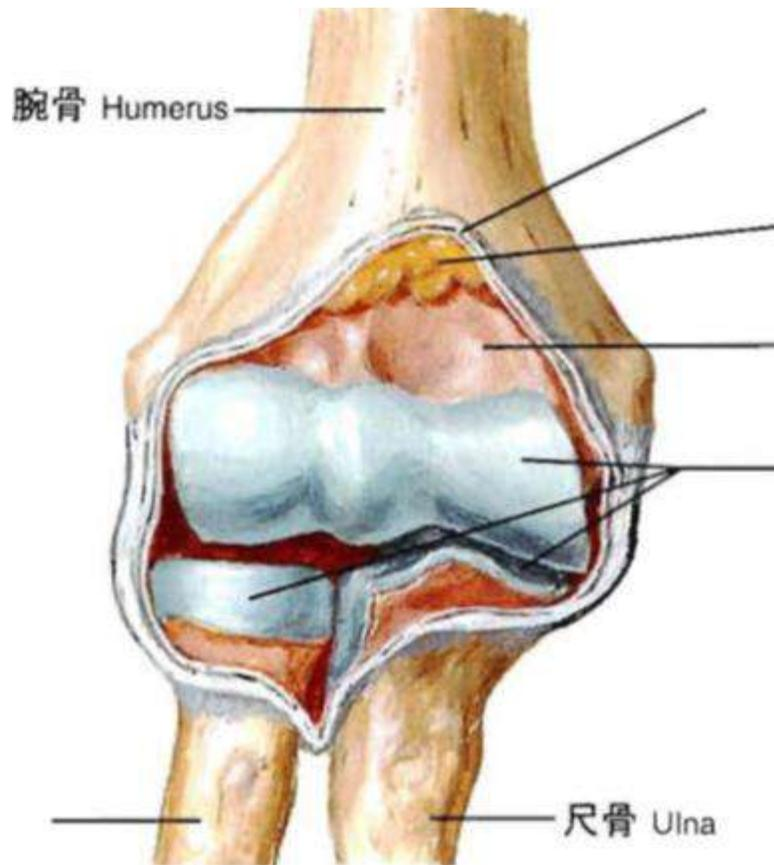

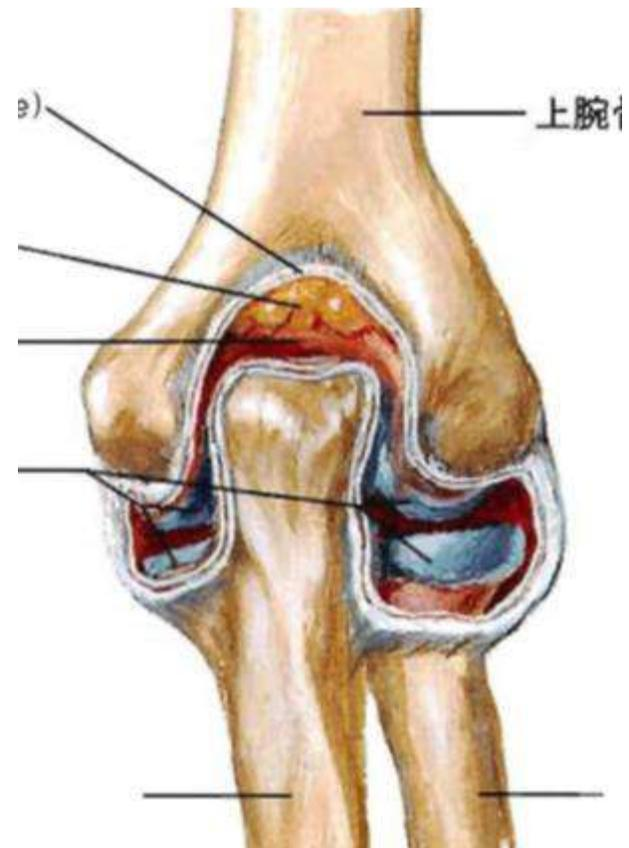

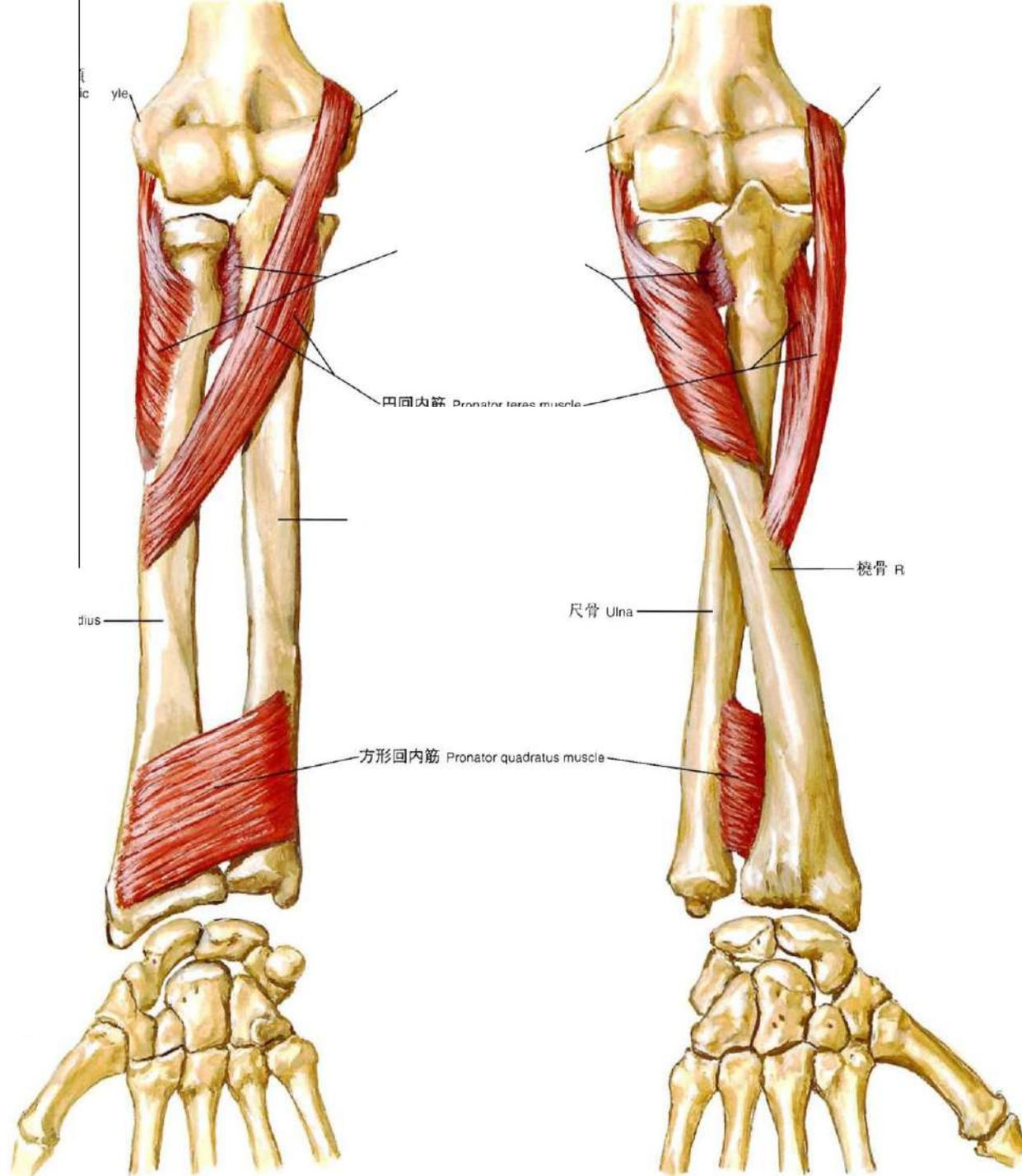

上腕二頭筋
回外筋
圓回內筋
方形回內筋

442



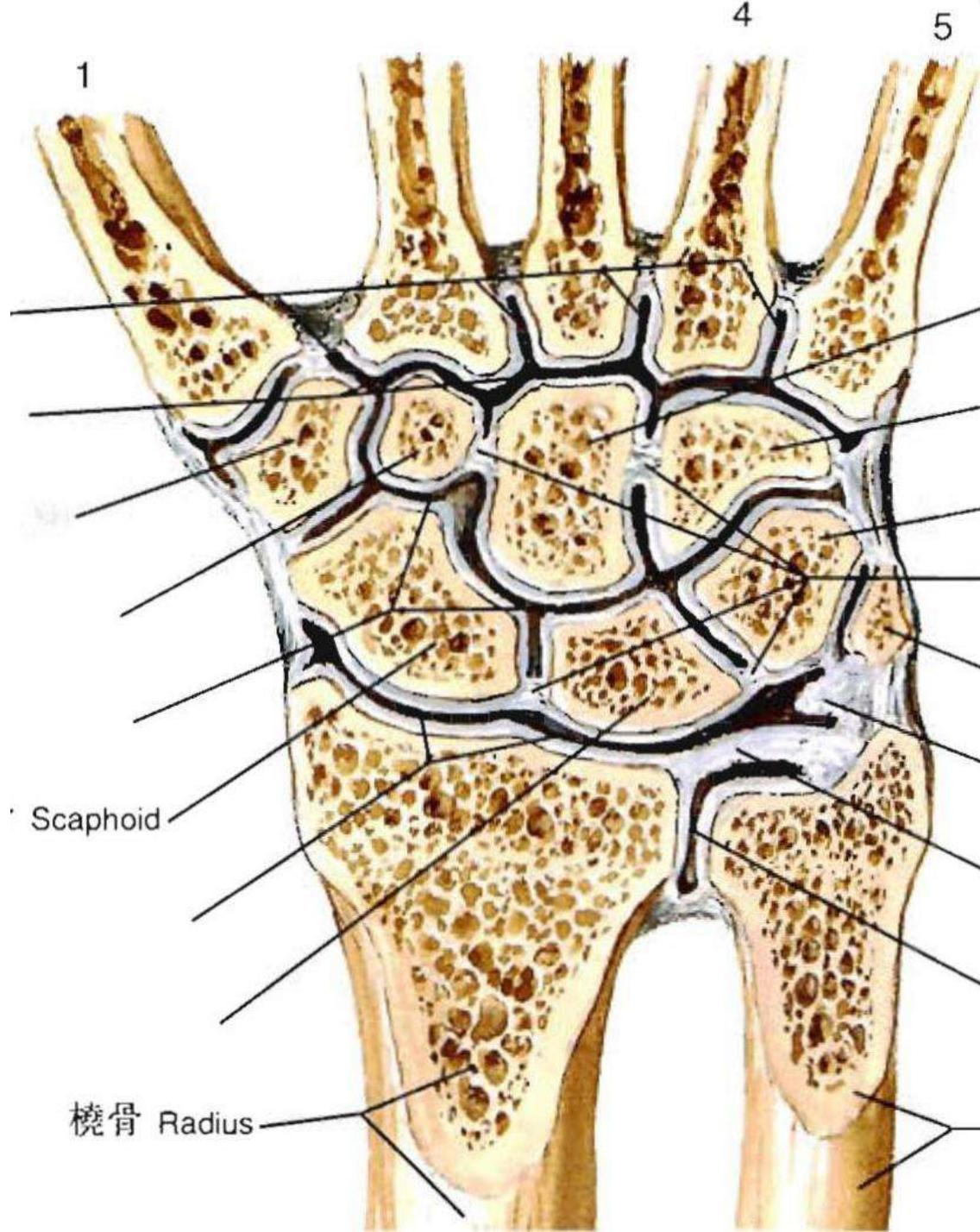

下橈尺關節
橈骨手根關節
關節凹板
關節半月

451

指伸筋
深指屈筋
浅指屈筋
虫様筋
骨間筋



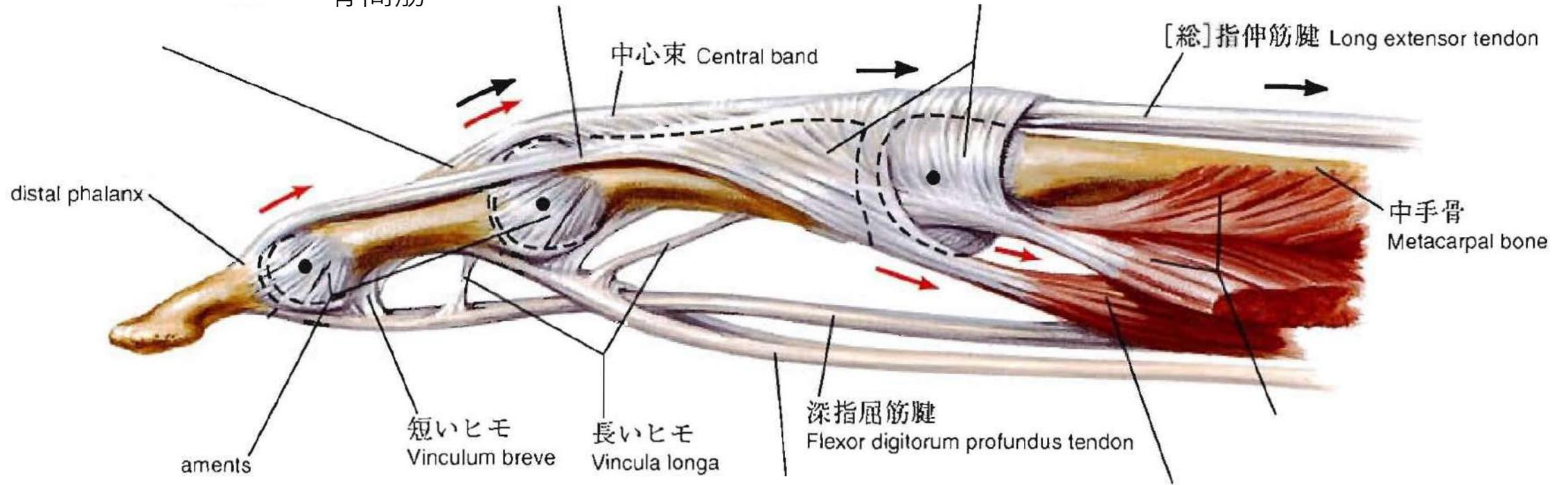

331



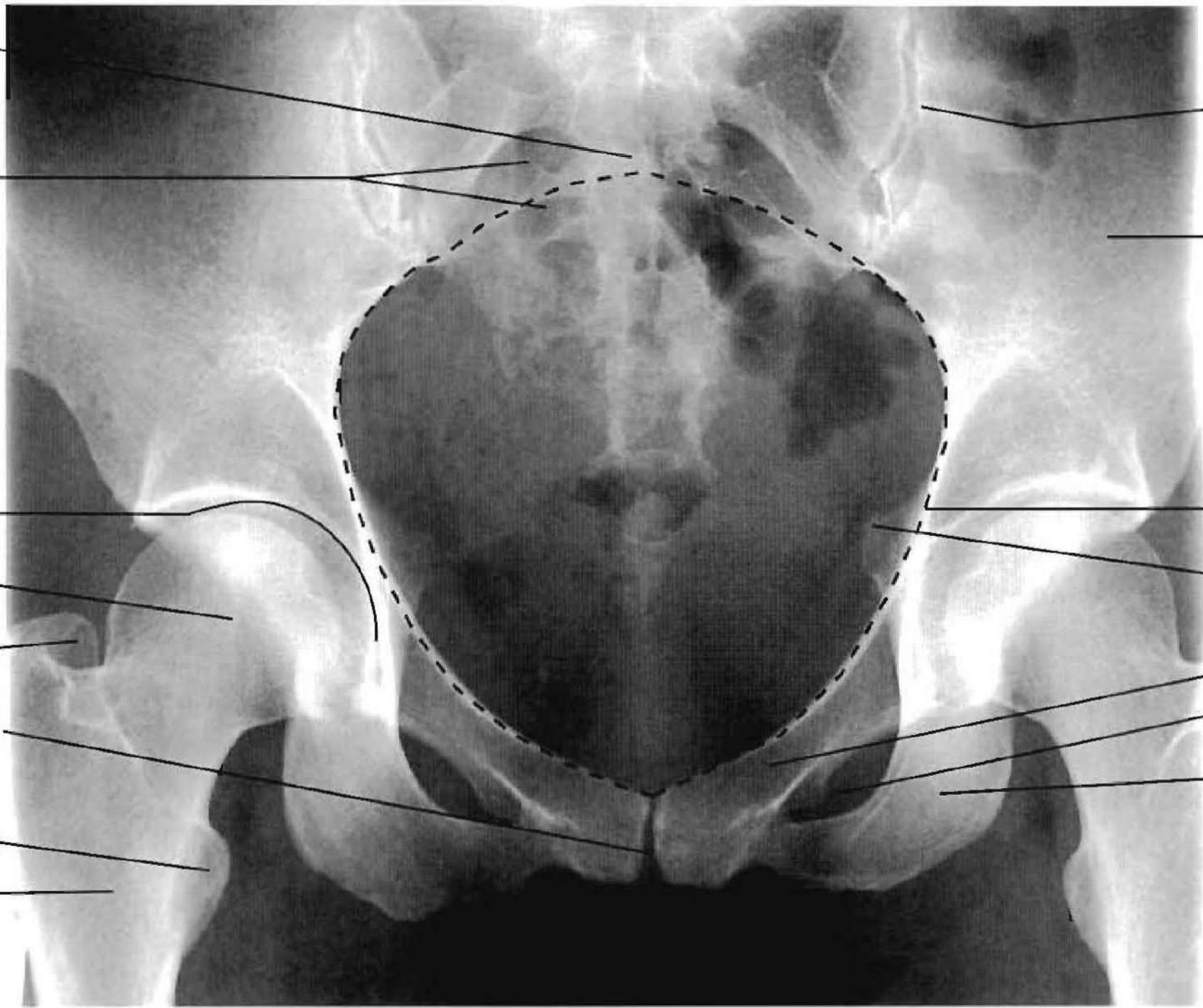

仙腸關節

腸骨 Ilium

小轉子 Lesser trochanter

大腿骨 Femur

股關節
寬骨臼
大腿骨頭



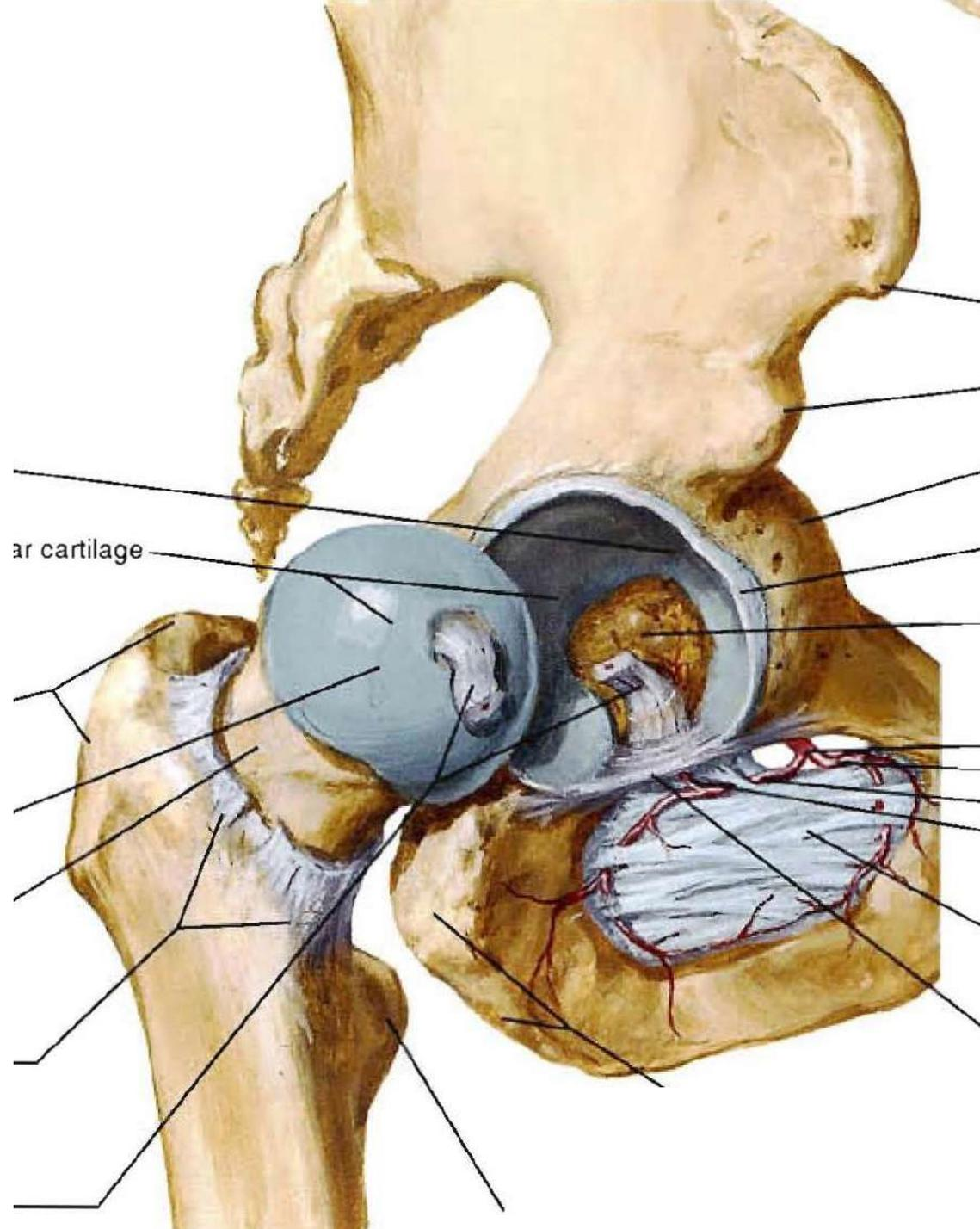

横隔膜
腰方形筋
側腹筋
腸腰筋
骨盤隔膜



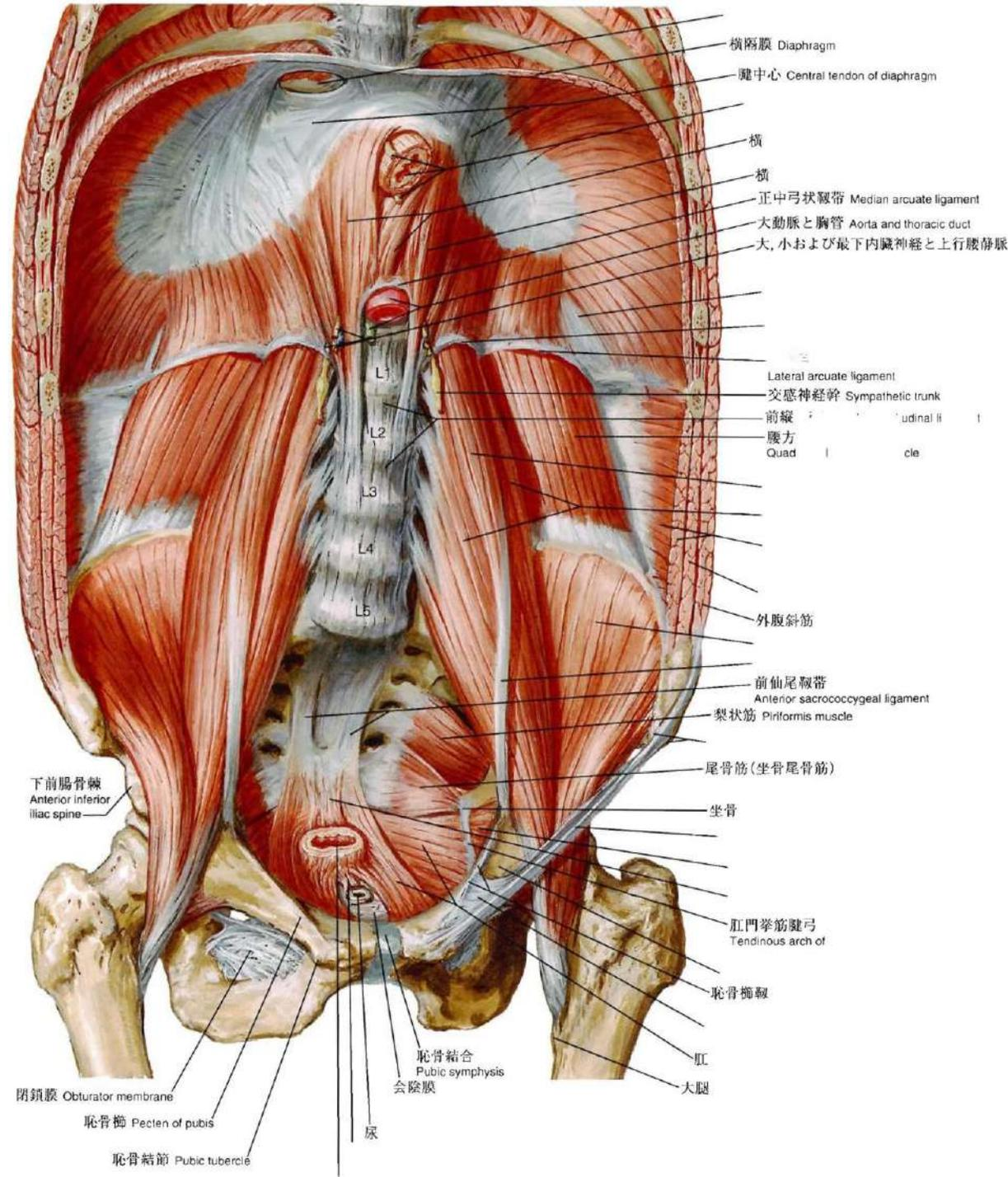

479

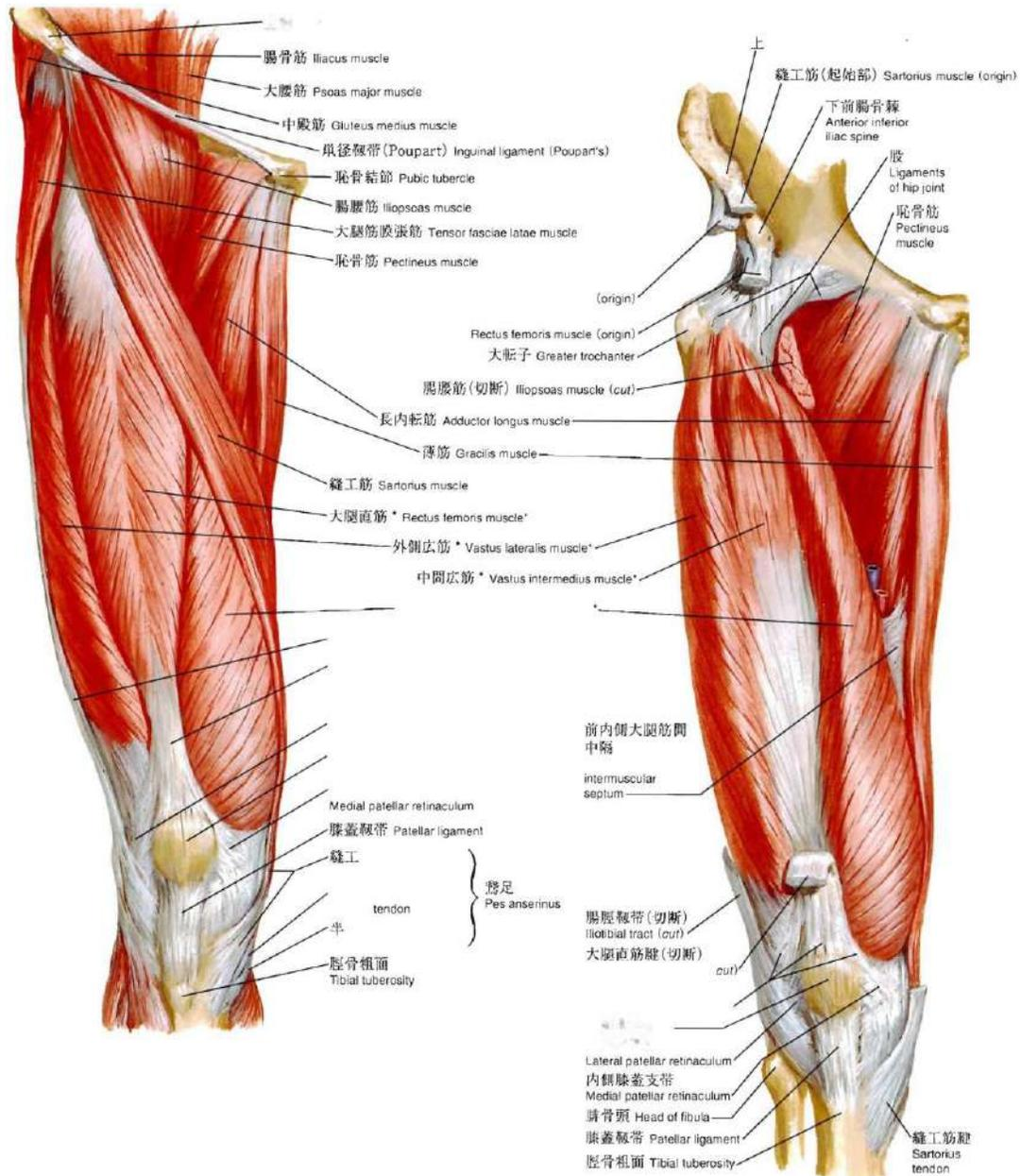

480

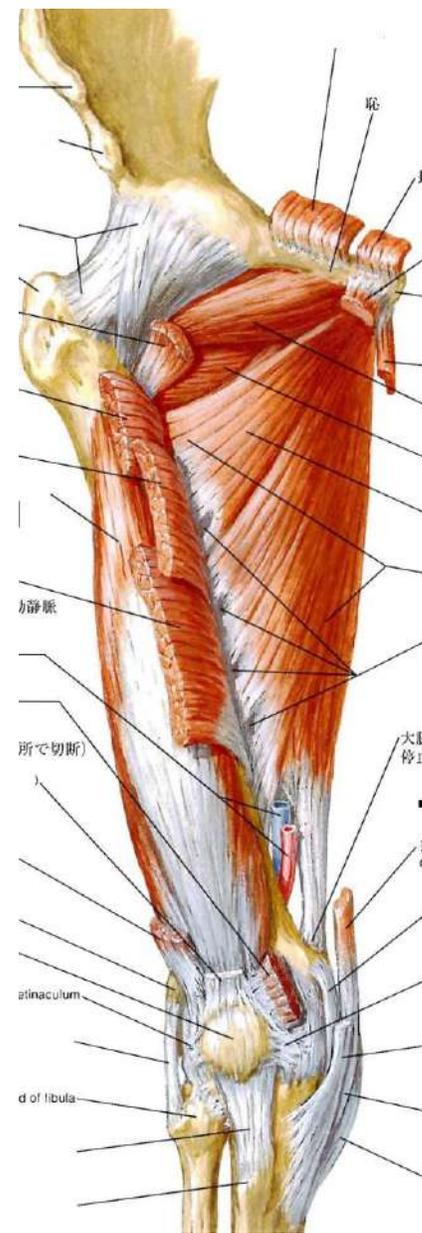

腸腰筋
大腿四頭筋
大內轉筋

481

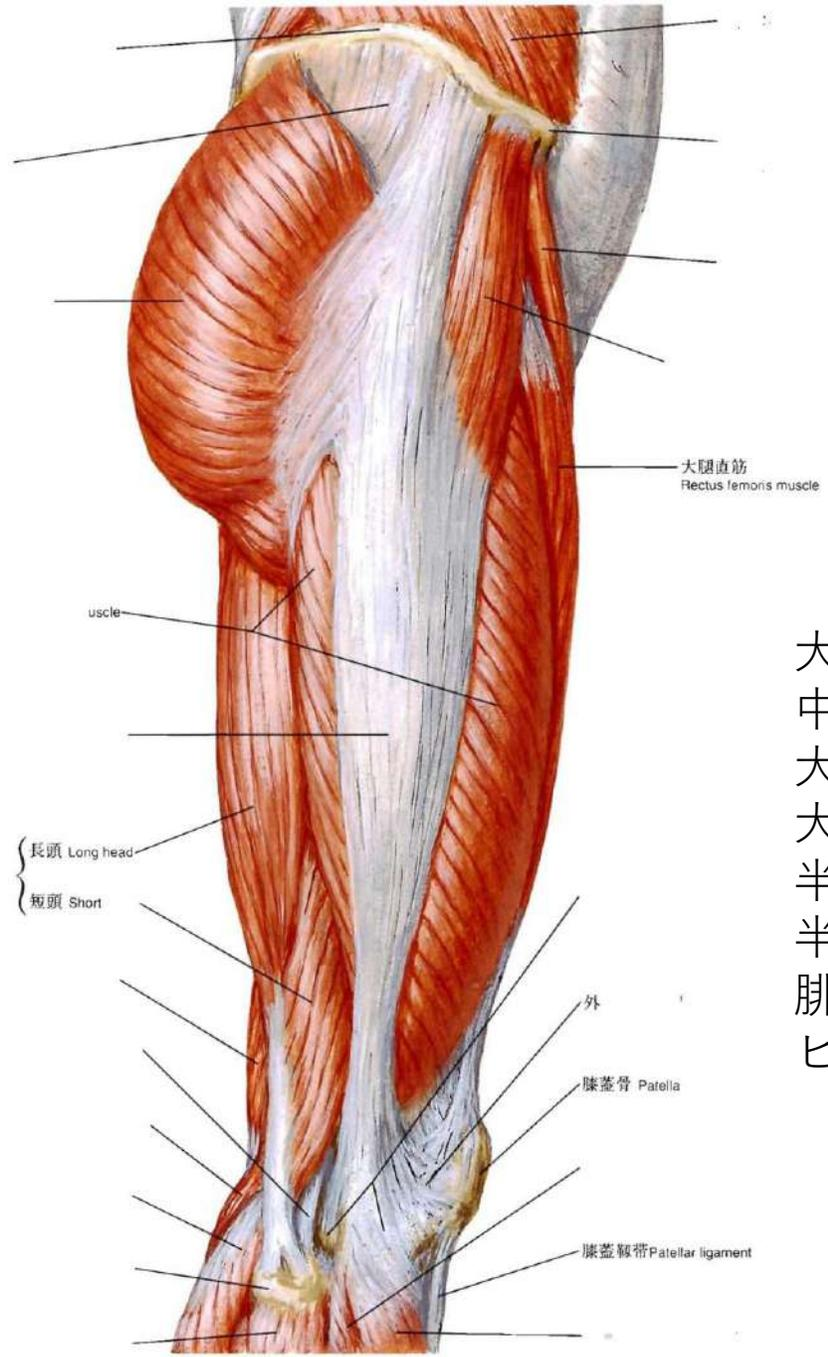

482



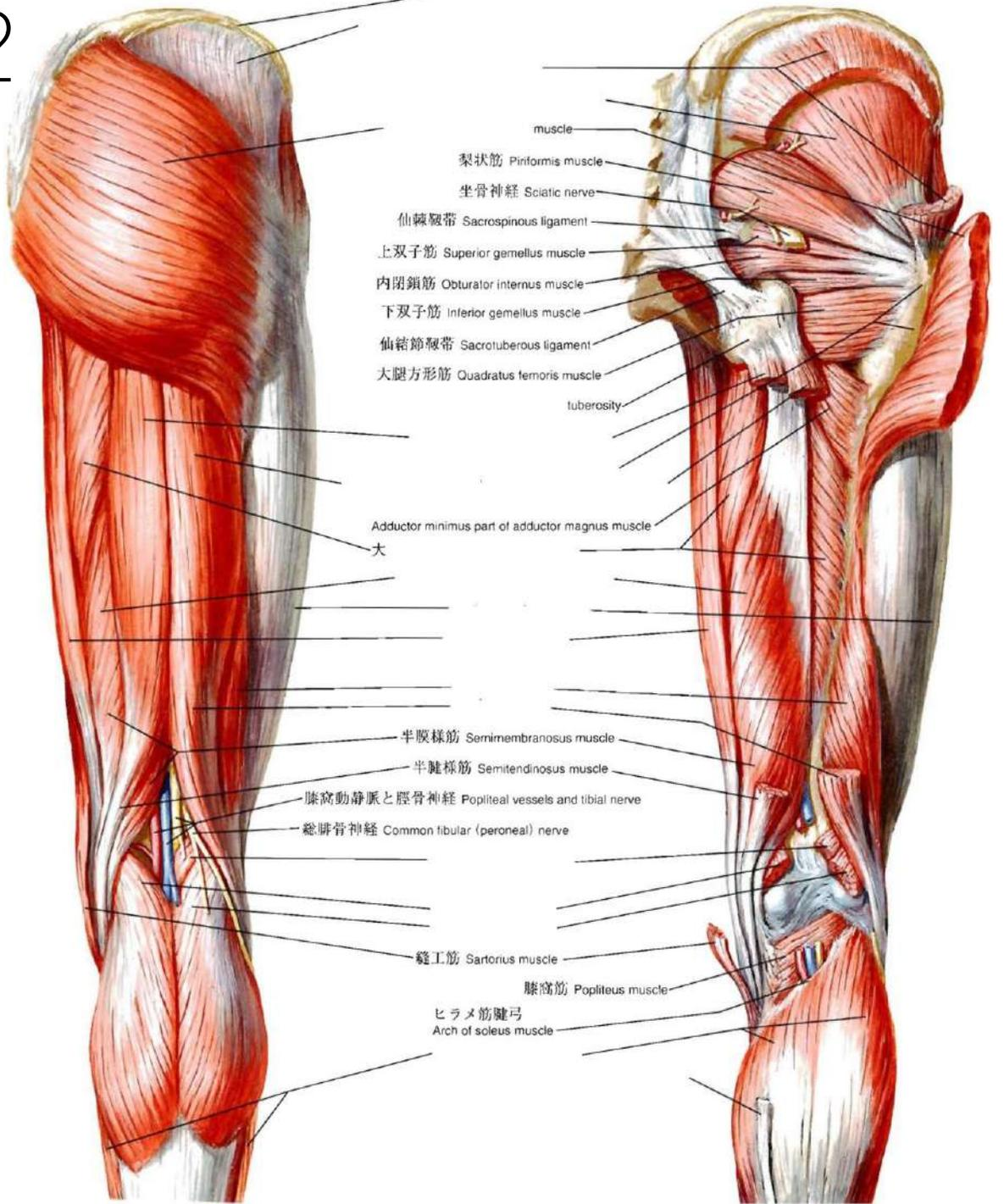

大殿筋
 中殿筋
 大腿四頭筋
 大腿二頭筋
 半腱樣筋
 半膜樣筋
 腓腹筋
 ヒラメ筋

494

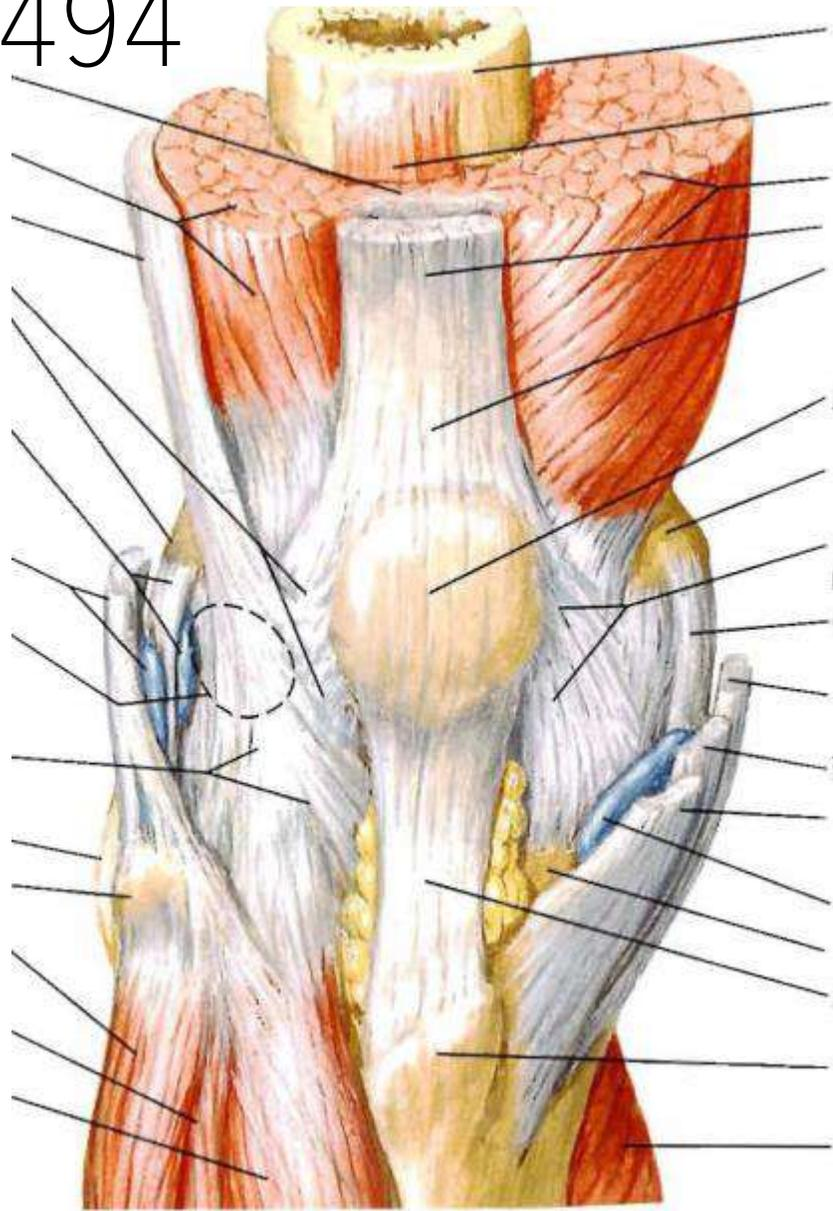

495

膝關節
關節腔
關節半月
十字韌帶
側副韌帶

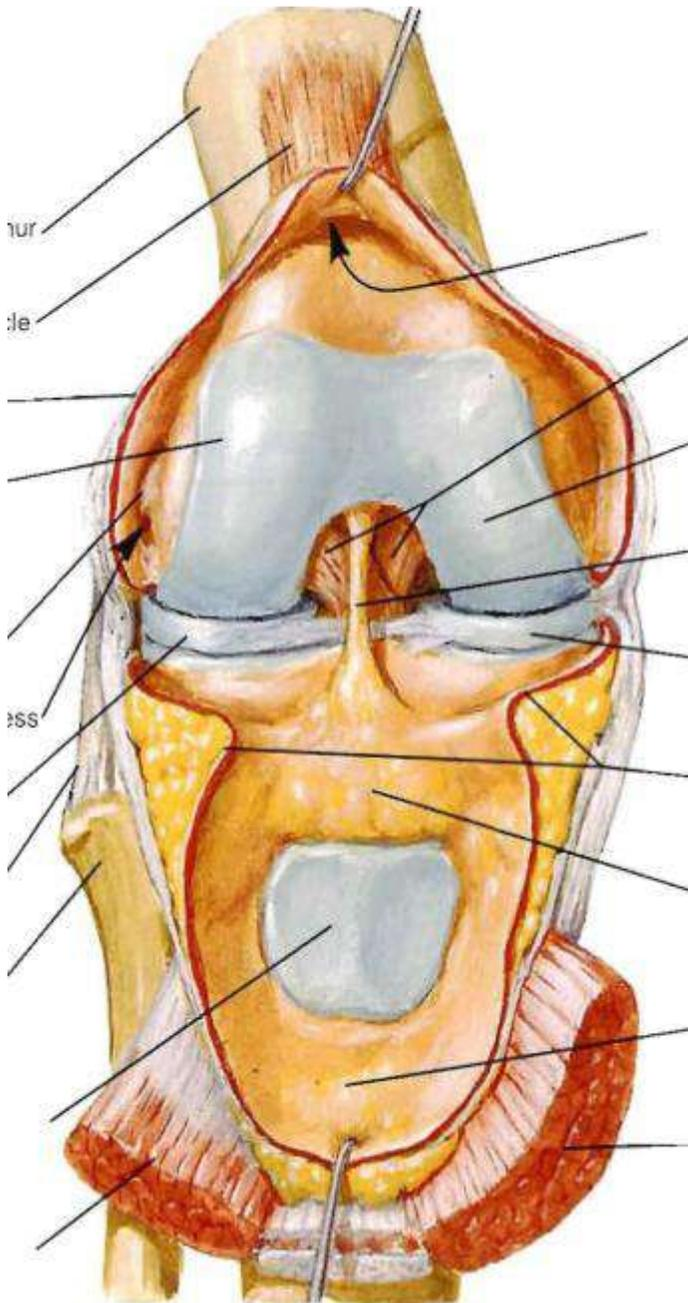

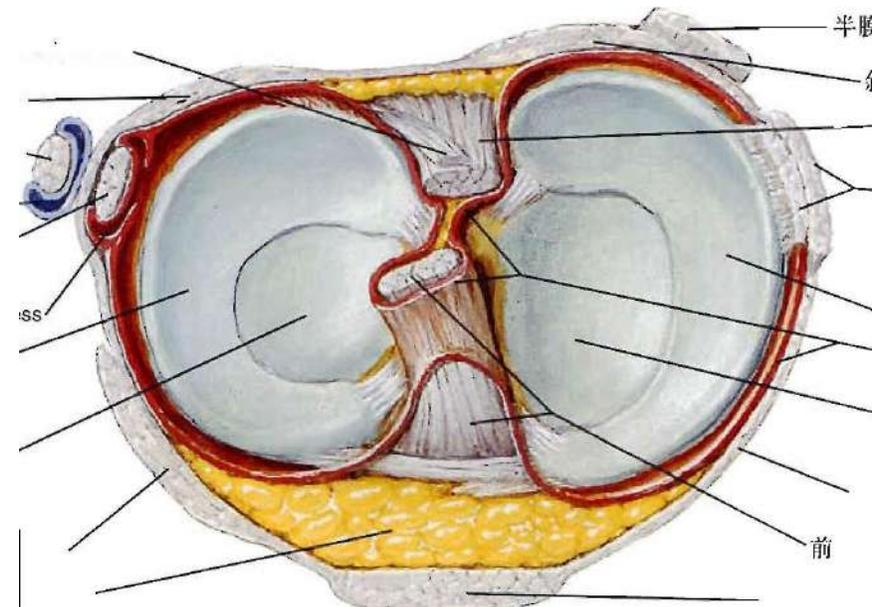

十字韌帶
關節半月
側副韌帶



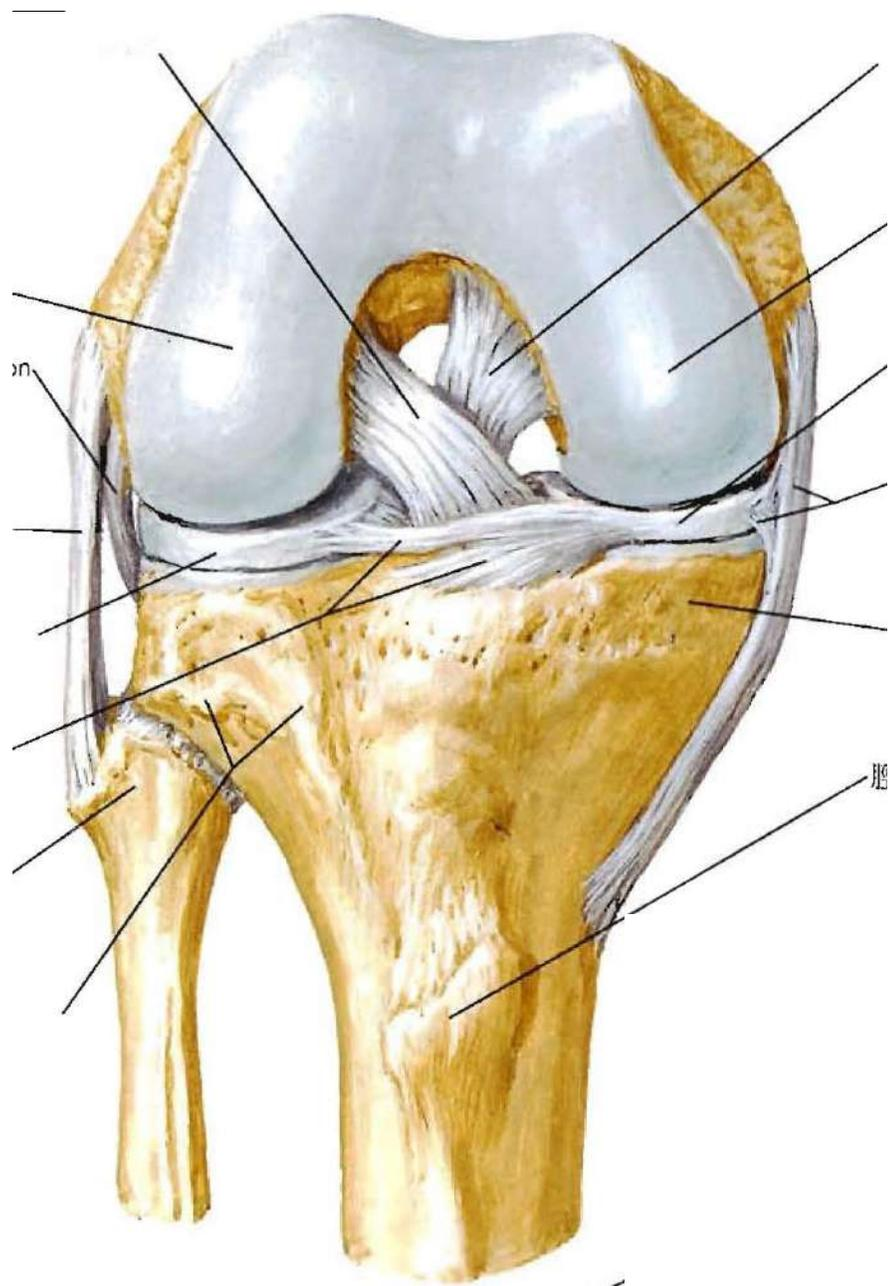

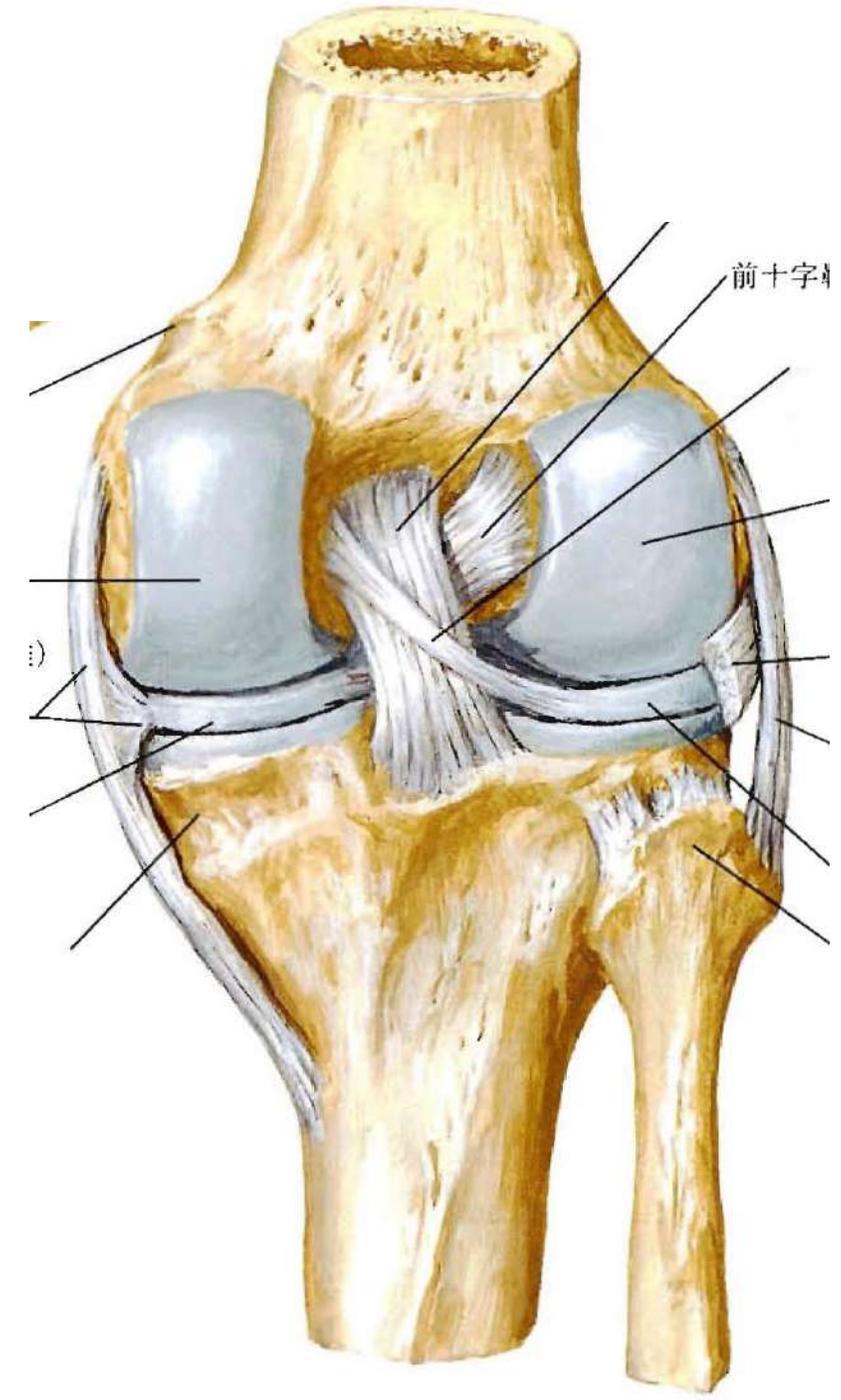

大内転筋
 大腿二頭筋
 大腿四頭筋
 腓腹筋

膝蓋骨
 関節半月
 外側側副靭帯



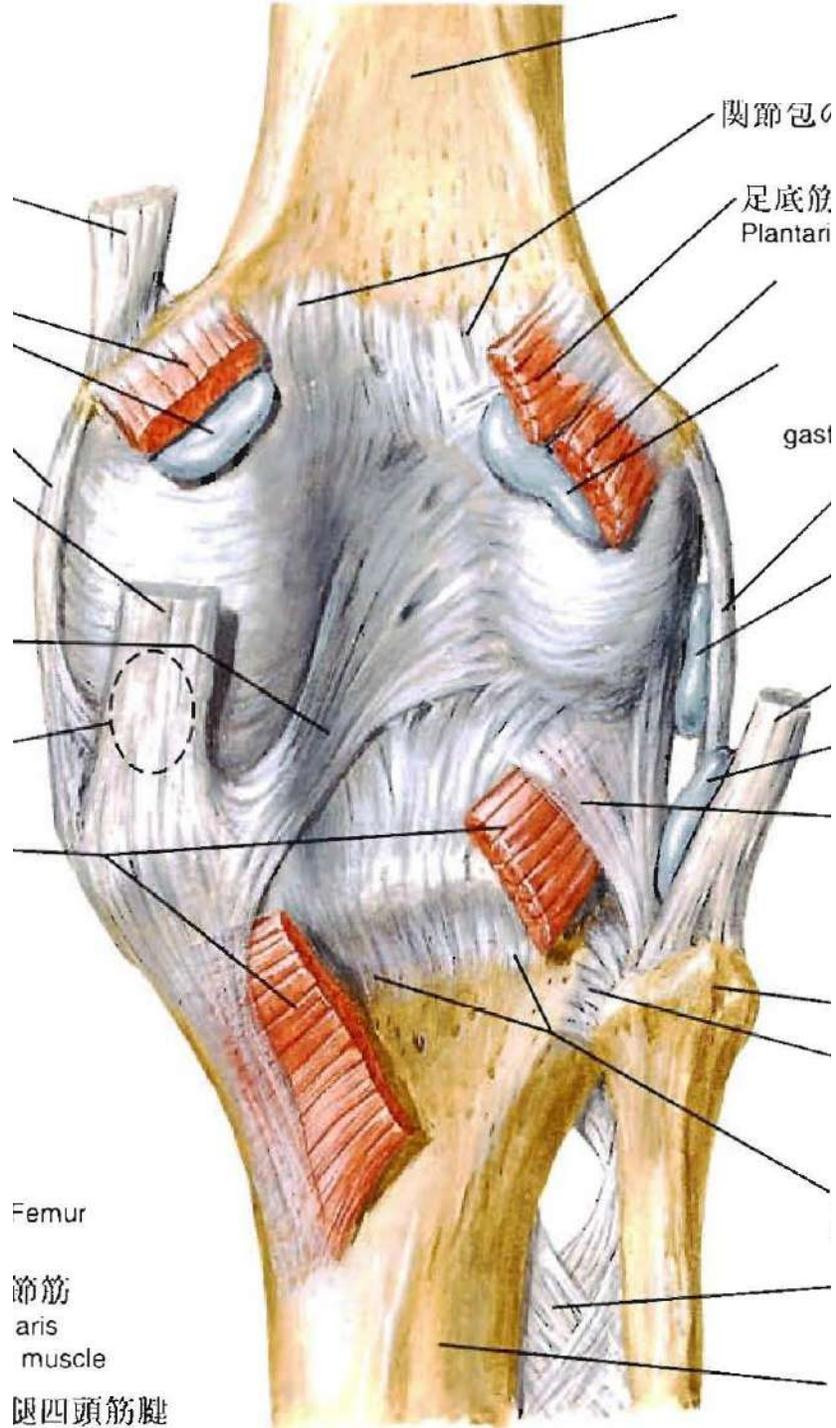

Femur

筋
 aris
 muscle

腿四頭筋



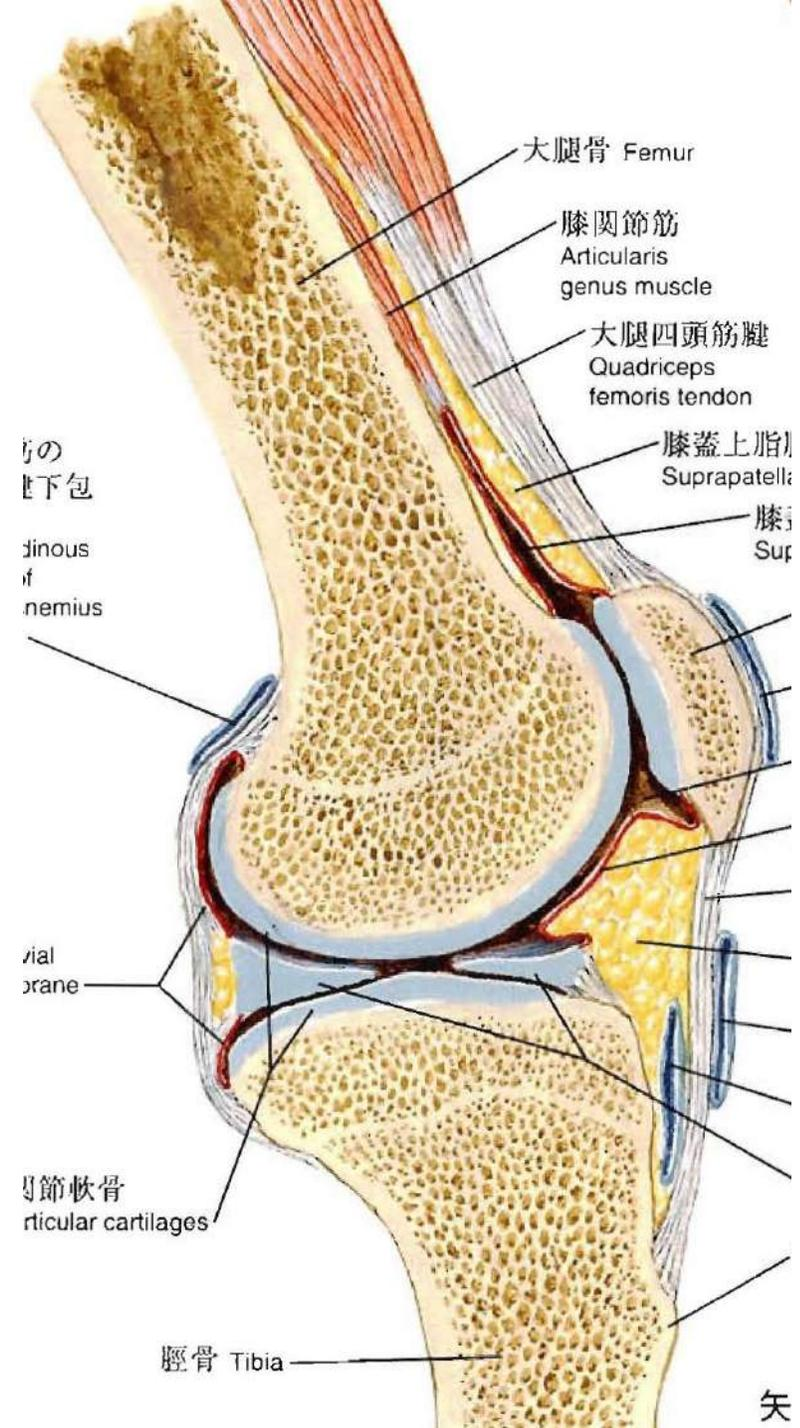

の
 下包

inous
 of
 nemius

ial
 rane

関節軟骨
 articular cartilages

脛骨 Tibia

矢

距腿關節
 距骨下關節
 橫足根關節
 足根中足關節



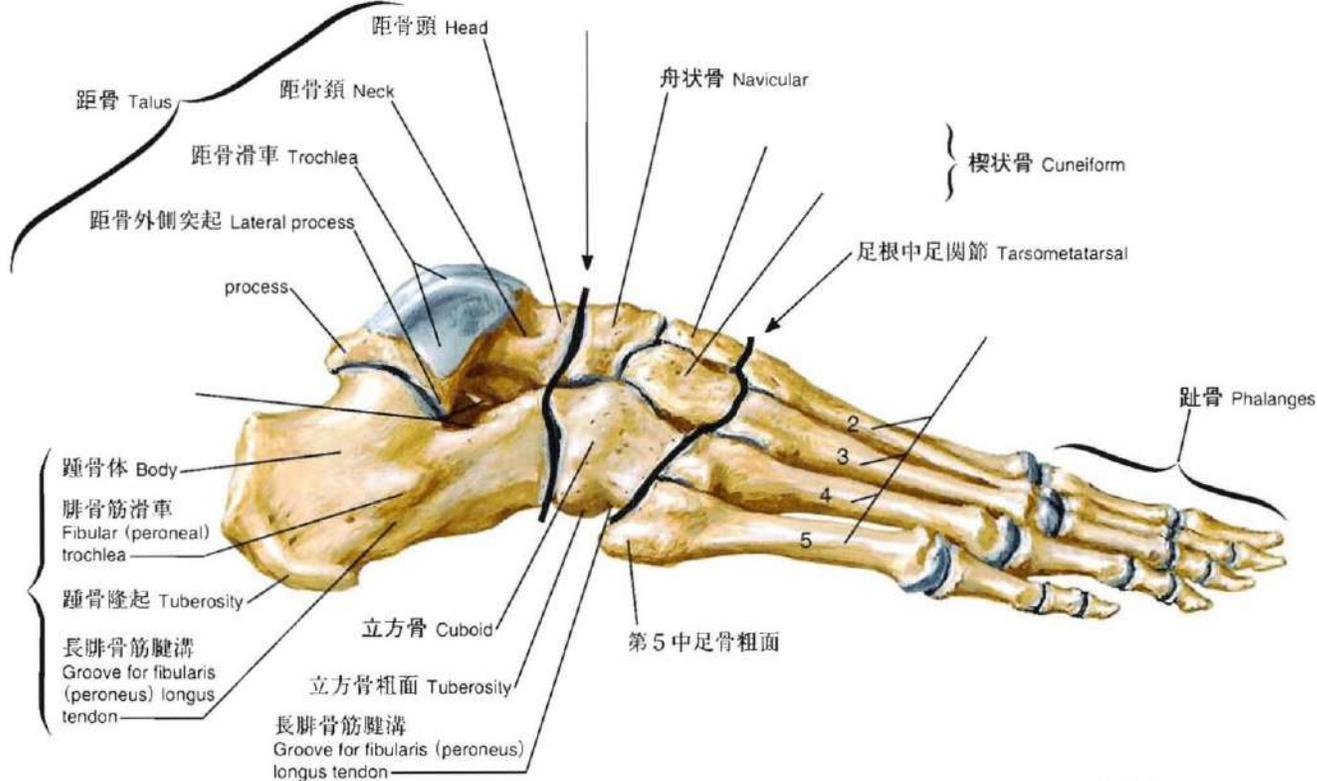

512

513

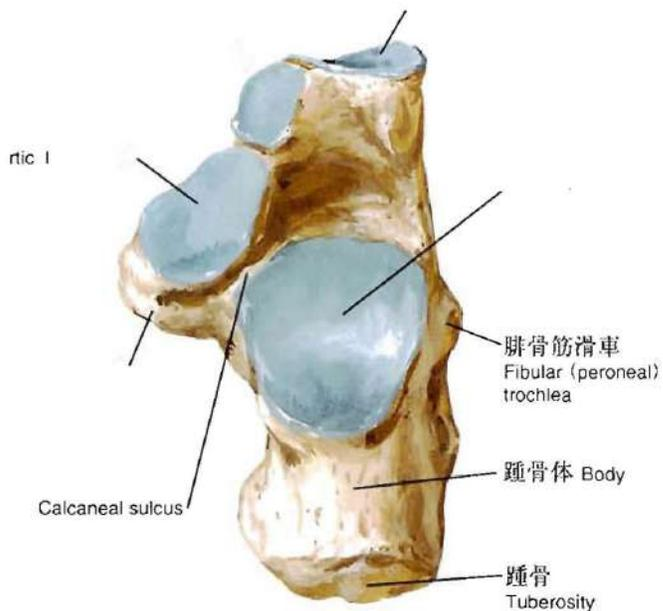

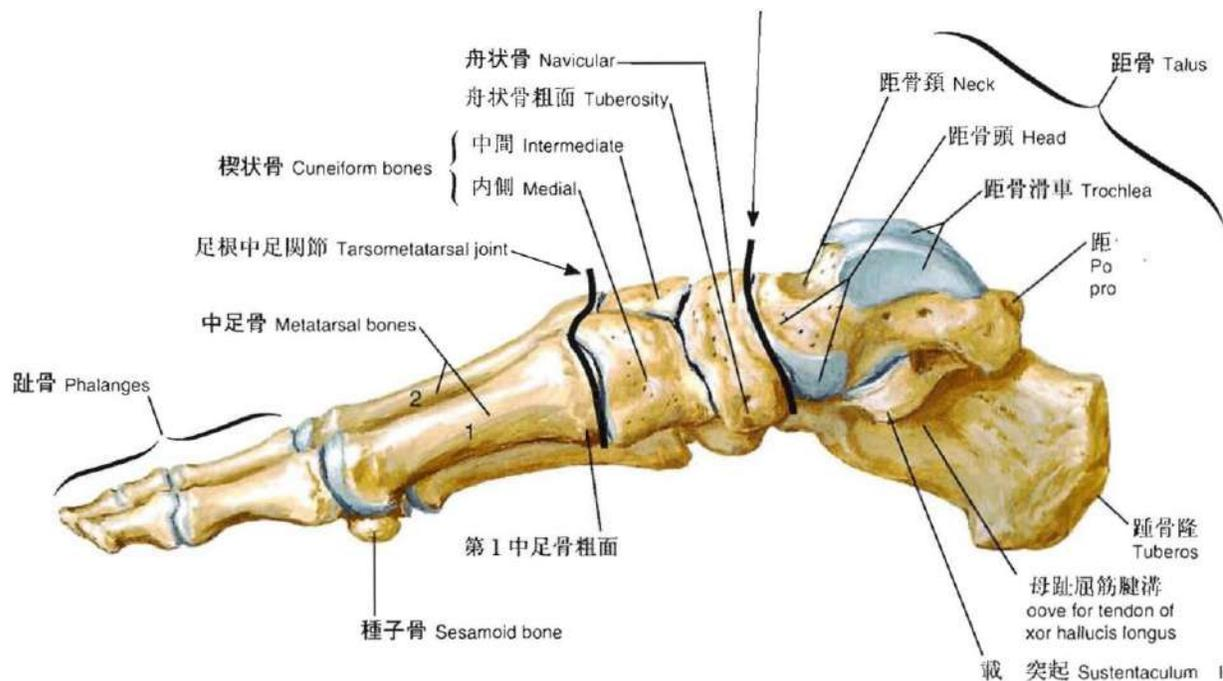

503

下腿三頭筋
前脛骨筋
長腓骨筋

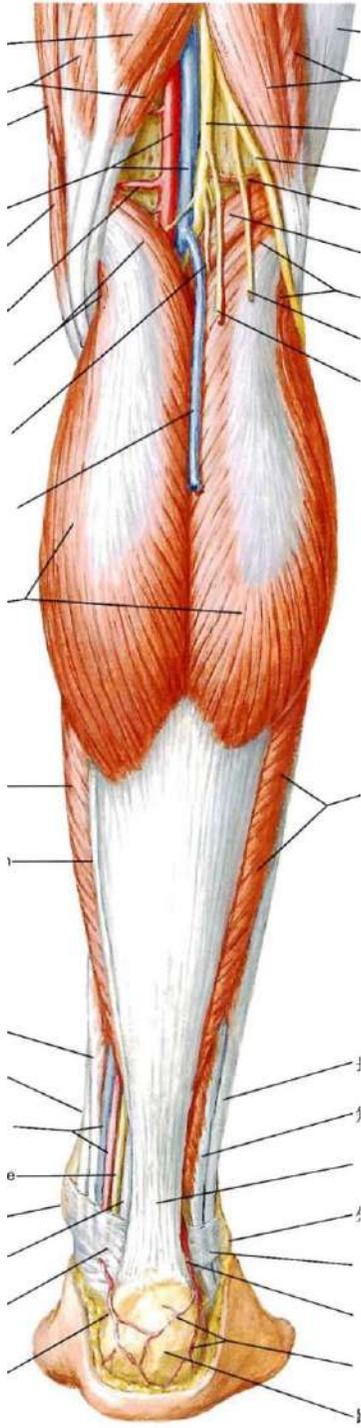

506

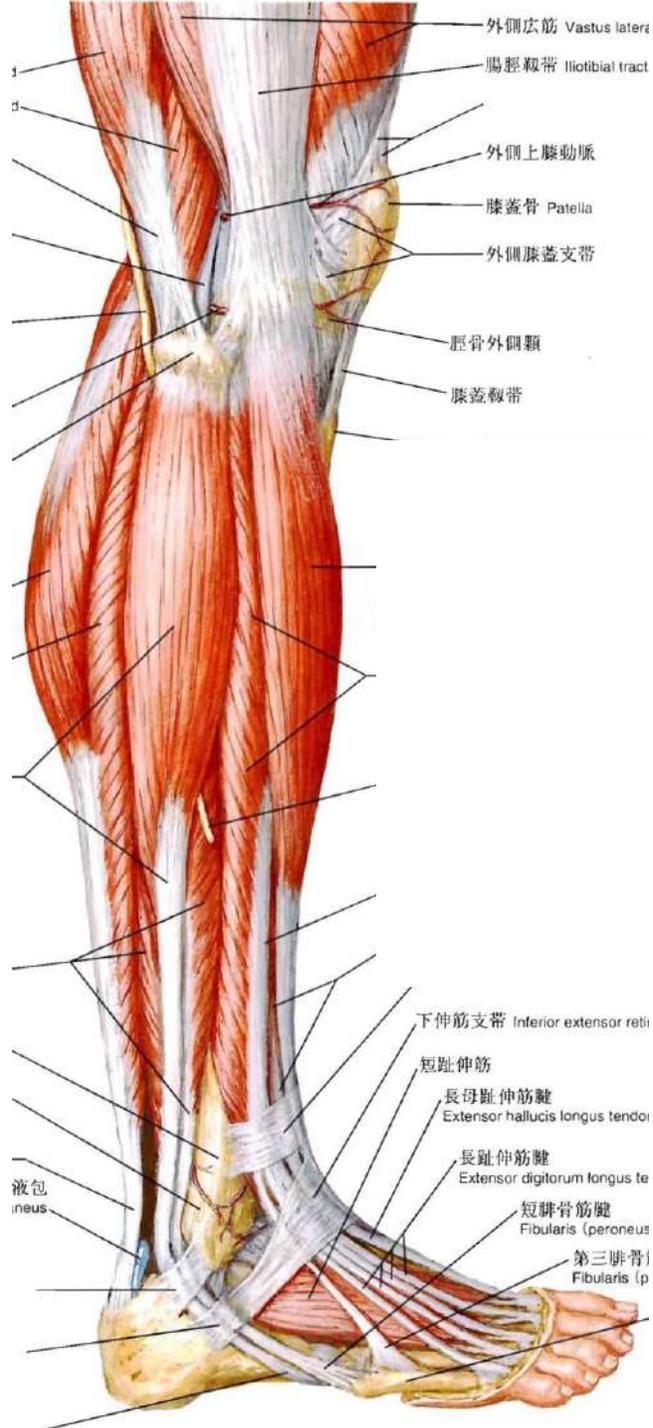

507

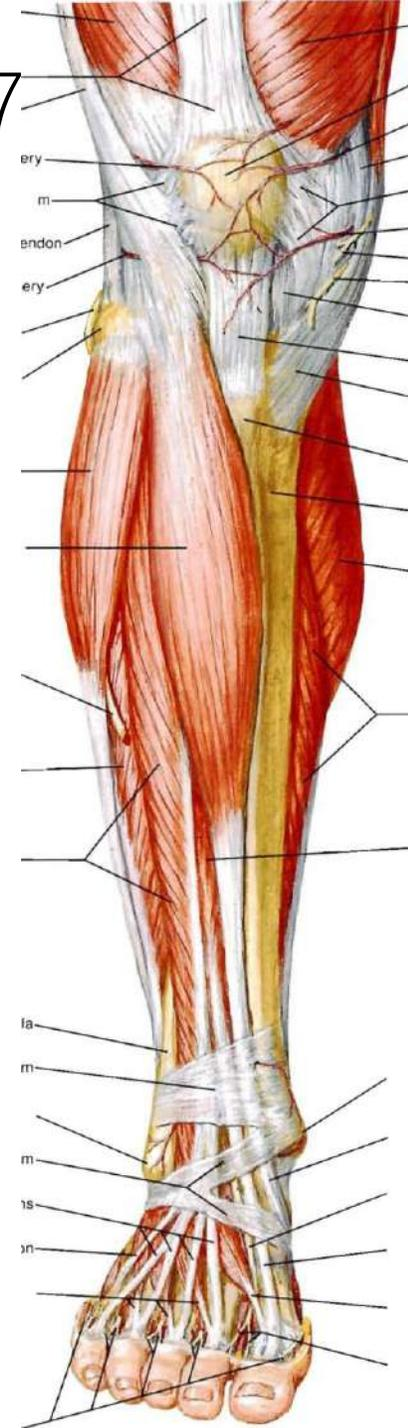

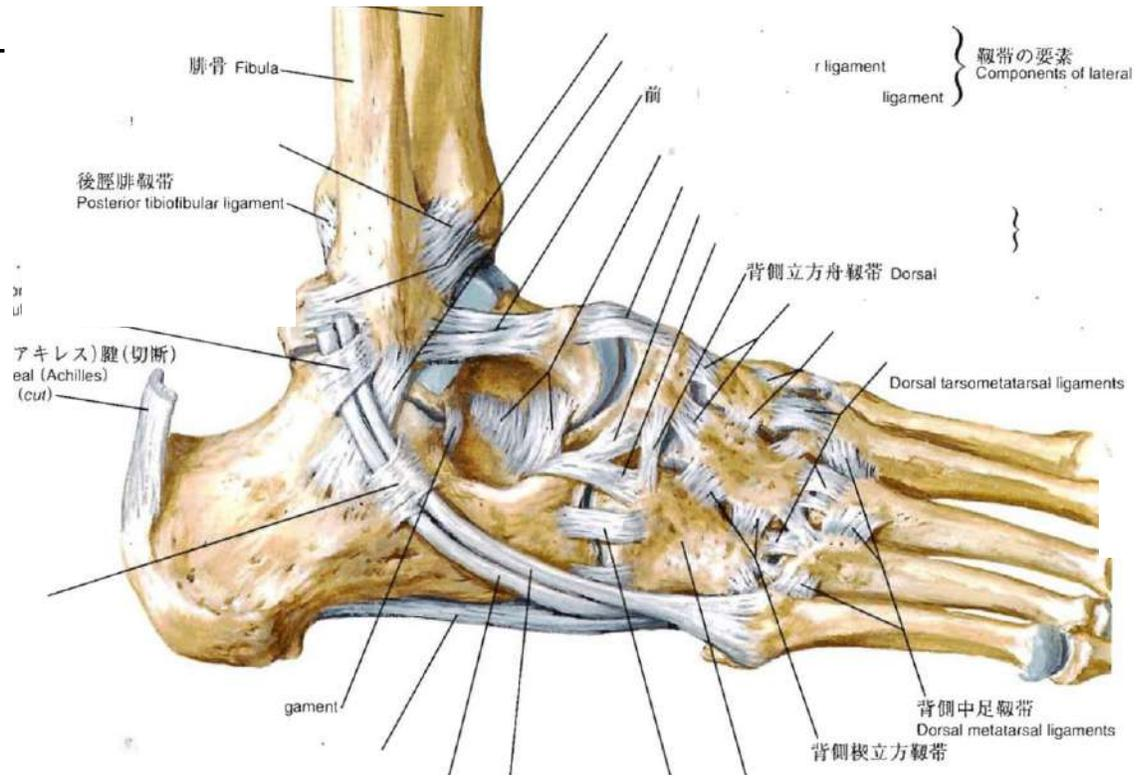

長腓骨筋 (外反)
 前脛骨筋 (背屈・内反)
 下腿三頭筋 (底屈)



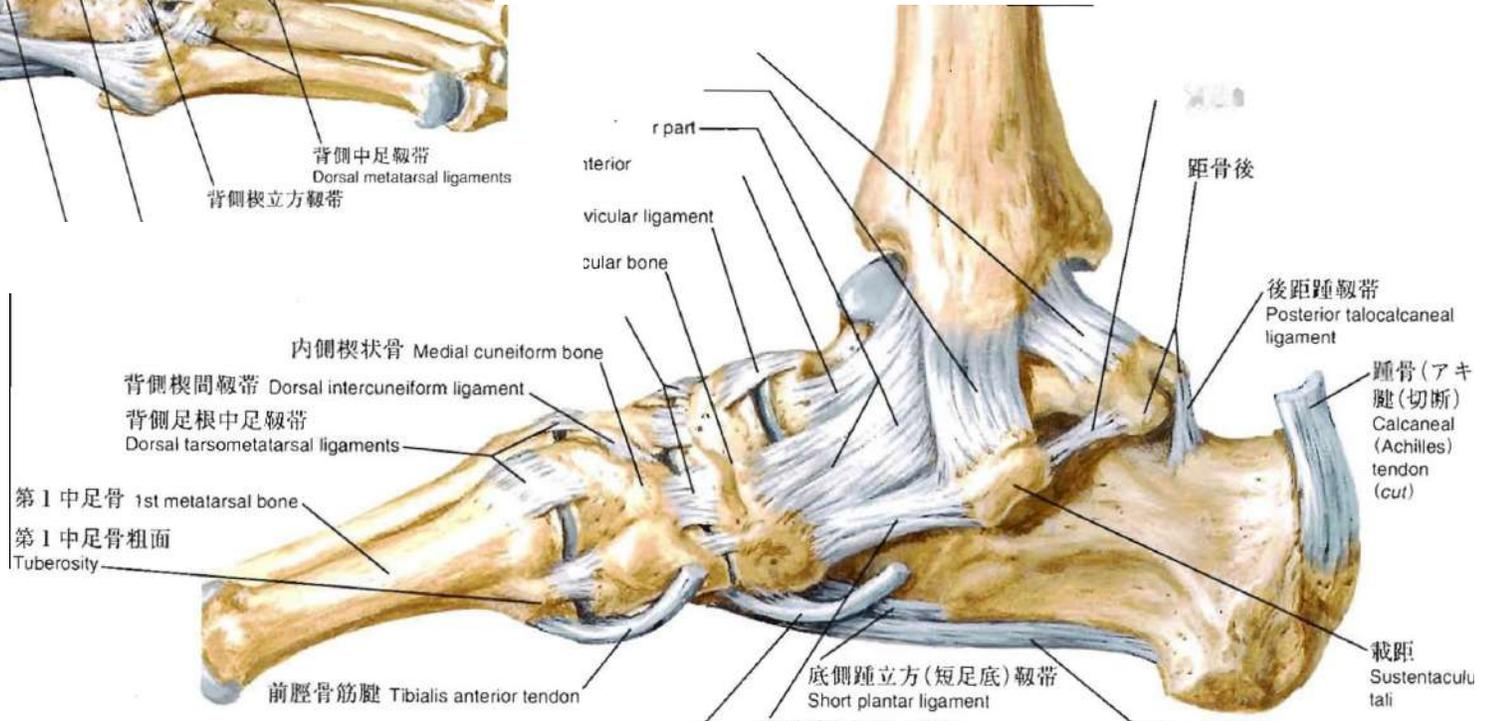

515



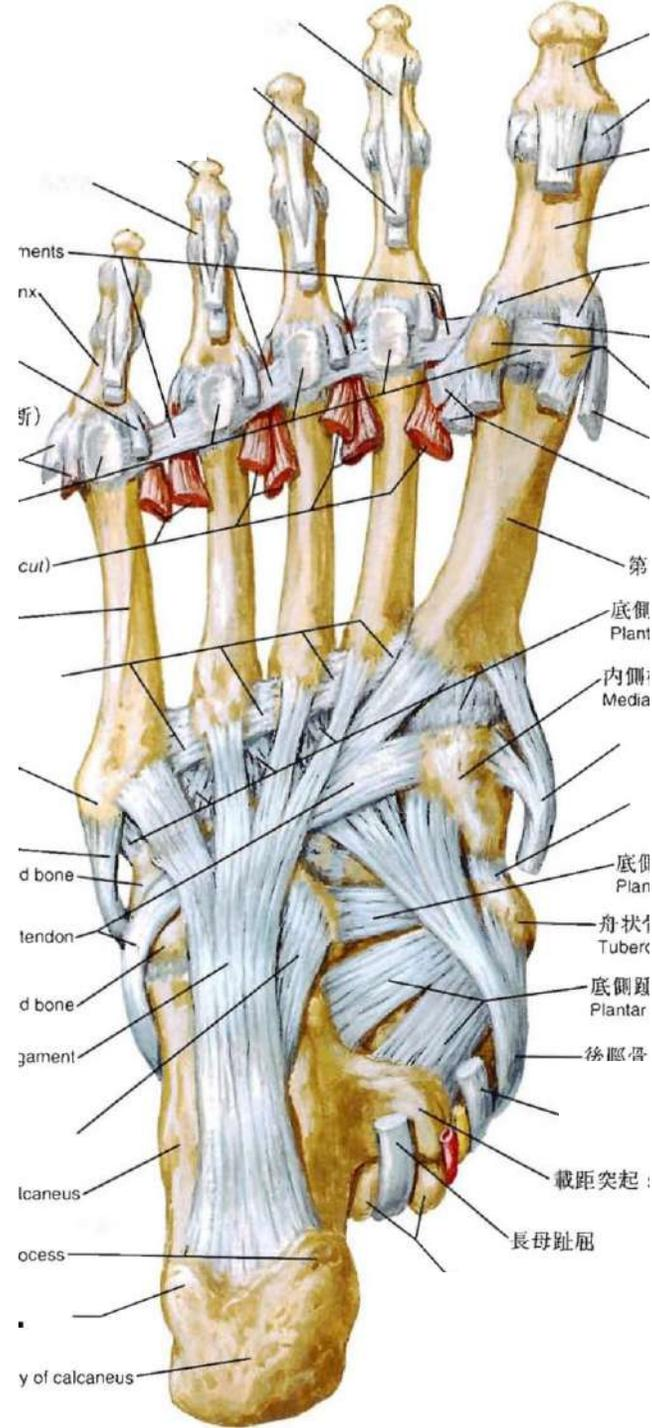

前脛骨筋 (內反)
長腓骨筋 (外反)